

Advances in diagnostic interventional pulmonology

Nassar Al-Zubaidi, Ayman O. Soubani

Department of Internal Medicine, Division of Pulmonary, Critical Care and Sleep Medicine, Wayne State University School of Medicine, Detroit, Michigan, USA

Access this article online

Website: www.avicennajmed.com

DOI: 10.4103/2231-0770.160229

Quick Response Code:



ABSTRACT

The recent advances in diagnostic pulmonary procedures have revolutionized the evaluation of abnormal thoracic findings including lung nodules and masses, mediastinal lymphadenopathy, and pleural diseases. Bronchoscopies with endobronchial ultrasonography and electromagnetic navigation are examples of new technology that has significantly improved the specificity and sensitivity of these procedures in diagnosis and staging of lung cancer without the need for more invasive procedures. This report describes the different diagnostic pulmonary interventions providing a description of the procedures, their indications, diagnostic yield and drawback.

Key words: Bronchoscopy, diagnosis, pulmonary nodules

INTRODUCTION

Diagnostic procedures utilized by the pulmonologist have undergone major improvements in the last several years, and today, a wide variety of those is available and frequently developed [Table 1]. Bronchoscopy has been in use for decades but has been remodeled many times, to improve its diagnostic yield. Nowadays, the pulmonologist can access mediastinal lymph nodes with the help of a new technology; endobronchial ultrasound (EBUS). We can now reach peripheral lung lesions using different techniques, including radial probe (RP) EBUS, navigational bronchoscopy or virtual bronchoscopy. The pleural disease can be investigated with the use of medical pleuroscopy (MP).

Standard bronchoscopic techniques consist of rigid bronchoscopy and flexible bronchoscopy. Gustav Killian is credited with the introduction of the rigid bronchoscope in 1898 when he used it to extract a pork bone from the right main bronchial stem of a patient.^[1,2] Once the flexible bronchoscope (FB) became available, the diagnostic uses of rigid bronchoscope became limited, and it is now used for therapeutic purposes.

FLEXIBLE BRONCHOSCOPY WITH OR WITHOUT FLUOROSCOPY

Description

First described by Dr. Shigeto Ikeda in 1966, the FB has

been the corner stone of most of the pulmonary diagnostic procedures. Since then, the FB has undergone major improvements. A miniature video camera at the proximal end of the FB was added in 1987. In most centers, the FB is attached to a separate screen, which allows the physician to have a better image quality and maneuverability. Fluoroscopy has been routinely used as an adjunct to the FB when obtaining transbronchial lung biopsies of peripheral lesions.^[3,4]

Indications and yield

The FB has been used for a wide array of clinical indications: Sampling endobronchial lesions for diagnosis of cancer or sarcoidosis, obtaining bronchoalveolar lavage samples for diagnosis of infectious causes or malignancy, performing transbronchial needle aspiration (TBNA) of lymph nodes, or from lung masses or nodules or transbronchial lung biopsies to diagnose interstitial lung disease are some of the major indications.^[5]

The yield of bronchoalveolar lavage for the diagnosis of pneumonia varies between 30% and 75%, but when it comes to mycobacterial infections, tuberculous or non-tuberculous, the yield is around 70% on average.^[6] Transbronchial lung biopsies increase the yield of bronchoalveolar lavage in diagnosing infectious causes in the immunocompromised patients, to around 70%.^[7,8] Transbronchial lung biopsies also an overall diagnostic utility of around 70% for diffuse

Address for correspondence: Dr. Ayman O. Soubani, Division of Pulmonary, Critical Care and Sleep Medicine, Wayne State University School of Medicine, Harper University Hospital, 3990 John R - 3 Hudson, Detroit, MI 48201, USA. E-mail: asoubani@med.wayne.edu

Table 1: Currently available diagnostic interventional pulmonary procedures**Diagnostic pulmonary procedures**

Flexible bronchoscopy
 RP-EBUS
 CP-EBUS
 ENB
 Virtual bronchoscopy
 NBI
 Autofluorescence bronchoscopy
 MP

RP-EBUS=Radial probe endobronchial ultrasound, CP-EBUS=Curvilinear probe endobronchial ultrasound, ENB=Electromagnetic navigational bronchoscopy, NBI=Narrow band imaging, MP=Medical pleuroscopy

lung disease.^[9] The yield has been shown to be better with the use of fluoroscopy when trying to sample lung masses.^[10]

Transbronchial needle aspiration also has a wide range of diagnostic yield, reported in most studies to be anywhere between 40% and 80% for detecting malignant mediastinal disease.^[11]

Drawbacks and complications

Flexible bronchoscopy is a relatively safe procedure. Complications such as pneumothorax, bleeding, hypoxia, or cardiopulmonary arrest happen in <1%. Patient selection should be carefully made, with attention to the patient's respiratory status, the presence of hypoxia, cardiac disease or diffuse lung disease such as severe emphysema.^[4] In certain situations, the patient might need to be intubated for safer procedure handling if the procedure is deemed necessary. One should also pay attention to the presence of bleeding diathesis and medication profile, especially in the case of anticoagulants and antiplatelet such as clopidogrel.^[12]

Flexible bronchoscopy remains a limited technique when it comes to sampling mediastinal lesions, lymph nodes, and peripheral lung lesions. Fluoroscopy does aid in guiding the needle, but it does not provide three-dimensional images for accurate sampling of lesions. Furthermore, pneumothorax rate does not seem to be lower with the use of fluoroscopy.^[10]

Endobronchial ultrasound

Two types of EBUS have been recently developed. The first EBUS was a radial probe (RP) EBUS. Eventually, a curvilinear probe (CP) EBUS was introduced and has been more frequently used.

RADIAL PROBE ENDOBRONCHIAL ULTRASOUND

Description

Use of ultrasound with Bronchoscopy started with the use of RP ultrasound, first described in 1992.^[13] The RP is a

small 1.4 mm probe that is fitted into the working channel of a FB, permitting a 360° visualization of the surrounding structures. Available frequencies are 20 MHz and 30 MHz. The most widely used 20 MHz probe has a penetration depth of up to 5 cm, and needs a 2.8 mm working channel, but a peripheral type bronchoscope can fit a smaller, ultra miniature probe, into a 2.0 mm working channel, allowing the scope to be inserted further into the bronchial tree, for evaluation of peripheral lesions.

A major barrier to obtaining good image quality was the presence of air between the probe and the bronchial wall. This is overcome by supplying the probe tip with a water-filled balloon sheath.

Another advancement was the introduction of guide sheath in 2003 to aid with peripheral type EBUS. This larger sheath contains the probe structures, leaving only the probe ultrasound to be free. Once the lesion location is confirmed by the ultrasound, the probe is then pulled while the guide sheath stays in place. The working channel through which the probe was inserted is then used for biopsy forceps and brushes.

Indications and yield

Radial probe ultrasound (RP-EBUS) has been used for the following indications: Assessment of the involvement of bronchial wall in tumor invasion, transbronchial biopsy of mediastinal lymph nodes and/or mediastinal lesions, and evaluation and biopsy of peripheral lung nodules.

The use of RP-EBUS was first described in the evaluation of layers of central airways. Kurimoto *et al.* examined the normal tissue of 45 specimens of the bronchial wall to determine correlation with EBUS findings. He then compared the EBUS findings of 24 cases of lung cancer involving the airways, with the histopathological findings, to determine the accuracy of the depth diagnosis on EBUS. A good correlation between histology and EBUS characterization of the normal bronchial structure was found. Also, depth diagnosis was the same in 95% of the 24 cases.^[14] Similar findings were reported by Tanaka *et al.*, who found a 93% diagnostic accuracy among 15 studied patients.^[15] Baba *et al.* was also able to identify tumor invasion easily as hypoechoic areas, especially if the cartilage layer is used as a reference to evaluate the rest of the bronchial wall.^[16]

Herth *et al.* concluded in their study, which compared computed tomography (CT) assessment of thoracic tumor invasion into bronchial wall versus RP-EBUS assessment of the same in 131 patients, that RP-EBUS has far better

specificity (100%) sensitivity (89%) and accuracy (94%) compared to CT scan (28%, 75%, and 51% respectively). The ability of chest CT and EBUS to distinguish between compression and infiltration was measured against the histology results.^[17]

The determination of tumor invasiveness into bronchial or tracheal wall helps making management decisions and staging early lung cancers. Lesions that do not cross the cartilaginous layer can be treated for example with photodynamic therapy, whereas those that go beyond that layer may require surgery or radiation therapy.

With the advent of CP real-time EBUS, RP EBUS is rarely used these days in TBNA of mediastinal nodes or masses. However, it remains a well-validated tool for such procedure.

Herth *et al.* are accredited with many of the earlier studies that evaluated the validity of RP-EBUS for that use. From 1999 to 2000, they studied the use of this technique in 242 patients with mediastinal or hilar lymphadenopathy, successfully obtaining samples in 86%, independent of lymph node size or location. Diagnostic accuracy was 72% of those sampled.^[18] In a later randomized study, Herth *et al.* compared this technique to bronchoscopic blind techniques, and concluded that EBUS significantly increases the yield of TBNA in all stations except in the sub carinal region (EBUS had 86% yield compared with 74% for the conventional method in the sub carinal region, and 84% compared to 58% in other stations). The number of necessary needle passes was also lower.^[19] A cross-over study comparing RP EBUS with transesophageal ultrasound in 160 patients with mediastinal lymphadenopathy, resulted in similar diagnostic yields, although the transbronchial approach was superior for right-sided lymph nodes. Combining both approaches provides results similar to those of mediastinoscopy.^[20]

The most recent use of RP-EBUS is for the purpose of sampling small peripheral lung nodules, not reachable otherwise by conventional bronchoscopy with fluoroscopy. As described earlier, a smaller bronchoscope with a 2.0 mm working channel carries the EBUS probe to smaller bronchi. The normal air-filled lung tissue surrounding the bronchi will appear in the shape of white homogenous lines and circles around the probe, known as the “snow storm” appearance. A lesion or nodule will disrupt that architecture and will appear mostly hypo echoic with hyper echoic lines between the lesion and normal tissue.^[21,22]

In one study, the use of RP EBUS for small peripheral lesions was evaluated in comparison to fluoroscopy. A total of

138 patients, 54 patients had small lesions that were not seen by fluoroscopy, and for which the diameter was an average of 2.2 cm. Of those, 89% were visualized by RP-EBUS and in 70%, a biopsy established the diagnosis. The only complication was pneumothorax in one patient. This shows the efficacy of RP-EBUS in the diagnosis of small peripheral lesions not reachable by fluoroscopy.^[23]

These findings were re-demonstrated by Kurimoto *et al.* in his study of 150 patients with small peripheral lesions. EBUS yielded similar results (average of 70%) with or without successful fluoroscopy.^[24] In that same study, the efficacy of using a guide sheath was demonstrated as well. The yield was reported to be 77% after studying all 150 patients. The diagnostic yield, however, was significantly higher when the probe was within the lesion (87%), than when it was adjacent to it (42%).^[24]

Since inter-study variability in terms of yield is well recognized, one systematic review and meta-analysis of 16 studies involving 1420 patient with peripheral lesions, and studying the yield of RP-EBUS, was done. EBUS had a point specificity of 1.0 and pointed sensitivity of 0.73 for the detection of cancer. Prevalence of malignancy, lesion size, and reference standard used were the main factors responsible for inter-study heterogeneity for sensitivity.^[25]

The question whether EBUS is comparable to CT guided biopsy remains to be answered. Most studies, including a meta-analysis of 3052 lesions from 39 studies, still show evidence that transthoracic CT guided biopsy had a better diagnostic accuracy.^[27] However, the rate of complications is much lower with RP-EBUS when compared to CT guided biopsy.^[26]

The RP EBUS has also been mentioned in the literature for other indications. Evaluating airway thickness in the setting of Asthma follow-up might help identifying patients with advanced severe Asthma. The use of EBUS in relapsing polychondritis was also reported. In this case, cartilaginous damage can be identified on EBUS image.^[27]

CURVILINEAR PROBE REAL TIME ENDOBRONCHIAL ULTRASOUND

Description

The CP EBUS is a curved probe that can be flexed to certain angles. The probe that is built as part of the bronchoscope is attached to the distal end of the device and its fibers occupy a 2.0 mm working channel of a scope that has 6.8 mm outer diameter. It is usually directed at a 30–40° angle, allowing a view in 90° angle. A water-filled balloon is usually used

to help stabilizing the probe against the bronchial wall and providing a better image quality. The ultrasound usually has the capability to run Doppler mode, allowing better characterization of visualized structures. After identifying the target node or lesion, the needle is then pushed forward until hooked inside the lesion [Figure 1]. One could see the biopsy needle as it enters the lesion and moves back and forth to obtain samples, a real-time work mode that this EBUS type has, as an advantage over RP-EBUS.

Indications and yield

The main use of CP-EBUS is for sampling mediastinal lesions (masses and lymph nodes) and central peri-bronchial lesions. This primarily aids in the diagnosis and staging of lung cancer. Other helpful diagnostic uses include the diagnosis of sarcoidosis and chronic infections.

Since its first use in 2004 by Yasufuko, CP-EBUS has been gaining increasing popularity amongst pulmonologists. He was able to report sensitivity and specificity of 95 and 97% in distinguishing benign from malignant causes of mediastinal and hilar lymphadenopathy.^[28]

Many studies that followed confirmed similar results. Gu *et al.*, in their meta-analysis of 11 studies involving 1299 patients, reported a pooled sensitivity of 93% and specificity of 100% when used for the purpose of staging lung cancer.^[29] Dong *et al.* also reported pooled sensitivity and specificity of 90 and 99% respectively, in their meta-analysis of 9 studies involving 1099 patients diagnosed with nonsmall cell lung cancer.^[30,31]

A study comparing EBUS guided TBNA with Mediastinoscopy enrolled 153 patients and found excellent agreement between both techniques in 91% of patients and similar sensitivity



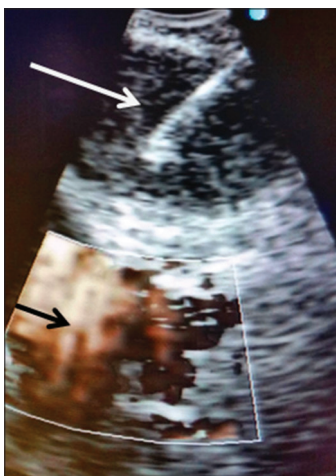

Figure 1: The image shows needle inserted in subcarinal lymph node under ultrasound guidance (white arrow) and vascular structure detected by Doppler (black arrow)

and specificity. More complications were observed in the mediastinoscopy arm.^[32] This was also observed in other smaller studies that found similar results.^[33]

When trying to identify patients with inoperable cancers, EBUS TBNA had similar yield when compared to positron emission tomography (PET) or CT scan of the chest. A study of 79 patients with the potentially operable disease, whether suspected or proven lung cancer, compared the use of all three modalities in distinguishing those from inoperable disease. Each test was interpreted blindly. The sensitivity of CT was 43%, but PET and EBUS TBNA had similar sensitivities of 68 and 63%, respectively. However, EBUS TBNA proved to be more specific than PET (100% vs. 70%) with considerably lower cost.^[34]

There were some doubts about EBUS TBNA being useful for the diagnosis of sarcoidosis since this technique uses a smaller needle in comparison to the regularly blinded technique. However, one study compared the use of EBUS TBNA versus blinded regular Bronchoscopy in 50 patient randomized to either procedure. The results were in favor of EBUS with a sensitivity and specificity of 83% and 100%, respectively as compared to 61% and 100% to that of regular bronchoscopy.^[35]

In a meta-analysis of 15 studies involving 533 patients, CP EBUS had a diagnostic yield of 54–93% with a pooled accuracy of around 79%.^[36]

Drawbacks and complications of endobronchial ultrasound

Complications of EBUS are much similar to those of regular flexible bronchoscopy. In Japan, where the use of EBUS is widespread, one article studying 455 facilities, reported an overall complication rate of 1.23% in the case of EBUS guided TBNA, with hemorrhage being the most frequent. If anything, pneumothorax rate remains much lower than that of CT-guided transthoracic needle aspiration (TTNA). This was demonstrated in a meta-analysis of 16 studies of RP-EBUS involving 1420 patients, where pneumothorax rate was also at 1%, as compared to a rate as high as 15% to that of CT-guided needle aspiration.^[37] EBUS, on the other hand, is a procedure that is commonly performed under general anesthesia, which is associated with its own potential complications.

Radial probe EBUS has the limitation of lacking real-time imaging as discussed above. Also, it can be difficult, for the probe to locate small peripheral pulmonary lesions, particularly in the upper lobes, because of the scope angulation required.^[28,38]

Training and cost effectiveness are also issues that are considered. The procedure requires the presence of highly trained personnel and support staff, as well as a physician who has in-depth experience.^[28]

ELECTROMAGNETIC NAVIGATIONAL BRONCHOSCOPY

Description

This technique was developed for the 1st time by Schwarz *et al.* who first described it in an animal model in 2003.^[39] Chest CT scan images are first loaded into a computer program that constructs a three-dimensional model. This is called the planning phase. Next, the patient's chest is placed between three magnetic fields. The bronchoscope helps advancing a locatable guide, which is usually is handled by a knob located proximally and can turn it into different directions. The locatable guide is pushed through a bronchial tract already constructed in the planning phase. The magnetic field helps maneuvering the guide and correlating its position to the tract, by providing information about its location on a virtual three-dimensional image, and this is also displayed on a screen which has sagittal, coronal, and axial views [Figure 2]. Once the guide is close to the lesion, the locatable guide is removed, and sampling instruments (brush, needle or forceps) are inserted through the guide sheet that is left in place.^[40]

Indications and yield

The main indication for the navigational bronchoscopy is obtaining samples from peripheral lesions otherwise not reachable by regular bronchoscopy. The same group that did the animal study in 2003 carried out the first human study in 2006. They tested the procedure on 13 patient and were able to obtain positive biopsy results in 9 of the

13 cases.^[41] Several small studies have been published since then, where the diagnostic yield was anywhere between 59% and 77%.^[42,43]

One study was done by Eberhardt *et al.*, evaluated the procedure in 92 nodules and reported a yield of 67%.^[44] The same author and his group compared the use of EBUS only, electromagnetic navigational bronchoscopy (ENB) only, and a combined procedure in 118 patients who eventually had a definitive histological diagnosis by surgical resection. The ENB had a yield of around 59%. However, the RB-EBUS arm had a better yield of around 69%. The combined procedure proved more accurate and had a better yield of 88%.^[45]

In a recent large meta-analysis that included 15 trials with 1033 nodules, the overall diagnostic accuracy was 73.9%, the sensitivity for detecting cancer was 71%, but the main complication was pneumothorax, which occurred in 3.1% of patients.^[46] No studies to date have compared CT guided TTNA to ENB, but the diagnostic yield of TTNA remains higher than what we know so far about that of the ENB.

Drawbacks and complications

One of the main aspects that prevent the wide use of ENB is the prolonged procedure time. The total amount of time involved in the planning phase as well as the procedure itself may exceed several hours. This also contributes to the already high cost of the procedure, a major disadvantage that makes most centers refrain from utilizing it.^[47] On the other hand, the yield of the procedure seems to be dependent on the presence of the “bronchus sign,” which essentially means the presence of a bronchus leading to the lesion. This was illustrated in a study by Seijo *et al.*, which evaluated the yield of ENB in 51 patients, and reported a 79% yield in those who had a bronchus sign (30/38) and only 31% in those who did not (4/13).^[48] One of the main factors influencing diagnostic accuracy are nodule size and location. It seems that accuracy improves from 43.7% for nodules < 2 cm to around 77% for those larger than 3 cm.^[43] Upper lobes nodules also seem to have better accessibility.^[43]

During the procedure, respiratory movements might result in changing lesion location and alter diagnostic accuracy. Furthermore, other than following a preplanned track, one cannot be sure that the lesion has been reached, reason adding RP-EBUS to ENB resulted in some studies in higher yield, owing to the ability of RP-EBUS to provide the needed confirmation.^[40,46] Moreover, if the CT images were taken too long in advance of the procedure, inaccurate characterization of the lesion may result.

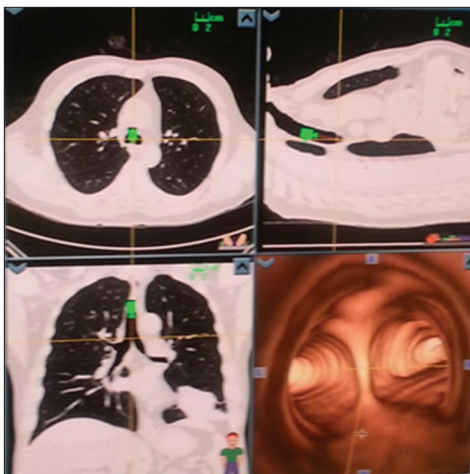

Figure 2: Electromagnetic navigational bronchoscopy preplanning screen with four viewports showing axial, coronal and sagittal computed tomography views and virtual bronchoscopy view

Electromagnetic navigational bronchoscopy still carries many of the risks associated with regular bronchoscopy. Moreover, although the risk of pneumothorax is less with the use of ENB as compared to TTNA, yet it remains a serious and possible complication.^[40]

MEDICAL PLEUROSCOPY

Description

Medical pleuroscopy is a procedure usually performed by medical physicians as compared to video-assisted thoracoscopic surgery (VATS) which is done by the surgeon.

It is not known when the first use of pleuroscopy was introduced. Earlier mentioning of the term was found in French and German literature, but a description of the procedure was reported in an 1866 paper by Gordon and his urologist colleague Francis Cruise.^[49] Swedish physician, Christian Jacobaeus, is much credited with its official first description in 1910,^[50] when he detailed the procedure in 2 cases and followed a year later with another report of 35 cases.

In modern times, the patient is usually placed in lateral decubitus position, with the abnormal side up. Once a local anesthetic is applied, an incision is made through the chest wall to the pleura, in which, a port is left in place, to be used for insertion of the scope and other instruments.^[51,52]

The procedure is done under conscious sedation, as opposed to VATS, where the patient is under general anesthesia, and a double lumen endotracheal tube is used for single lung ventilation. In VATS, multiple ports are usually created.^[51,52]

The procedure typically includes the use of a rigid scope. However, several studies evaluated the use of a flexible scope as well. More recently, semi-rigid scopes, stiff proximally and flexible distally, have been assessed for use since 1998 and are showing promise in providing advantages of both types of scopes.^[53,54]

Once the procedure is done, a chest tube is usually placed to allow the introduced air to be suctioned and the lung to expand. This usually can be completed in the recovery area, and the patient can be discharged home same day unless the procedure included lung biopsy or pleurodesis.

Indications and yield

The medical pleuroscope provides advantage over blind pleural biopsy, in sampling the pleura at multiple sites, and providing a good diagnostic tool in cases of undiagnosed pleural effusions,^[55] especially when pleural malignancy, primary or secondary, is in question [Figure 3]. This has

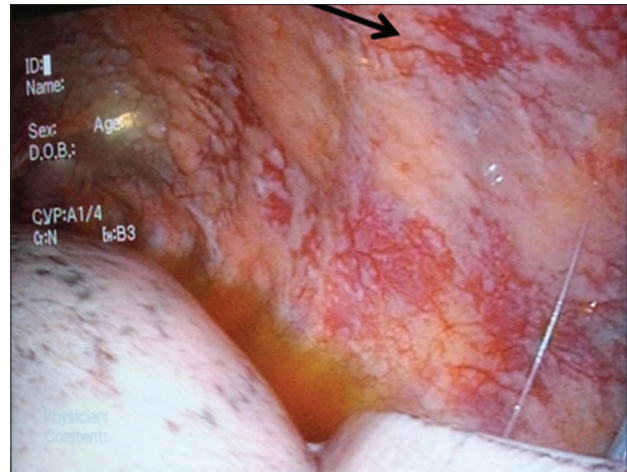

Figure 3: Image obtained during pleuroscopy of the parietal pleura studded with pleural metastasis (black arrow) from adenocarcinoma of the lung

been the primary indication for the use of MP. Unlimited number of biopsy samples can be taken during the procedure, although most authors recommend a minimum of 4–5 samples, from areas of visual abnormalities. If no abnormality is seen, then sampling areas of high lymphatic drainage is also advisable.

Other indications of the procedure include the diagnosis of pleural tuberculosis infections and as a next step, after transbronchial biopsy and bronchoalveolar lavage, in the diagnosis of interstitial lung disease. A pleuroscopy guided lung biopsy can establish the diagnosis and perhaps, can be considered before open lung biopsy or VATS.^[56,57]

Medical pleuroscopy has historically been used for therapeutic purposes as well, which are beyond the scope of this article. However, it is worth to mention that the procedure has mainly been used for two indications; drainage of infected pleural effusions and for pleurodesis. In the case of infected pleural effusions (empyema), the medical pleuroscope can be used for the purpose of breaking adhesions, and aiding in the placement of chest tubes.^[58] When performing pleurodesis, talc can be instituted by two main methods, talc slurry or talc poudrage. Both types are being studied in large trials to evaluate the efficacy of either.

The diagnostic yield of MP in the case of pleural malignancy varies according to different studies and seems to be anywhere between 70% and 100%, although most studies report an above 90% yield.^[52,59-61] This is comparable to that of VATS,^[52] and higher than that (60%) for pleural fluid cytology alone.^[62] In the case of tuberculous pleural disease, MP was shown by Diacon *et al.* to have higher diagnostic yield when compared to blind biopsy or analysis of pleural fluid, with a sensitivity approaching 100%.^[63,64]

Vansteenkiste *et al.* obtained lung biopsies in 24 patients with undiagnosed interstitial lung disease using MP. He was able to establish a diagnosis in 18 of them. Although this is not widely used, further studies are needed to confirm the utility of MP in this field.^[57]

Drawbacks and complications

The main contraindication to MP is the inability of the lung to collapse, perhaps due to the advanced formation of pleural plaques and fibrotic tissue. Otherwise, the procedure should not be done in patients with undiagnosed cause of hypoxemia, or those who cannot tolerate the lateral decubitus position. Other usual contraindications to any invasive procedure, such as bleeding diathesis, or hemodynamic instability, also apply.

The procedure, although safe, remains an invasive one. One should consider the potential complications of hemorrhage, infection, persistent air leak, and tumor invasion at the incision site. Mortality is very rare, and the complication rate was reported in some studies to be as low as 2.1%.^[65,66]

Other diagnostic techniques

Virtual bronchoscopy

Virtual bronchoscopy uses CT scan images to construct a three-dimensional computer generated images of the tracheobronchial tree. A bronchial tract is constructed from CT images and displayed on the virtual image of the bronchial tree. This is similar in concept to the idea of ENB described above, but in this technique, GPS guidance is not used. Instead, the images generated in virtual bronchoscopy are displayed while performing real-time bronchoscopy, and the physician role is to correlate the path between both, in an effort to reach a target point closest to the peripheral lesion, from where, the biopsy instruments are advanced. An imaging modality is needed to confirm placement of biopsy instruments. Hence, virtual bronchoscopy is used in combination with CT guided ultrathin bronchoscopy (a technique that requires high dose radiation), fluoroscopic bronchoscopy, or EBUS with guide sheath.^[67]

Virtual bronchoscopy allows for the display of areas beyond a stenosis, and the display of extramural structures using the volume rendering method. Hence, virtual bronchoscopy has been used for the evaluation of airway stenosis, tracheal injury, endobronchial malignancy, airway lesions in children, foreign bodies in the airway, and postoperative bronchial complications.^[68]

The diagnostic yield of virtual bronchoscopy for peripheral lesions varies. There are many small studies evaluating its usefulness, and the reported yield in those studies was

anywhere between 44% and 80%, depending on the imaging modality used with virtual bronchoscopy.^[67,69-71]

Virtual bronchoscopy seems to improve diagnostic yield for accessing peripheral lesions, when compared to flexible bronchoscopy. However, many disadvantages are present. CT imaging has limitations in visualizing bronchi peripheral to segmental bronchi, demonstrating reduced consistency with actual anatomic findings. Therefore, the use of virtual bronchoscopy has been limited to the central bronchi in many centers.^[72] Also, the experience of the physician in correlating images, especially at areas of bifurcating bronchi, seems to play a role in improving diagnostic yield.^[72]

Autofluorescence bronchoscopy

Autofluorescence Bronchoscopy was first introduced in the early 1990s. Since then, the various systems using this technique underwent many enhancements, paving the road for it to be moved from the research only area to the day to day clinical use. In most current systems, autofluorescence and regular white light bronchoscopy are built together in one scope, allowing the intermittent use of either.

This technique uses specific substances called fluorophores, which concentrate in the pathologically altered endobronchial mucosa differently than the normal mucosa. This translates into a green color if normal mucosa and magenta or red-brownish color if abnormal, when seen with auto fluorescence imaging as opposed to white light bronchoscopy.^[73]

The procedure is used for the detection of endobronchial lesions, mainly suspected of having a precancerous nature. In one large meta-analysis, the pooled sensitivity and specificity of Autofluorescence Bronchoscopy was 0.90 and 0.56 respectively.^[74] The specificity varied among other studies due to factors that include the prevalence of cancer and the program used. Better specificity, however, is noted when it is used in the follow-up investigation of surgical margins after resection surgery. Also, many authors advocate the use of this technique to detect synchronous lung cancers.^[75,76]

One major problem with this technique is that only small percentage of dysplastic lesions progresses to carcinoma *in situ* (CIS) or invasive cancer.^[77] The unknown natural history of endobronchial dysplastic lesions makes this technique unlikely to be routinely used. As a result, the American College of Chest Physicians recommended its use when sputum cytology is positive, or when the patient is considered for endobronchial therapy to treat CIS, or when a known history of central airway severe dysplasia or CIS exists.^[78]

Narrow band imaging

This is a technology that enables an extensive and detailed examination of the submucosal microcapillary bed. In concept, it uses light wavelengths that are preferentially absorbed by hemoglobin permitting a better identification of microvascular structures. Since dysplastic lesions have increased angiogenesis, the technique can detect early dysplasia.^[79] The patterns of submucosal blood vessels seen with this technique are normal pattern, abnormal patterns that are not pathological and known as background noise, or pathologically abnormal patterns, which are the ones targeted. Shibuya *et al.*, studied in 2003, the usefulness of narrow band imaging (NBI) in detecting what is known as “angiogenic squamous dysplasia” a known precancerous lesion. The study included heavy smokers, of whom, many had sputum cytology positive for malignant cells. It found a great correlation between the abnormal pathological patterns detected by NBI and the true “angiogenic squamous dysplasia” confirmed on pathology.^[80] Herth *et al.* evaluated the diagnostic yields of NBI individually and in combination with regular white light bronchoscopy and autofluorescence bronchoscopy. The sensitivity of NBI was similar to that of autofluorescence bronchoscopy and higher than white light bronchoscopy. However, the specificity was found to be higher than autofluorescence bronchoscopy.^[81] The technology seems to be useful overall in detecting early dysplastic lesions, but as with autofluorescence bronchoscopy, it is uncertain to what extent it can be applied, due to the vague natural history of endobronchial dysplastic lesions.

CONCLUSION

Diagnostic pulmonary procedures have evolved to a great level in the last few decades. Regular flexible bronchoscopy is rarely used these days to sample mediastinal and hilar lymph nodes, due to the better diagnostic accuracy with EBUS. For peripheral lung lesions, the pulmonologist now has the option to use RP EBUS or ENB to obtain samples. The yield for either procedure is comparable to that of CT guided biopsy with fewer complications. The advances in diagnostic pulmonary interventions are resulting in earlier and more specific diagnosis of pulmonary lesions [Table 2],

Table 2: The diagnostic yield of the different bronchoscopic procedures in the diagnosis of lung cancer

Diagnostic procedure	Yield for lung cancer (%)
Flexible bronchoscopy	41.4 (peripheral lesions) ^[10]
RP-EBUS	73 (peripheral lesions) ^[26]
CP-EBUS	79 (mediastinal nodes) ^[36]
ENB	73.9 (peripheral lesions) ^[46]
Virtual bronchoscopy	44-80 (peripheral lesions) ^[63,65,67]

RP-EBUS=Radial probe endobronchial ultrasound, CP-EBUS=Curvilinear probe endobronchial ultrasound, ENB=Electromagnetic navigational bronchoscopy

which may translate into more effective treatment and better outcome

REFERENCES

- Haas AR, Vachani A, Sterman DH. Advances in diagnostic bronchoscopy. *Am J Respir Crit Care Med* 2010;182:589-97.
- Ikeda S, Yanai N, Ishikawa S. Flexible bronchofiberscope. *Keio J Med* 1968;17:1-16.
- Becker HD. Bronchoscopy: The past, the present, and the future. *Clin Chest Med* 2010;31:1-18.
- Casal RF, Ost DE, Eapen GA. Flexible bronchoscopy. *Clin Chest Med* 2013;34:341-52.
- Mason RJ, Broaddus VC, Murray JF, Nadel JA. In: Murray and Nadel editors. *Textbook of Respiratory Medicine*. 4th ed. Philadelphia, Pa, USA: Elsevier-Saunders; 2005.
- Funahashi A, Lohaus GH, Politis J, Hranicka LJ. Role of fiberoptic bronchoscopy in the diagnosis of mycobacterial diseases. *Thorax* 1983;38:267-70.
- Baughman RP. Use of bronchoscopy in the diagnosis of infection in the immunocompromised host. *Thorax* 1994;49:3-7.
- Jain P, Sandur S, Meli Y, Arroliga AC, Stoller JK, Mehta AC. Role of flexible bronchoscopy in immunocompromised patients with lung infiltrates. *Chest* 2004;125:712-22.
- Ensminger SA, Prakash UB. Is bronchoscopic lung biopsy helpful in the management of patients with diffuse lung disease? *Eur Respir J* 2006;28:1081-4.
- Rittirak W, Sompradeekul S. Diagnostic yield of fluoroscopy-guided transbronchial lung biopsy in non-endobronchial lung lesion. *J Med Assoc Thai* 2007;90 Suppl 2:68-73.
- Schenk DA, Bower JH, Bryan CL, Currie RB, Spence TH, Duncan CA, *et al.* Transbronchial needle aspiration staging of bronchogenic carcinoma. *Am Rev Respir Dis* 1986;134:146-8.
- Ernst A, Eberhardt R, Wahidi M, Becker HD, Herth FJ. Effect of routine clopidogrel use on bleeding complications after transbronchial biopsy in humans. *Chest* 2006;129:734-7.
- Hürter T, Hanrath P. Endobronchial sonography: Feasibility and preliminary results. *Thorax* 1992;47:565-7.
- Kurimoto N, Murayama M, Yoshioka S, Nishisaka T, Inai K, Dohi K. Assessment of usefulness of endobronchial ultrasonography in determination of depth of tracheobronchial tumor invasion. *Chest* 1999;115:1500-6.
- Tanaka F, Muro K, Yamasaki S, Watanabe G, Shimada Y, Imamura M, *et al.* Evaluation of tracheo-bronchial wall invasion using transbronchial ultrasonography (TBUS). *Eur J Cardiothorac Surg* 2000;17:570-4.
- Baba M, Sekine Y, Suzuki M, Yoshida S, Shibuya K, Iizasa T, *et al.* Correlation between endobronchial ultrasonography (EBUS) images and histologic findings in normal and tumor-invaded bronchial wall. *Lung Cancer* 2002;35:65-71.
- Herth F, Ernst A, Schulz M, Becker H. Endobronchial ultrasound reliably differentiates between airway infiltration and compression by tumor. *Chest* 2003;123:458-62.
- Herth FJ, Becker HD, Ernst A. Ultrasound-guided transbronchial needle aspiration: An experience in 242 patients. *Chest* 2003;123:604-7.
- Herth F, Becker HD, Ernst A. Conventional vs endobronchial ultrasound-guided transbronchial needle aspiration: A randomized trial. *Chest* 2004;125:322-5.
- Herth FJ, Lunn W, Eberhardt R, Becker HD, Ernst A. Transbronchial versus transesophageal ultrasound-guided aspiration of enlarged mediastinal lymph nodes. *Am J Respir Crit Care Med* 2005;171:1164-7.
- Kurimoto N, Murayama M, Yoshioka S, Nishisaka T. Analysis of the internal structure of peripheral pulmonary lesions using endobronchial ultrasonography. *Chest* 2002;122:1887-94.

22. Chao TY, Lie CH, Chung YH, Wang JL, Wang YH, Lin MC. Differentiating peripheral pulmonary lesions based on images of endobronchial ultrasonography. *Chest* 2006;130:1191-7.
23. Herth FJ, Eberhardt R, Becker HD, Ernst A. Endobronchial ultrasound-guided transbronchial lung biopsy in fluoroscopically invisible solitary pulmonary nodules: A prospective trial. *Chest* 2006;129:147-50.
24. Kurimoto N, Miyazawa T, Okimasa S, Maeda A, Oiwa H, Miyazu Y, *et al.* Endobronchial ultrasonography using a guide sheath increases the ability to diagnose peripheral pulmonary lesions endoscopically. *Chest* 2004;126:959-65.
25. Steinfurt DP, Khor YH, Manser RL, Irving LB. Radial probe endobronchial ultrasound for the diagnosis of peripheral lung cancer: Systematic review and meta-analysis. *Eur Respir J* 2011;37:902-10.
26. Wang Memoli JS, Nietert PJ, Silvestri GA. Meta-analysis of guided bronchoscopy for the evaluation of the pulmonary nodule. *Chest* 2012;142:385-93.
27. Czarnicka K, Yasufuku K. Interventional pulmonology: Focus on pulmonary diagnostics. *Respirology* 2013;18:47-60.
28. Yasufuku K, Chiyo M, Sekine Y, Chhajed PN, Shibuya K, Iizasa T, *et al.* Real-time endobronchial ultrasound-guided transbronchial needle aspiration of mediastinal and hilar lymph nodes. *Chest* 2004;126:122-8.
29. Gu P, Zhao YZ, Jiang LY, Zhang W, Xin Y, Han BH. Endobronchial ultrasound-guided transbronchial needle aspiration for staging of lung cancer: A systematic review and meta-analysis. *Eur J Cancer* 2009;45:1389-96.
30. Dong X, Qiu X, Liu Q, Jia J. Endobronchial ultrasound-guided transbronchial needle aspiration in the mediastinal staging of non-small cell lung cancer: A meta-analysis. *Ann Thorac Surg* 2013;96:1502-7.
31. Varela-Lema L, Fernández-Villar A, Ruano-Ravina A. Effectiveness and safety of endobronchial ultrasound-transbronchial needle aspiration: A systematic review. *Eur Respir J* 2009;33:1156-64.
32. Yasufuku K, Pierre A, Darling G, de Perrot M, Waddell T, Johnston M, *et al.* A prospective controlled trial of endobronchial ultrasound-guided transbronchial needle aspiration compared with mediastinoscopy for mediastinal lymph node staging of lung cancer. *J Thorac Cardiovasc Surg* 2011;142:1393-400.e1.
33. Andrade RS, Podgaetz E, Rueth NM, Majumder K, Hall E, Saric C, *et al.* Endobronchial ultrasonography versus mediastinoscopy: A single-institution cost analysis and waste comparison. *Ann Thorac Surg* 2014;98:1003-7.
34. Fritscher-Ravens A, Davidson BL, Hauber HP, Bohuslavizki KH, Bobrowski C, Lund C, *et al.* Endoscopic ultrasound, positron emission tomography, and computerized tomography for lung cancer. *Am J Respir Crit Care Med* 2003;168:1293-7.
35. Tremblay A, Stather DR, Maceachern P, Khalil M, Field SK. A randomized controlled trial of standard vs endobronchial ultrasonography-guided transbronchial needle aspiration in patients with suspected sarcoidosis. *Chest* 2009;136:340-6.
36. Agarwal R, Srinivasan A, Aggarwal AN, Gupta D. Efficacy and safety of convex probe EBUS-TBNA in sarcoidosis: A systematic review and meta-analysis. *Respir Med* 2012;106:883-92.
37. Asano F, Aoe M, Ohsaki Y, Okada Y, Sasada S, Sato S, *et al.* Complications associated with endobronchial ultrasound-guided transbronchial needle aspiration: A nationwide survey by the Japan Society for Respiratory Endoscopy. *Respir Res* 2013;14:50.
38. Haas AR, Vachani A, Serman DH. Advances in diagnostic bronchoscopy. *Am J Respir Crit Care Med* 2010;182:589-97.
39. Schwarz Y, Mehta AC, Ernst A, Herth F, Engel A, Besser D, *et al.* Electromagnetic navigation during flexible bronchoscopy. *Respiration* 2003;70:516-22.
40. Leong S, Ju H, Marshall H, Bowman R, Yang I, Ree AM, *et al.* Electromagnetic navigation bronchoscopy: A descriptive analysis. *J Thorac Dis* 2012;4:173-85.
41. Schwarz Y, Greif J, Becker HD, Ernst A, Mehta A. Real-time electromagnetic navigation bronchoscopy to peripheral lung lesions using overlaid CT images: The first human study. *Chest* 2006;129:988-94.
42. Lamprecht B, Porsch P, Pirich C, Studnicka M. Electromagnetic navigation bronchoscopy in combination with PET-CT and rapid on-site cytopathologic examination for diagnosis of peripheral lung lesions. *Lung* 2009;187:55-9.
43. Makris D, Scherpereel A, Leroy S, Bouchindhomme B, Faivre JB, Remy J, *et al.* Electromagnetic navigation diagnostic bronchoscopy for small peripheral lung lesions. *Eur Respir J* 2007;29:1187-92.
44. Eberhardt R, Anantham D, Herth F, Feller-Kopman D, Ernst A. Electromagnetic navigation diagnostic bronchoscopy in peripheral lung lesions. *Chest* 2007;131:1800-5.
45. Eberhardt R, Anantham D, Ernst A, Feller-Kopman D, Herth F. Multimodality bronchoscopic diagnosis of peripheral lung lesions: A randomized controlled trial. *Am J Respir Crit Care Med* 2007;176:36-41.
46. Gex G, Pralong JA, Combescure C, Seijo L, Rochat T, Soccal PM. Diagnostic yield and safety of electromagnetic navigation bronchoscopy for lung nodules: A systematic review and meta-analysis. *Respiration* 2014;87:165-76.
47. Dale CR, Madtes DK, Fan VS, Gorden JA, Veenstra DL. Navigational bronchoscopy with biopsy versus computed tomography-guided biopsy for the diagnosis of a solitary pulmonary nodule: A cost-consequences analysis. *J Bronchology Interv Pulmonol* 2012;19:294-303.
48. Seijo LM, de Torres JP, Lozano MD, Bastarriga G, Alcaide AB, Lacunza MM, *et al.* Diagnostic yield of electromagnetic navigation bronchoscopy is highly dependent on the presence of a Bronchus sign on CT imaging: Results from a prospective study. *Chest* 2010;138:1316-21.
49. Gordon S. Clinical reports of rare cases, occurring in the Whit worth and Hardwicke Hospitals: Most extensive pleuritic effusion rapidly becoming purulent, paracentesis, introduction of a drainage tube, recovery, examination of interior of pleura by the endoscope. *Dubl Q J Med Sci* 1866;41:83-90.
50. Jacobaeus HC. The Possibilities for Performing Cystoscopy in Examinations of Serous Cavities (Über die Möglichkeit, die Zystoskopie bei Untersuchungen seröser Höhlungen anzuwenden). *Munch Med Wochenschr* 1910;40:2090-2.
51. Lee P, Colt HG. Pleuroscopy in 2013. *Clin Chest Med* 2013;34:81-91.
52. Bhatnagar R, Maskell NA. Medical pleuroscopy. *Clin Chest Med* 2013;34:487-500.
53. Munavvar M, Khan MA, Edwards J, Waqaruddin Z, Mills J. The autoclavable semirigid thoracoscope: The way forward in pleural disease? *Eur Respir J* 2007;29:571-4.
54. Rozman A, Camlek L, Kern I, Malovrh MM. Semirigid thoracoscopy: An effective method for diagnosing pleural malignancies. *Radiol Oncol* 2014;48:67-71.
55. Wilsher ML, Veale AG. Medical thoracoscopy in the diagnosis of unexplained pleural effusion. *Respirology* 1998;3:77-80.
56. Rodgers BM, Moazam F, Talbert JL. Thoracoscopy. Early diagnosis of interstitial pneumonitis in the immunologically suppressed child. *Chest* 1979;75:126-30.
57. Vansteenkiste J, Verbeke E, Thomeer M, Van Haecke P, Eeckhout AV, Demedts M. Medical thoracoscopic lung biopsy in interstitial lung disease: A prospective study of biopsy quality. *Eur Respir J* 1999;14:585-90.
58. Kern L, Robert J, Brutsche M. Management of parapneumonic effusion and empyema: Medical thoracoscopy and surgical approach. *Respiration* 2011;82:193-6.
59. Weissberg D, Kaufmann M. Diagnostic and therapeutic pleuroscopy. Experience with 127 patients. *Chest* 1980;78:732-5.
60. Sakuraba M, Masuda K, Hebisawa A, Sagara Y, Komatsu H. Diagnostic value of thoracoscopic pleural biopsy for pleurisy under local anaesthesia. *ANZ J Surg* 2006;76:722-4.

61. Davies HE, Nicholson JE, Rahman NM, Wilkinson EM, Davies RJ, Lee YC. Outcome of patients with nonspecific pleuritis/fibrosis on thoracoscopic pleural biopsies. *Eur J Cardiothorac Surg* 2010;38:472-7.
62. Maskell NA, Butland RJ, Pleural Diseases Group, Standards of Care Committee, British Thoracic Society. BTS guidelines for the investigation of a unilateral pleural effusion in adults. *Thorax* 2003;58 Suppl 2:i18-17.
63. Diacon AH, Van de Wal BW, Wyser C, Smedema JP, Bezuidenhout J, Bolliger CT, *et al*. Diagnostic tools in tuberculous pleurisy: A direct comparative study. *Eur Respir J* 2003;22:589-91.
64. Loddenkemper R, Mai J, Scheffler N, Brandt HJ. Prospective individual comparison of blind needle biopsy and of thoracoscopy in the diagnosis and differential diagnosis of tuberculous pleurisy. *Scand J Respir Dis Suppl* 1978;102:196-8.
65. Brims FJ, Arif M, Chauhan AJ. Outcomes and complications following medical thoracoscopy. *Clin Respir J* 2012;6:144-9.
66. Metintas M, Ak G, Yildirim H, Danacioglu S, Dundar E, Metintas S. The safety of medical thoracoscopy in a group at high risk for complications. *J Bronchology Interv Pulmonol* 2013;20:224-31.
67. Asano F. Virtual bronchoscopic navigation. *Clin Chest Med* 2010;31:75-85.
68. Amorico MG, Drago A, Vetrucchio E, Bollino F, Pizzuti G, Gallo E. Tracheobronchial stenosis: Role of virtual endoscopy in diagnosis and follow-up after therapy. *Radiol Med* 2006;111:1064-77.
69. Shinagawa N, Yamazaki K, Onodera Y, Asahina H, Kikuchi E, Asano F, *et al*. Factors related to diagnostic sensitivity using an ultrathin bronchoscope under CT guidance. *Chest* 2007;131:549-53.
70. Tachihara M, Ishida T, Kanazawa K, Sugawara A, Watanabe K, Uekita K, *et al*. A virtual bronchoscopic navigation system under X-ray fluoroscopy for transbronchial diagnosis of small peripheral pulmonary lesions. *Lung Cancer* 2007;57:322-7.
71. Asahina H, Yamazaki K, Onodera Y, Kikuchi E, Shinagawa N, Asano F, *et al*. Transbronchial biopsy using endobronchial ultrasonography with a guide sheath and virtual bronchoscopic navigation. *Chest* 2005;128:1761-5.
72. Lacasse Y, Martel S, Hébert A, Carrier G, Raby B. Accuracy of virtual bronchoscopy to detect endobronchial lesions. *Ann Thorac Surg* 2004;77:1774-80.
73. Zaric B, Perin B, Becker HD, Herth FF, Eberhardt R, Djuric M, *et al*. Autofluorescence imaging videobronchoscopy in the detection of lung cancer: From research tool to everyday procedure. *Expert Rev Med Devices* 2011;8:167-72.
74. Chen W, Gao X, Tian Q, Chen L. A comparison of autofluorescence bronchoscopy and white light bronchoscopy in detection of lung cancer and preneoplastic lesions: A meta-analysis. *Lung Cancer* 2011;73:183-8.
75. van Rens MT, Schramel FM, Elbers JR, Lammers JW. The clinical value of lung imaging fluorescence endoscopy for detecting synchronous lung cancer. *Lung Cancer* 2001;32:13-8.
76. Piérard P, Faber J, Hutsebaut J, Martin B, Plat G, Sculier JP, *et al*. Synchronous lesions detected by autofluorescence bronchoscopy in patients with high-grade preinvasive lesions and occult invasive squamous cell carcinoma of the proximal airways. *Lung Cancer* 2004;46:341-7.
77. Breuer RH, Pasic A, Smit EF, van Vliet E, Vonk Noordegraaf A, Risse EJ, *et al*. The natural course of preneoplastic lesions in bronchial epithelium. *Clin Cancer Res* 2005;11:537-43.
78. Kennedy TC, McWilliams A, Edell E, Sutedja T, Downie G, Yung R, *et al*. Bronchial intraepithelial neoplasia/early central airways lung cancer: ACCP evidence-based clinical practice guidelines (2nd edition). *Chest* 2007;132:221S-33.
79. Shibuya K, Nakajima T, Fujiwara T, Chiyo M, Hoshino H, Moriya Y, *et al*. Narrow band imaging with high-resolution bronchovideoscopy: A new approach for visualizing angiogenesis in squamous cell carcinoma of the lung. *Lung Cancer* 2010;69:194-202.
80. Shibuya K, Hoshino H, Chiyo M, Iyoda A, Yoshida S, Sekine Y, *et al*. High magnification bronchovideoscopy combined with narrow band imaging could detect capillary loops of angiogenic squamous dysplasia in heavy smokers at high risk for lung cancer. *Thorax* 2003;58:989-95.
81. Herth FJ, Eberhardt R, Anantham D, Gompelmann D, Zakaria MW, Ernst A. Narrow-band imaging bronchoscopy increases the specificity of bronchoscopic early lung cancer detection. *J Thorac Oncol* 2009;4:1060-5.

Cite this article as: Al-Zubaidi N, Soubani AO. Advances in diagnostic interventional pulmonology. *Avicenna J Med* 2015;5:57-66.

Source of Support: Nil, **Conflict of Interest:** None declared.

"Quick Response Code" link for full text articles

The journal issue has a unique new feature for reaching to the journal's website without typing a single letter. Each article on its first page has a "Quick Response Code". Using any mobile or other hand-held device with camera and GPRS/other internet source, one can reach to the full text of that particular article on the journal's website. Start a QR-code reading software (see list of free applications from <http://tinyurl.com/yzlh2tc>) and point the camera to the QR-code printed in the journal. It will automatically take you to the HTML full text of that article. One can also use a desktop or laptop with web camera for similar functionality. See <http://tinyurl.com/2bw7fn3> or <http://tinyurl.com/3ysr3me> for the free applications.