

The Value of Contrast-Enhanced Ultrasound in the Evaluation of Carotid Web

Qingqing Zhou^{\dagger}, Rui Li^{\dagger}, Shuo Feng, Fengling Qu, Chunrong Tao, Wei Hu, Yuyou Zhu^{*} and Xinfeng Liu^{*}

Stroke Center & Department of Neurology, The First Affiliated Hospital of USTC, Division of Life Sciences and Medicine, University of Science and Technology of China, Hefei, China

OPEN ACCESS

Edited by:

Bing Tian, Naval Medical University, China

Reviewed by:

Gador Canton, University of Washington, United States Anastasios Mpotsaris, München Hospital, Germany

*Correspondence:

Yuyou Zhu zhuyuyou2020@126.com Xinfeng Liu xfliu2@vip.163.com

[†]These authors have contributed equally to this work and share first authorship

Specialty section:

This article was submitted to Stroke, a section of the journal Frontiers in Neurology

Received: 24 January 2022 Accepted: 25 March 2022 Published: 27 April 2022

Citation:

Zhou Q, Li R, Feng S, Qu F, Tao C, Hu W, Zhu Y and Liu X (2022) The Value of Contrast-Enhanced Ultrasound in the Evaluation of Carotid Web. Front. Neurol. 13:860979. doi: 10.3389/fneur.2022.860979 **Objectives:** The purpose of this study was to investigate whether contrast-enhanced ultrasound (CEUS) is more advantageous than conventional ultrasound in the diagnosis of carotid web (CaW) and to compare the clinical characteristics of patients in different age groups.

Methods: Seventeen patients admitted to the hospital from October 2019 to December 2021 were included in our study. Patients were initially diagnosed with CaW using digital subtraction angiography (DSA), and conventional ultrasound and CEUS were completed. Baseline patient data were analyzed and compared between the <60 years old CaW group and the \geq 60 years old CaW group to explore the differences between the two groups. Then, comparing the accuracy of conventional ultrasound and CEUS.

Results: A total of 17 CaW patients participated in this study, including 4 female patients (23.5%) and 13 male patients (76.5%), with an average age of 59.41 (±10.86) years. There were 9 patients (52.9%) with left CaW and 8 patients (47.1%) with right CaW. Acute ischemic stroke (AIS) occurred in 14 patients (82.4%). Thrombosis occurred in five of 17 patients (29.4%). There was a significant statistical difference about the thrombosis between the <60 years old CaW group and the ≥60 years old CaW group [<60 years group: 0 (0%), ≥60 years group: 5 (62.5%), P = 0.005]. Seven patients (41.2%) received medical management, nine patients (52.9%) had carotid artery stenting (CAS), and one patient (5.9%) had carotid endarterectomy (CEA). None of the patients had recurrent stroke during the follow-up period. The diagnostic rate of CaW and thrombus by CEUS was higher than that by conventional ultrasound, and there was a significant statistical difference in the diagnosis of thrombus between CEUS and conventional ultrasound ($\chi 2 = 4.286$, P = 0.038).

Conclusions: CEUS may have a higher diagnostic accuracy for CaW with thrombosis, and it has a higher clinical application prospect.

Keywords: carotid web, stroke, contrast-enhanced ultrasound, diagnosis, thrombus

1

INTRODUCTION

Stroke is a disease with high morbidity and disability rates (1) and is the second leading cause of death worldwide (2). Carotid web (CaW) can be detected in nearly 5% of young cryptogenic stroke patients (3). Therefore, CaW is a risk factor in cryptogenic stroke (4). CaW is a kind of endovascular variation caused by fibromuscular dysplasia (FMD) (5). It usually originates from the posterior wall of the carotid bulb and protrudes into the lumen, presenting a shelf-like structure in morphology (6). FMD was first proposed by Connett and Lansche (7), and the term "web" was first described in the literature by Momose and New (8). CaW is commonly associated with the occurrence of an ipsilateral cerebral infarction or transient ischemic attack (TIA) (9), suggesting its involvement in potential stroke mechanisms (3). CaW is prevalent in 1-7% of the population (10) and is more common in younger patients with cryptogenic stroke (3).

Although there are definite morphological characteristics of CaW, the diagnosis of CaW is clinically difficult and easily misdiagnosed or missed (11) because of its rarity, small size, and insufficient understanding (12). Conventional ultrasound is a non-invasive, rapid, and convenient method. It can be repeated many times and has a wide range of applicability (13). Contrast-enhanced ultrasound (CEUS) is a non-invasive method developed using conventional ultrasound technology as a foundation that provides more information, better image quality, and more quantitative data through intravenous injection of contrast agent as tracer (13). CEUS can clearly show conditions in the lumen, such as whether there is a contrast filling defect, and evaluate the degree of thrombus formation in the lumen. Therefore, CEUS is often used to display neovascularization in plaques in both symptomatic and asymptomatic patients, identify plaque vulnerability, and find the location of the thrombus and the site of involvement (14). CEUS is a more accurate method to measure the stenosis of lumen than conventional angiography and magnetic resonance angiography (MRA) (15).

Previous studies have explored the diagnosis of CaW using computed tomographic angiogram (CTA), high-resolution magnetic resonance imaging (MRI), and conventional ultrasound (16). However, few studies have explored the diagnostic value of CEUS for CaW. In particular, the diagnosis of superimposed thrombosis by CEUS has not yet been reported. Therefore, there is some confusion about the application value of CEUS in CaW and thrombosis. In addition, the incidence and severity of stroke is age-related and increases with age (17). The elderly patients with acute ischemic stroke (AIS) showed specific characteristics and epidemiology, with more baseline comorbidities, disability and higher NIHSS score at admission compared with younger patients (18). Moreover, the rate of thrombosis increases with age (19). To our knowledge, no studies have reported the characteristics of CaW in different age groups. Therefore, the purpose of this study was to identify different manifestations of CaW and thrombosis using CEUS and to explore the diagnostic value of CEUS. In addition, comparing the clinical characteristics of patients with CaWs in different age groups.

METHODS

Study Population and Design

Patients diagnosed with CaW at the First Affiliated Hospital of the University of Science and Technology of China from October 2019 to December 2021 were retrospectively analyzed. The inclusion criteria were as follows: (1) age older than 18 years; (2) digital subtraction angiography (DSA) used to diagnose CaW; (3) improved conventional ultrasound and CEUS examination. The exclusion criteria were as follows: (1) incomplete medical history; (2) severe infection, tumor, failure of the liver, kidney, or respiratory system; (3) no follow-up data. Baseline characteristics and associated risk factors were collected, including sex, age, hypertension, diabetes, hyperlipidemia, coronary heart disease, history of stroke, alcohol, and smoking. In addition, the lowdensity lipoprotein (LDL), high-density lipoprotein (HDL), glucose, total cholesterol (TC), and triglyceride (TG) levels of patients were also recorded. Moreover, the length, width, location of CaWs, and degree of carotid artery stenosis were measured.

Imaging Assessment and Analysis

The diagnosis of CaW was achieved with DSA, which was chosen for its high temporal and spatial resolution (20). DSA is considered the gold standard for CaW diagnosis (9). The CaW showed a contrast filling defect when assessed with DSA (21) (Figure 1). On conventional ultrasound, the CaW appears as a hypoechoic plaque with an axial shelf-like structure (16) (Figure 2). Upon assessment with CEUS, CaW showed delayed filling of contrast agent. Imaging examination results were read independently and blinded by two physicians in the department of neurology. If there were inconsistent judgments, they were determined after further discussion.

Statistical Analysis

Statistical analysis was performed in SPSS 22.0 software (IBM SPSS Statistics 22.0). Categorical variables are presented as numbers (%). Continuous variables that were normally distributed were described as the mean \pm standard deviation. Continuous variables that were not normally distributed were presented as the median and quartile intervals. The Chi-square test was used when comparing categorical variables. Continuous variables were compared using the *t*-test or Mann-Whitney *U*-test. *P* < 0.05 indicated that there was statistical difference.

RESULTS

A total of 17 CaW patients were enrolled in this study, including 4 females (23.5%) and 13 males (76.5%), with an average age of 59.41 (\pm 10.86) years (**Table 1**). All 17 patients had unilateral CaW, including nine patients (52.9%) with left CaW and eight patients (47.1%) with right CaW. AIS occurred in 14 patients (82.4%). Among the 17 patients, 13 patients (76.5%) had hypertension, one patient (5.9%) had hyperlipidemia, eight patients (47.1%) had diabetes, two patients (11.8%) had coronary heart disease, and six patients had (35.3%) a history of stroke. Thrombosis occurred in five of 17 patients (29.4%). The median

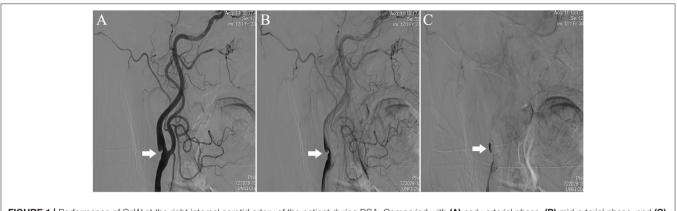

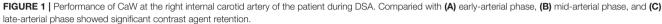

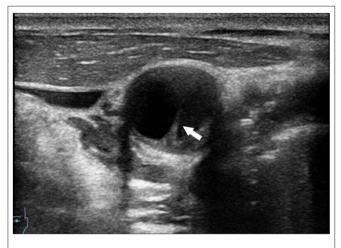

FIGURE 2 | Conventional ultrasound showing axial view of CaW (arrow indicates shelf-like CaW).

systolic blood pressure (SBP) value was 129 mmHg (IQR, 118– 143 mmHg), the median diastolic blood pressure (DBP) value was 77 mmHg (IQR, 72–88 mmHg), and the median glucose value was 5.46 mmol/L (IQR, 4.89–6.08 mmol/L). The median TG value was 1.17 mmol/L (IQR, 0.73–1.94 mmol/L), the median TC value was 3.59 mmol/L (IQR, 2.91–4.88 mmol/L), the median HDL value was 1.12 mmol/L (IQR, 0.90–1.38 mmol/L), and the median LDL value was 2.06 mmol/L (IQR, 1.23–3.00 mmol/L).

The clinical difference between the <60 years old CaW group and the \geq 60 years old CaW group was compared in **Table 2**. The median admission glucose level in the <60 years old CaW group was found to be higher than the \geq 60 years old CaW group [<60 years: 5.47 mmol/L (IQR, 4.88–6.69 mmol/L), \geq 60 years: 5.39 mmol/L (IQR, 4.84–5.39 mmol/L)]. In addition, the median TC and LDL levels of patients in the <60 years old CaW group were higher than that of patients in the \geq 60 years old CaW group [TC: < 60 years 4.51 mmol/L (IQR, 2.91–5.47 mmol/L), \geq 60 years 0ld 3.28 mmol/L (IQR, 2.89–4.37 mmol/L); LDL: <60 years 2.84 mmol/L (IQR, 1.12–3.47 mmol/L), \geq 60 years old 1.68 TABLE 1 | Clinical characteristics of CaW patients.

Characteristics	All patients ($N = 17$)
Age, yr, mean (±SD)	59.41 (±10.86)
Sex (male), <i>n</i> (%)	13 (76.5)
Hypertension, n (%)	13 (76.5)
Dyslipidemia, n (%)	1 (5.9)
Diabetes, n (%)	8 (47.1)
Coronary heart disease, n (%)	2 (11.8)
History of stroke, n (%)	6 (35.3)
SBP, mmHg, Median (IQR)	129 (118–143)
DBP, mmHg, Median (IQR)	77 (72–88)
Glucose, mmol/L, Median (IQR)	5.46 (4.89-6.08)
TG, mmol/L, Median (IQR)	1.17 (0.73–1.94)
TC, mmol/L, Median (IQR)	3.59 (2.91–4.88)
HDL, mmol/L, Median (IQR)	1.12 (0.90–1.38)
LDL, mmol/L, Median (IQR)	2.06 (1.23-3.00)
Stenosis (%), Median (IQR)	40 (30–50)
AIS, n (%)	14 (82.4)
Left CaW, n (%)	9 (52.9)
Thrombosis, <i>n</i> (%)	5 (29.4)
Smoking, n (%)	5 (29.4)
Alcohol, n (%)	3 (17.6)

AIS, acute ischemic stroke; CaW, carotid web; DBP, diastolic blood pressure; HDL, highdensity lipoprotein; LDL, low-density lipoprotein; TC, total cholesterol; TG, triglyceride; SBP, systolic blood pressure; yr, year.

mmol/L (IQR, 1.28–2.27 mmol/L)]. Furthermore, there was a significant statistical difference about the thrombosis between the two groups [<60 years: 0 (0%), \geq 60 years: 5 (62.5%), P = 0.005].

Seventeen patients received the corresponding treatment strategy after admission (**Table 3**), of whom seven patients (41.2%) received medical management, nine patients (52.9%) received carotid artery stenting (CAS), and one patient (5.9%) received carotid endarterectomy (CEA). Among patients who received medical management, there were five patients (71.4%) had right CaW, median length 7.1 mm (IQR, 4.5–13.0 mm),

TABLE 2 | Comparison of characteristics between the <60 years old CaW group and the ≥60 years old CaW group.

Characteristics	Age $<$ 60 years (N = 9)	Age \geq 60 years (N = 8)	P-value 0.410	
Sex (male), n (%)	8 (88.9)	5 (62.5)		
Hypertension, n (%)	6 (66.7)	7 (87.5)	0.312	
Dyslipidemia, n (%)	1 (11.1)	O (O)	0.331	
Diabetes, n (%)	5 (55.6)	3 (37.5)	0.457	
Coronary heart disease, n (%)	1 (11.1)	1 (12.5)	0.929	
History of stroke, n (%)	3 (33.3)	3 (37.5)	0.858	
SBP, mmHg, Median (IQR)	138 (120, 145)	126 (112, 138)	0.423	
DBP, mmHg, Median (IQR)	77 (70, 88)	77 (71, 91)	1.000	
Glucose, mmol/L, Median (IQR)	5.47 (4.88, 6.69)	5.39 (4.84, 5.39)	0.541	
TG, mmol/L, Median (IQR)	1.17 (0.69, 2.44)	1.18 (0.81, 1.60)	0.606	
TC, mmol/L, Median (IQR)	4.51 (2.91, 5.47)	3.28 (2.89, 4.37)	0.277	
HDL, mmol/L, Median (IQR)	1.04 (0.83, 1.34)	1.24 (0.95, 1.41)	0.673	
LDL, mmol/L, Median (IQR)	2.84 (1.12, 3.47)	1.68 (1.28, 2.27)	0.481	
Stenosis (%), Median (IQR)	40.0 (30.0, 55.0)	35.0 (22.5, 47.5)	0.370	
AIS, n (%)	7 (77.8)	7 (87.5)	0.600	
Left CaW, n (%)	5 (55.6)	4 (50.0)	0.819	
Thrombosis, n (%)	O (O)	5 (62.5)	0.005	
Smoking, n (%)	4 (44.4)	1 (12.5)	0.149	
Alcohol, n (%)	3 (33.3)	O (O)	0.072	

AIS, acute ischemic stroke; CaW, carotid web; DBP, diastolic blood pressure; HDL, high-density lipoprotein; LDL, low-density lipoprotein; TC, total cholesterol; TG, triglyceride; SBP, systolic blood pressure; yr, year; The bold values means p < 0.05.

TABLE 3 | Treatment of patients with CaW.

Treatment	N	Age (yr), Median (IQR)	Sex (male), n (%)	Location (right), n (%)	Length (mm), Median (IQR)	Width (mm), Median (IQR)	Stenosis (%), Median (IQR)	Follow up (month), Median (IQR)	Recurrence, n (%)
Medical management	7	58 (53–64)	4 (57.1)	5 (71.4)	7.1 (4.5–13.0)	2.5 (1.6–2.9)	30 (25–50)	11 (4–13)	0
CAS	9	63 (49–72)	8 (88.9)	2 (22.2)	8.7 (5.1–11.4)	2.5 (1.6–4.1)	40 (30–55)	9 (6–20)	0
CEA	1	58	1 (100)	1 (100)	8.9	5.1	50	2	0

CAS, carotid artery stenting; CaW, carotid web; CEA, carotid endarterectomy; yr, year.

median width 2.5 mm (IQR, 1.6–2.9 mm), median stenosis rate 30% (IQR, 25–50%), and no recurrence at a median follow-up of 11 months (IQR, 4–13 months). Among patients who underwent CAS, seven patients (77.8%) had left CaW, with median length of 8.7 mm (IQR, 5.1–11.4 mm), a median width of 2.5 mm (IQR, 1.6–4.1 mm), a median stenosis rate of 40% (IQR, 30–55%), and no recurrence at a median follow up of 9 months (IQR, 6–20 months). Only 1 patient received CEA.

Upon conventional ultrasound, CaW appeared as a hypoechoic plaque that protrudes into the lumen. On CEUS, delayed infusion of the contrast agent was observed and a perfusion defect was revealed (**Figure 3**), where the web was located, to be protruding into the lumen after the injection of contrast agent. All 17 patients with CaW underwent conventional ultrasound and CEUS (**Table 4**). Among them, 16 patients (94.1%) with CaW were diagnosed by CEUS, and 1 patient was missed. Fourteen patients (82.4%) were diagnosed by conventional ultrasound, and three patients were missed. We found there was no statistical difference when comparing

conventional ultrasound to CEUS in the diagnosis of CaW (P = 0.287). DSA confirmed thrombosis in five of 17 patients, five patients were diagnosed by CEUS (100%) and two patients were diagnosed by conventional ultrasound (40%), indicating that CEUS was statistically better than conventional ultrasound in the diagnosis of thrombosis ($\chi 2 = 4.286$, P = 0.038).

DISCUSSION

The pathological characteristics of CaW are intimal thickening of the carotid artery and proliferation of fibroblasts (22). Angiography showed that most of the shelf-like structures associated with CaW were convex into the lumen (20). However, the exact etiology of CaW is still unclear and could involve factors such as genetics, presence of chronic vascular injury, hormone levels, and trophoblast vascular abnormalities (23). Our results found that hypertension accounted for a higher proportion of risk factors (76.5%), followed by diabetes (47.1%) and then smoking history (29.4%). Hypertension is associated with the

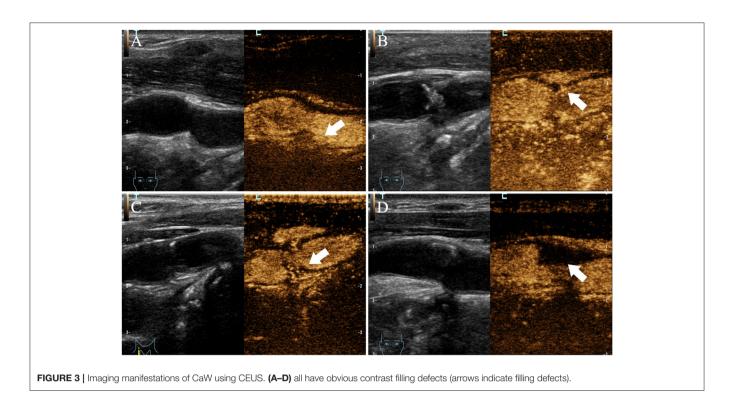

onset of stroke and small-vessel disease (24). Therefore, it is very important for patients with CaW to control their blood pressure. In addition, fourteen patients (82.4%) experienced AIS. There was no significant difference when looking at the prevalence of the left CaW group and the right CaW group, which is consistent with previous study (25). Moreover, our results showed that there were statistical differences in the thrombosis between the <60 years old CaW group and the \geq 60 years old CaW group (P = 0.005). However, there was no statistical difference in hematological indexes between the two groups. In this study, the proportion of male CaW patients was higher than that of female CaW patients, which contradicted the previous conclusion that there were more female patients than male patients (26, 27). This may be due to selection bias in the preponderance of male patients.

CaW leads to lumen stenosis and produces greater hemodynamic changes than atherosclerosis of a similar degree of lumen stenosis (10). The shelf-like structures of the CaW alter the distal hemodynamic pattern (22), resulting in the formation of a superimposed thrombus at the vortex (16). Superimposed thrombosis is associated with slow filling defects and turbulent blood flow (28). Thromboembolism can lead to stroke and neurological deterioration (29). Therefore, the examination of thrombosis is very important. Early detection of thrombi and taking corresponding treatment measures play an important role in saving patients' lives. In this study, the proportion of CaW patients with thrombosis reached 29.4%. Particularly, all patients with thrombosis were in the ≥ 60 years group, indicating that the incidence of CaW with thrombosis was higher in elderly patients. The risk of arterial and venous thrombosis increases with age (19, 30), which may be related to thrombin generation

 $\ensuremath{\mathsf{TABLE 4}}\xspace$ | Comparison of conventional ultrasound and CEUS in the diagnosis of CaW and thrombosis.

	Conventional ultrasound n(%)	CEUS n(%)	χ2	P-value
CaW ($n = 17$)	14 (82.4)	16 (94.1)	1.133	0.287
Thrombosis ($n = 5$)	2 (40.0)	5 (100)	4.286	0.038

CaW, carotid web; CEUS, contrast-enhanced ultrasound. The bold values means $\rho < 0.05.$

(31). The relationship and physiological mechanism between age and thrombosis in patients with CaW need to further study. Furthermore, the median stenosis rate of CaW patients was 40% (IQR, 30–50%). Patients with mild to moderate stenosis were at an increased risk of future vascular events (32).

There are many diagnostic methods for identifying CaWs. DSA has high temporal and spatial resolution, it can provide dynamic information on regional blood flow, which is the gold standard for CaW diagnosis (9). However, DSA is invasive and expensive (33, 34). Therefore, it is not suitable for routine examinations. CTA can quickly obtain high-resolution imaging and reconstructed-imaging in multiple planes (24). It can provide detailed vascular morphology information, and can distinguish between CaW, atherosclerosis, and artery dissection (35). However, CTA does not provide information on hemodynamics and lesion composition, and it exposes patients to radiation and iodine contrast agents (36). Conventional ultrasound is a non-invasive, convenient, and rapid examination method (37). Nevertheless, conventional ultrasound has limited depth and is highly dependent on doctors' subjectivity. CEUS was based

on conventional ultrasound, and has more advantages (38). SonoVue was used as a contrast agent for CEUS, and there were no serious adverse reactions and no significant effects on liver and kidney function, so it was easily accepted by patients. Additionally, it can enhance the carotid lumen, allowing for a more in-depth assessment of arterial wall. CEUS can clearly show plaques in various parts of the vessel by signs of filling defects (39), provide higher image resolution and more quantitative data, such as quantitative plaque angiogenesis (13). Nevertheless, CEUS requires a high level of technical expertise from doctors because of the limited time-of-use of contrast agent. Conventional ultrasound and CEUS are important tools in the detection of carotid artery plaques, which indicates they have good diagnostic value for characterizing carotid artery plaques with cerebrovascular events (40). Some studies explored the diagnostic rate of atherosclerosis by CEUS and conventional ultrasound (41), and the results showed that CEUS could identify atherosclerotic plaques at a higher frequency (P = 0.02). Although CEUS does not show a high advantage in the diagnosis of CaW, it does show an advantage in the diagnosis of thrombus. The occurrence of AIS in CaW patients was associated with thrombus (34). Therefore, it is crucial to diagnose thrombosis timely for the treatment and medication of patients.

The treatment strategies for CaW mainly include medical management, CAS, and CEA. However, whether any of these treatment strategies are optimal remains unclear. Medical management alone has a higher recurrence rate (25). Although surgery is a first-line treatment strategy, patients may be at risk of vascular occlusion and more severe carotid stenosis (25, 42). CAS is the preferred treatment strategy because of its safety and effectiveness (43). Moreover, it has fewer perioperative complications (44). In this study, medical management, CAS, and CEA were used. The medical management in this study was antiplatelet therapy, including aspirin and cilostazol tablets. Antiplatelet therapy was chosen in most studies, and anticoagulant therapy was recommended by only few physicians (35). In a recent paper, Guglielmi et al. showed that 93% of ipsilateral CaW patients received drug therapy. Most of these patients were treated with antiplatelet therapy. However, the incidence of recurrent stroke was relatively higher in patients receiving anticoagulant therapy (27). Therefore, antiplatelet therapy is a reasonable treatment strategy in the patients with transient ischemic stroke or minor stroke (6). We suggested that antiplatelet therapy can be used in asymptomatic patients or patients with low stenosis rate of carotid artery, and surgical intervention is preferred for CaW patients with recurrent ischemic stroke. During the follow-up period, there was no recurrence of stroke in the CaW patients and the prognosis was good, indicating that these three methods are safe and effective. Due to the short follow-up period, long-term follow-up studies can be carried out in the future to explore the impact of different treatment strategies on the long-term prognosis of CaW patients.

CaW should be considered as a factor in patients with cryptogenic stroke. Doctors should improve their understanding of CaWs because CaW has a high risk of recurrence and early recognition and treatment are needed to help decrease the risk of additional strokes (3). This paper has several limitations. We only analyzed 17 CaW patients, which is a small sample size. The large sample size and multi-center studies are needed to verify our views in the future. The second limitation was the absence of histopathological verification. Finally, we did not compare the diagnostic rates of CaW between CTA and CEUS.

CONCLUSIONS

CEUS may have a higher diagnostic accuracy for CaW with thrombosis, and it has a higher clinical application prospect for CaW patients.

DATA AVAILABILITY STATEMENT

The raw data supporting the conclusions of this article will be made available by the authors, without undue reservation.

ETHICS STATEMENT

Ethical review and approval was not required for the study on human participants in accordance with the local legislation and institutional requirements. The patients/participants provided their written informed consent to participate in this study. Written informed consent was obtained from the individual(s) for the publication of any potentially identifiable images or data included in this article.

AUTHOR CONTRIBUTIONS

QZ and RL interpreted the data and drafted the manuscript. SF and FQ were responsible for the study coordination and implementation. WH and CT were responsible for design and organization. YZ acquired the data and designed the research. XL was responsible for funding and supervision. All authors contributed to the article and approved the submitted version.

FUNDING

This work was supported by the National Natural Science Foundation of China (U20A20357), the Fundamental Research Funds for the Central Universities (WK9110000056), and by Program for Innovative Research Team of the First Affiliated Hospital of USTC.

ACKNOWLEDGMENTS

We gratefully acknowledge the patients for their consent and all the participants for their work.

SUPPLEMENTARY MATERIAL

The Supplementary Material for this article can be found online at: https://www.frontiersin.org/articles/10.3389/fneur. 2022.860979/full#supplementary-material

REFERENCES

- Feigin VL, Krishnamurthi R. Stroke prevention in the developing world. Stroke. (2011) 42:3655–8. doi: 10.1161/STROKEAHA.110.596858
- Wolosker N, Portugal MFC, da Silva MFA, Massaud R, Amaro E Jr., Jerussalmy C, et al. Epidemiological analysis of 37,424 carotid artery stenosis intervention procedures during 11 years in the public health system in brazil: stenting has been more common than endarterectomy. *Ann Vasc Surg.* (2021) 76:269–75. doi: 10.1016/j.avsg.2021.05.011
- Mac Grory B, Nossek E, Reznik ME, Schrag M, Jayaraman M, McTaggart R, et al. Ipsilateral internal carotid artery web and acute ischemic stroke: a cohort study, systematic review and meta-analysis. *PLoS ONE.* (2021) 16:e0257697. doi: 10.1371/journal.pone.0257697
- Rzepka M, Chmiela T, Bosowska J, Cebula M, Krzystanek E. Fibromuscular dysplasia/carotid web in angio-Ct imaging: a rare cause of ischemic stroke. *Medicina*. (2021) 57. doi: 10.3390/medicina57101112
- Joux J, Chausson N, Jeannin S, Saint-Vil M, Mejdoubi M, Hennequin JL, et al. Carotid-bulb atypical fibromuscular dysplasia in young afro-caribbean patients with stroke. *Stroke*. (2014) 45:3711–3. doi: 10.1161/STROKEAHA.114.007313
- Mac Grory B, Emmer BJ, Roosendaal SD, Zagzag D, Yaghi S, Nossek E. Carotid web: an occult mechanism of embolic stroke. *J Neurol Neurosurg Psychiatry*. (2020) 91:1283–9. doi: 10.1136/jnnp-2020-323938
- Connett MC, Lansche JM. Fibromuscular hyperplasia of the internal carotid artery: Report of a case. Ann Surg. (1965) 162:59–62. doi: 10.1097/0000658-196507000-00010
- Momose KJ, New PF. Non-atheromatous stenosis and occlusion of the internal carotid artery and its main branches. *Am J Roentgenol Radium Ther Nucl Med.* (1973) 118:550–66. doi: 10.2214/ajr.118.3.550
- Olindo S, Marnat G, Chausson N, Turpinat C, Smadja D, Gaillard N. Carotid webs associated with ischemic stroke. Updated general review and research directions. *Rev Neurol.* (2021) 177:627–38. doi: 10.1016/j.neurol.2020.09.007
- Park CC, El Sayed R, Risk BB, Haussen DC, Nogueira RG, Oshinski JN, et al. Carotid webs produce greater hemodynamic disturbances than atherosclerotic disease: a Dsa time-density curve study. *J Neurointerv Surg.* (2021). doi: 10.1136/neurintsurg-2021-017588
- 11. Osehobo EM, Nogueira RG, Koneru S, Al-Bayati AR, de Camara CP, Nahab F, et al. Carotid web: an under-recognized and misdiagnosed ischemic stroke etiology. *J Neurointerv Surg.* (2021). doi: 10.1136/neurintsurg-2021-017306
- 12. Mi X, Zhao Y, Shu J. A case of cryptogenic ischemic stroke caused by a carotid web. *Acta Neurol Belg.* (2021) 121:1847–9. doi: 10.1007/s13760-020-01326-1
- Cismaru G, Serban T, Tirpe A. Ultrasound methods in the evaluation of atherosclerosis: from pathophysiology to clinic. *Biomedicines*. (2021) 9. doi: 10.3390/biomedicines9040418
- Deyama J, Nakamura T, Takishima I, Fujioka D, Kawabata K, Obata JE, et al. Contrast-enhanced ultrasound imaging of carotid plaque neovascularization is useful for identifying high-risk patients with coronary artery disease. *Circ J*. (2013) 77:1499–507. doi: 10.1253/circj.CJ-12-1529
- Kono Y, Pinnell SP, Sirlin CB, Sparks SR, Georgy B, Wong W, et al. Carotid arteries: contrast-enhanced us angiography-preliminary clinical experience. *Radiology*. (2004) 230:561–8. doi: 10.1148/radiol.2302020318
- Zhu C, Li Z, Ju Y, Zhao X. Detection of carotid webs by Ct angiography, high-resolution Mri, and ultrasound. J Neuroimaging. (2021) 31:71– 5. doi: 10.1111/jon.12784
- Russo T, Felzani G, Marini C. Stroke in the very old: a systematic review of studies on incidence, outcome, and resource use. J Aging Res. (2011) 2011:108785. doi: 10.4061/2011/108785
- Sudre J, Venditti L, Ancelet C, Chassin O, Sarov M, Smadja D, et al. Reperfusion therapy for acute ischemic stroke in older people: an observational real-life study. J Am Geriatr Soc. (2021) 69:3167– 76. doi: 10.1111/jgs.17394
- Mahe I, Caulin C, Bergmann JF. [Age, an independent risk factor for thrombosis. Epidemiologic Data]. Presse Med. (2005) 34:878-86. doi: 10.1016/s0755-4982(05)84068-0
- Madaelil TP, Grossberg JA, Nogueira RG, Anderson A, Barreira C, Frankel M, et al. Multimodality imaging in carotid web. *Front Neurol.* (2019) 10:220. doi: 10.3389/fneur.2019.00220

- Semerano A, Mamadou Z, Desilles JP, Sabben C, Bacigaluppi M, Piotin M, et al. Carotid webs in large vessel occlusion stroke: clinical, radiological and thrombus histopathological findings. J Neurol Sci. (2021) 427:117550. doi: 10.1016/j.jns.2021.117550
- 22. Ozaki D, Endo T, Suzuki H, Sugiyama SI, Endo K, Itabashi R, et al. Carotid web leads to new thrombus formation: computational fluid dynamic analysis coupled with histological evidence. *Acta Neurochir.* (2020) 162:2583–8. doi: 10.1007/s00701-020-04272-2
- 23. Gao M, Lei J. Image and clinical analysis of common carotid web: a case report. BMC Med Imaging. (2021) 21:1. doi: 10.1186/s12880-020-00536-6
- Wang Y, Xu J, Zhao X, Wang D, Wang C, Liu L, et al. Association of hypertension with stroke recurrence depends on ischemic stroke subtype. *stroke.* (2013) 44:1232–7. doi: 10.1161/STROKEAHA.111.000302
- Olindo S, Chausson N, Signate A, Mecharles S, Hennequin JL, Saint-Vil M, et al. Stroke recurrence in first-ever symptomatic carotid web: a cohort study. J Stroke. (2021) 23:253–62. doi: 10.5853/jos.2020.05225
- Compagne KCJ, van Es A, Berkhemer OA, Borst J, Roos Y, van Oostenbrugge RJ, et al. Prevalence of carotid web in patients with acute intracranial stroke due to intracranial large vessel occlusion. *Radiology.* (2018) 286:1000– 7. doi: 10.1148/radiol.2017170094
- Guglielmi V, Compagne KCJ, Sarrami AH, Sluis WM, van den Berg LA, van der Sluijs PM, et al. Assessment of recurrent stroke risk in patients with a carotid web. *JAMA Neurol.* (2021) 78:826–33. doi: 10.1001/jamaneurol.2021.1101
- Choi PM, Singh D, Trivedi A, Qazi E, George D, Wong J, et al. Carotid webs and recurrent ischemic strokes in the era of Ct angiography. *Am J Neuroradiol.* (2015) 36:2134–9. doi: 10.3174/ajnr.A4431
- 29. Koge J, Matsumoto S, Nakahara I, Ishii A, Hatano T, Tanaka Y, et al. Impact of thrombus migration on clinical outcomes in patients with internal carotid artery occlusions and patent middle cerebral artery. *J Neurol Sci.* (2020) 412:116737. doi: 10.1016/j.jns.2020.116737
- Nurmohamed MT, Buller HR. ten Cate JW. Physiological changes due to age implications for the prevention and treatment of thrombosis in older patients. *Drugs Aging*. (1994) 5:20–33. doi: 10.2165/00002512-1994050 10-00003
- Haidl H, Cimenti C, Leschnik B, Zach D, Muntean W. Agedependency of thrombin generation measured by means of calibrated automated thrombography (cat). *Thromb Haemost.* (2006) 95:772–5. doi: 10.1160/TH05-10-0685
- 32. Cui L, Xing Y, Zhou Y, Wang L, Liu K, Zhang D, et al. Carotid intraplaque neovascularisation as a predictive factor for future vascular events in patients with mild and moderate carotid stenosis: an observational prospective study. *Ther Adv Neurol Disord*. (2021) 14. doi: 10.1177/17562864211023992
- 33. Lenck S, Labeyrie MA, Saint-Maurice JP, Tarlov N, Houdart E. Diaphragms of the carotid and vertebral arteries: an under-diagnosed cause of ischaemic stroke. *Eur J Neurol.* (2014) 21:586–93. doi: 10.1111/ ene.12343
- Ben Z, Wang J, Zhan J, Chen S. Ultrasonic characteristics of carotid webs. Neuroradiology. (2022) 64:95–8. doi: 10.1007/s00234-021-02757-0
- Kim SJ, Nogueira RG, Haussen DC. Current understanding and gaps in research of carotid webs in ischemic strokes: a review. JAMA Neurol. (2019) 76:355–61. doi: 10.1001/jamaneurol.2018.3366
- Krasteva MP, Diamantaras AA, Siller T, Mordasini P, Heldner MR. Symptomatic carotid web in a female patient. SAGE Open Med Case Rep. (2020) 8. doi: 10.1177/2050313X20940540
- Sparchez Z. Interventional ultrasound beyond the classical abdominal applications. Are guidelines for other applications urgent needed? *Med Ultrason.* (2015) 17:271–2. doi: 10.11152/mu.2013.2066.173.zsp
- Guang Y, He W, Ning B, Zhang H, Yin C, Zhao M, et al. Deep learningbased carotid plaque vulnerability classification with multicentre contrastenhanced ultrasound video: a comparative diagnostic study. *BMJ Open.* (2021) 11:e047528. doi: 10.1136/bmjopen-2020-047528
- Rafailidis V, Charitanti A, Tegos T, Destanis E, Chryssogonidis I. Contrastenhanced ultrasound of the carotid system: a review of the current literature. *J Ultrasound*. (2017) 20:97–109. doi: 10.1007/s40477-017-0239-4
- 40. Wang Q, Huang Y, Zhang Y, Wang Y, Xie Y, Zhang L, et al. Carotid artery vulnerable plaque model for cerebrovascular events by conventional

ultrasound & contrast-enhanced ultrasound: a preliminary study. Clin Hemorheol Microcirc. (2021). doi: 10.3233/CH-211216

- Shah BN, Chahal NS, Kooner JS, Senior R. Contrast-enhanced ultrasonography vs B-mode ultrasound for visualization of intimamedia thickness and detection of plaques in human carotid arteries. *Echocardiography.* (2017) 34:723–30. doi: 10.1111/ec ho.13513
- Multon S, Denier C, Charbonneau P, Sarov M, Boulate D, Mitilian D, et al. Carotid webs management in symptomatic patients. J Vasc Surg. (2021) 73:1290–7. doi: 10.1016/j.jvs.2020.08.035
- 43. Mathew S, Davidson DD, Tejada J, Martinez M, Kovoor J. Safety and feasibility of carotid revascularization in patients with cerebral embolic strokes associated with carotid webs and histopathology revisited. *Interv Neuroradiol.* (2021) 27:235–40. doi: 10.1177/1591019920 980271
- 44. Haynes J, Raz E, Tanweer O, Shapiro M, Esparza R, Zagzag D, et al. Endarterectomy for symptomatic internal carotid artery web. J Neurosurg. 1–8. doi: 10.3171/2020.5

Conflict of Interest: The authors declare that the research was conducted in the absence of any commercial or financial relationships that could be construed as a potential conflict of interest.

Publisher's Note: All claims expressed in this article are solely those of the authors and do not necessarily represent those of their affiliated organizations, or those of the publisher, the editors and the reviewers. Any product that may be evaluated in this article, or claim that may be made by its manufacturer, is not guaranteed or endorsed by the publisher.

Copyright © 2022 Zhou, Li, Feng, Qu, Tao, Hu, Zhu and Liu. This is an open-access article distributed under the terms of the Creative Commons Attribution License (CC BY). The use, distribution or reproduction in other forums is permitted, provided the original author(s) and the copyright owner(s) are credited and that the original publication in this journal is cited, in accordance with accepted academic practice. No use, distribution or reproduction is permitted which does not comply with these terms.