

Isolated intracranial hypertension associated with COVID-19

Cephalalgia 2020, Vol. 40(13) 1452–1458 © International Headache Society 2020

Article reuse guidelines: sagepub.com/journals-permissions DOI: 10.1177/0333102420965963 journals.sagepub.com/home/cep



Marcus Tulius T Silva^{1,2}, Marco A Lima^{1,3}, Guilherme Torezani⁴, Cristiane N Soares⁵, Claudia Dantas⁶, Carlos Otávio Brandão⁷, Otávio Espíndola¹, Marilda M Siqueira⁸ and Abelardo QC Araujo^{1,9}

Abstract

Background: Headache is a frequent complaint in COVID-19 patients. However, no detailed information on headache characteristics is provided in these reports. Our objective is to describe the characteristics of headache and the cerebrospinal fluid (CSF) profile in COVID-19 patients, highlighting the cases of isolated intracranial hypertension.

Methods: In this cross-sectional study, we selected COVID-19 patients who underwent lumbar puncture due to neurological complaints from April to May 2020. We reviewed clinical, imaging, and laboratory data of patients with refractory headache in the absence of other encephalitic or meningitic features. CSF opening pressures higher than 250 mmH₂O were considered elevated, and from 200 to 250 mmH₂O equivocal.

Results: Fifty-six COVID-19 patients underwent lumbar puncture for different neurological conditions. A new, persistent headache that prompted a CSF analysis was diagnosed in 13 (23.2%). The pain was throbbing, holocranial or bilateral in the majority of patients. All patients had normal CSF analysis and RT-qPCR for SARS-CoV-2 was negative in all samples. Opening pressure $>200 \text{ mmH}_2\text{O}$ was present in 11 patients and, in six of these, $> 250 \text{ mmH}_2\text{O}$. 6/13 patients had complete improvement of the pain, five had partial improvement, and two were left with a daily persistent headache.

Conclusions: In a significant proportion of COVID-19 patients, headache was associated to intracranial hypertension in the absence of meningitic or encephalitic features. Coagulopathy associated with COVID-19 could be an explanation, but further studies including post-mortem analysis of areas of production and CSF absorption (choroid plexuses and arachnoid granulations) are necessary to clarify this issue.

Keywords

COVID-19, SARS-CoV-2, intracranial hypertension, pseudotumor cerebri, headache

Date received: 12 June 2020; revised: 30 July 2020; 8 September 2020; accepted: 23 September 2020

Several neurological manifestations associated with SARS-CoV-2 infection have been described since the beginning of the pandemic. In a cohort of hospitalized severe COVID-19 patients, neurological complaints occurred in 45.5% of infected individuals, varying ⁵Hospital Federal dos Servidores do Estado, Rio de Janeiro, Brazil
⁶Eye Hospital, Niterói, Brazil

⁷Neurolife Laboratory, Rio de Janeiro, Brazil

⁸Laboratory of Respiratory Virus and Measles of the Oswaldo Cruz Institute (IOC), FIOCRUZ, Brazilian Ministry of Health, Brazil ⁹Institute of Neurology, the Federal University of Rio de Janeiro (INDC-UFRJ), Brazil

Corresponding author:

Marcus Tulius T Silva, Laboratory of Clinical Research in Neuroinfections (LAPCLIN-NEURO), Evandro Chagas National Institute of Infectious Diseases (INI), Oswaldo Cruz Foundation (FIOCRUZ), Avenida Brasil, 4365 Manguinhos, Rio de Janeiro 21040-900, Brazil. Email: marcustulius@ini.fiocruz.br

¹Evandro Chagas National Institute of Infectious Diseases (INI), FIOCRUZ, Brazilian Ministry of Health, Brazil

 ²Neurology Department, Niteroi Hospital Complex, Niterói, Brazil
³Neurology Section, Clementino Fraga Filho University Hospital, UFRJ, Rio de Janeiro

⁴Neurology Department, Fluminense Federal University (U.F.F.), Niterói, Brazil

from 1–14 days from the onset of SARS-CoV-2 infection (1). The most relevant were acute cerebrovascular disease in 5.7%, impaired consciousness in 14.8%, and skeletal muscle injury in 19.3%. In that clinical series, headache was observed in 28 out of 214 patients (13.1%).

According to the International Classification of Headache Disorders, headache attributed to systemic viral infection is diagnosed when there is an association between the onset of pain and systemic viral infection in the absence of encephalitic or meningitic features (2). The frequency of headaches in COVID-19 patients ranges from 5–34% according to different clinical series (3–8). However, no detailed information on headache characteristics is presented in these reports. Moreover, these clinical series do not describe cerebrospinal fluid (CSF) characteristics in these patients.

Herein, we describe the characteristics of headache and the CSF profile during SARS-CoV-2 infection in a consecutive series of COVID-19 patients, highlighting the cases associated with isolated intracranial hypertension. One of these cases is presented as an illustrative report.

Methods

From April to May 2020, we retrospectively selected all consecutive inpatients with SARS-CoV2 infection from different centers who underwent lumbar puncture due to different neurological symptoms. We analysed those who presented refractory headaches with or without visual symptoms as the predominant neurological complaints and excluded those who presented any clinical or laboratory evidence for meningitis or meningoencephalitis, such as neck stiffness, altered consciousness, focal neurological signs, or inflammatory characteristics in the CSF analysis. For this study, we considered CSF opening pressures less than 200 mmH₂O to be normal, higher than 250 mmH₂O to be abnormal, and 200 to $250 \text{ mmH}_2\text{O}$ equivocal (9–11). All patients underwent lumbar puncture awake and in lateral decubitus. In all cases, SARS-CoV-2 RNA was detected by RT-qPCR through nasal and oropharyngeal swabs (Biomanguinhos kit (E+P1), FIOCRUZ, Brazil). The Local Ethical Committee at INI/FIOCRUZ approved this study.

Results

Case description

A 26-year old previously healthy, not obese female presented with severe, holocranial throbbing headache with nausea, dizziness, and significant visual blurring on the second day past flu-like symptoms due to SARS-CoV-2 infection. Ophthalmological examination revealed bilateral optic disc oedema. Optical coherence tomography was suggestive of optic disc oedema (Figure 1). No focal deficit, ataxia, or pupil light response abnormalities were found on the neurological examination. Brain and orbital MRI were normal except for discrete white matter lesions in the pons and the cerebral hemispheres suggestive of small vessel disease best observed on T2/FLAIR sequences. Brain venous MRI found no evidence of cerebral venous thrombosis. On the eighth day, she underwent lumbar puncture. CSF analysis revealed an opening pressure of 350 mmH₂O, 2 cells/mm³, 15 mg/dL of protein level, and 58 mg/dL of glucose. RT-PCR for SARS-CoV-2 was negative in the CSF. Due to the pontine lesion, extensive laboratory exams were required to exclude demyelinating disease. CSF oligoclonal bands were not present, and serum anti-NMO (CBA method) was negative. No other causes of intracranial hypertension were found. The patient was treated with acetazolamide 500 mg bid and had partial improvement of symptoms to date.

The clinical and laboratory characteristics of this clinical series are presented in Table 1. In this study, 56 consecutive COVID-19 patients underwent lumbar puncture for different neurological conditions during the SARS-CoV-2 infection, and 13 of these (23.2%) had a new, persistent headache that prompted a CSF analysis. The most frequent complaint in these patients was a throbbing, holocranial, or bilateral intense daily headache. In four patients, there was a previous history of migraine without aura. However, the current headache was different, with more intense and more persistent pain than usual for them. Other relevant neurological complaints in these patients were peripheral facial palsy in one and blurred vision in three, with documented papilledema in two; all other patients had normal fundoscopy.

The opening CSF pressure of one of these patients with papilledema was 210 mmH₂O, below the level required for the diagnosis of pseudotumor cerebri syndrome (PTCS), according to a revised diagnostic criteria (12). All patients had normal cell counts and glucose and protein levels on the CSF analysis. Besides, RT-qPCR for SARS-CoV-2 in CSF was negative in all patients. Median values for cell counts, glucose, and protein were of 1.6/mm³ (1-4/mm³), 55.6 mg/dL (38–71mg/dL), and 29.6 mg/dL (15– 45mg/dL), respectively. CSF opening pressure ranged from 150 to 600 mmH₂O (median of 270 mmH₂O). In 12 patients, the opening pressure was $\geq 200 \text{ mmH}_2\text{O}$ (median of $251 \text{ mmH}_2\text{O}$) and in six of these \geq 250 mmH₂O (median of 355 mmH₂O). No other causes for intracranial hypertension, such as obesity, venous thrombosis, or drugs, were identified in

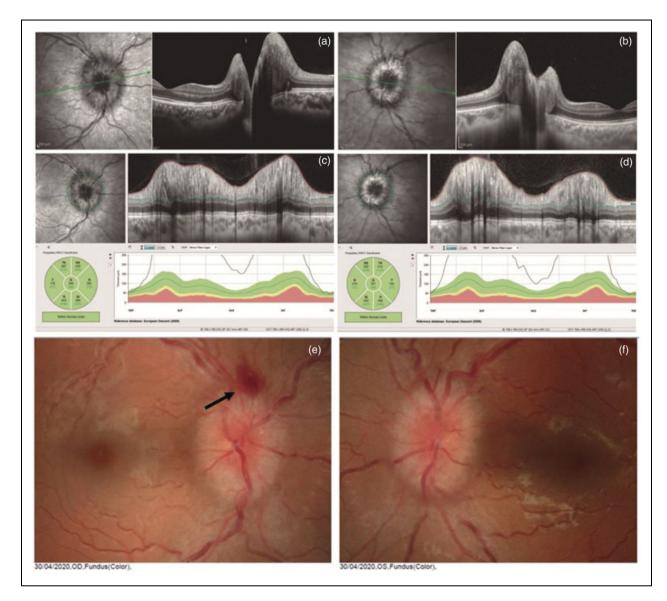

Figure 1. A 26-year-old female presenting bilateral papilledema related to post COVID-19 infection. The optic nerve head OCT B scans show elevation of the optic disc in both eyes ((a) and (b)). The peripapillary OCT circle scans show increased retinal nerve fiber layer thickness in all sectors ((c) and (d)). Retinography ((e) and (f)) showing papilledema and haemorrhage (arrow) in the right eye and papilledema in the left eye. In both eyes, oedema of the optic disc with high elevation is observed.

these patients. All patients were submitted to brain MRI and only in one patient were abnormalities typically seen in intracranial hypertension detected (see Table 1).

To date, nine out of 13 patients were pain-free 8 days after the headache onset on average (3–15 days), and five had a partial recovery, with mild headache (follow-up of 66 days to date).

Other neurological conditions that prompted lumbar puncture were meningoencephalitis/encephalopathy in 35 patients, Guillain-Barré syndrome in four, Miller-Fisher syndrome in two, and acute myelitis in two individuals. Median CSF opening pressure in this group was of $200 \text{ mmH}_2\text{O}$ (150–400).

Discussion

In this clinical series, 13 patients had severe and persistent headache in the course of SARS-CoV-2 infection, which justified an analysis of the CSF. Of note, intracranial hypertension in the absence of meningitis/ encephalitis was seen in 84.6% of patients (11 out of 13) assuming a normal CSF opening pressure of up to 200 mmH₂O. If we consider the cut-off of 250 mmH₂O,

Age/gender	Main COVID symptoms/sigs	Headache onset ¹	Headache characteristics and Nx symptoms/signs	CSF analysis ²	Follow-up
42/M	Anosmia, fever, myalgia	12 days	Intense, daily, throbbing, holocranial Latred 4 days	200/120/2/59/39	Recovered
47/F	Myalgia, anosmia, cough	2 days	Intense, throbbing, frontotemporal bilateral Lasted	220/100/1/58/25	Recovered
42/M	Myalgia, fever, diarrhea	2 days	In days Intense, pressing or tightening, bilateral. Lasted 0 Auro	600/300/1/59/26	Recovered
27/F	Sore throat, cough, anosmia, fever	I day	o uays Orbital, intense, throbbing, blurred vision ³ , bilateral	210/120/2/51/31	Partial recovery. Acetazolamide I 5a/dav
26/F*	Cough, myalgia, fever	2 days	Intense, throbbing, pulsatile tinnitus, vertigo, blurred vision ³ , papilledema, and attention deficit	350/180/2/51/15	Partial recovery. Acetazolamide 3 g/day + Furosemide
34/F	Fever, myalgia	0 day	Intense, daily, throbbing, bilateral frontotemporal, incomoio	150/90/1/56/30	20 mg/day Partial recovery Daily mild headache
34/F	Headache, myalgia	0 day	Intense, throbbing, frontotemporal, insomnia	210/120/2/71/22	Partial recovery
39/F	Headache, Iow backpain, D-dimer 10 000 ng/ml	0 day	Intense, throbbing, holocranial, left facial palsy (3rd	300/100/1/38/31	Recovered
47/F	Headache, anosmia, cough,	0 day	Intense, occipital, throbbing	250/150/1/61/25	Recovered
	fatigue, fever; thorax CT w/50% of ground glass involvement				
45/F	Fever, headache, diarrhea, sweating, anosmia	0 day	Intense, fluctuating, bilateral, non-throbbing headache	200/120/2/59/31	Not recovered; daily fluc- tuating headache.
35/F	Low fever, tiredness, dry cough, anosmia, confusional state,	0 day	Moderate, daily, non-throbbing headache, without other features. ⁴ Lasted 7 days	400/300/2/54/39	although less severe Recovered
68/M	drowsiness Runny nose, asthenia, fever, cough	10 days	Progressively intense, daily, non-throbbing, occipital slowly spreading to the whole skull; dizziness and nausea	200/110/4/43/45	Refractory, intense, daily for 50 days. Slowly improved and to date is
44/F	Myalgia, fever, cough, mild dyspnea	12 days	Intense, daily, holocranial pressure, sometimes throbbing, blurred vision associated with nausea	280/180/1/63/27	recovered Recovered

Table 1 . Clinical and laboratorial characteristics of headache associated with SARS-CoV-2 infection.

¹Headache onset after COVID symptoms/signs.

²Cerebrospinal fluid analysis: Opening pressure mmH₂O/closing pressure mmH₂O/cell count/mm³/glucose level mg/dl/protein level mg/dl. ³Transitory symptom, normal visual acuity test. ⁴Brain MRI unremarkable except for signs of intracranial hypertension (distension of perioptic subarachnoid space and empty sella).

as proposed by the revised criteria for PTCS (12), 46.1% of our patients (six out of 13) still fulfil the criteria for intracranial hypertension.

Interesting, in our series, 10 out of 13 patients were women (Table 1). The prevalence of idiopathic intracranial hypertension is characteristically higher among women, at a rate of 3.3 per 100,000 per year in females aged 15–44 years, corresponding to a female: male ratio of 8:1 (13). We could consider that the same would be expected in cases of intracranial hypertension associated with COVID-19.

Recently, one case of benign intracranial hypertension was published (14). In this case report, a 35-yearold female patient presented headache 2 days before COVID-19 symptoms and signs, rapidly evolving to mental confusion. CSF analysis was normal except for a high opening pressure (400 mmH₂O) and brain MRI disclosed prominent subarachnoid space around optic nerves, vertical tortuosity of the optic nerves, and superior compression of the hypophysis.

The normal value of CSF pressure in an appropriate clinical setting could be a matter of debate, with some arguing that pressures between 200 to 250 mmH₂O are equivocal (15). Because the CSF pressure naturally fluctuates, intracranial pressure monitoring at another time may be necessary to establish the diagnosis with certainty. Patients with a transient or intermittent elevation of the CSF pressure below the threshold required to produce oedema at the optic nerve head are described. This could justify the absence of ophthalmological symptoms and signs (16). Furthermore, a classic example of acute neurological disease with elevated intracranial hypertension and the absence of papilledema in a significant proportion of cases is subarachnoid haemorrhage. In addition, patients with headache and elevated opening pressure on lumbar puncture but no papilledema have been described (17–21).

Only two of our patients had a documented papilledema. Although fundus was examined as part of neurological examination in all patients, not all enrolled patients were formally evaluated by an ophthalmologist, which is a limitation of our study. Optic fundi examination is part of neurological examination and of utmost importance in recognition of raised intracranial pressure. However, the protective additional measures such as face shield and close contact with patients during the exam impose additional difficulties to physicians evaluating COVID-19 patients with headache.

Importantly, patients without papilledema are at lower risk of vision loss compared to typical patients with intracranial hypertension with papilledema (12,17,22). Ophthalmologic evaluation is advised to confirm the presence of papilledema and to evaluate those patients with questionable or subtle papilledema (23). Intracranial hypertension has been associated with diverse conditions such as obesity, autoimmune diseases, use of certain medications, vitamin deficiencies, vitamin excesses, bacterial infections, and viral infections such as HIV, measles, varicella, herpes virus, and hepatitis A virus (24–26).

The real pathogenesis of intracranial hypertension in the absence of an occupying mass lesion is a matter of debate. The main hypotheses indicate that it can be caused by increased abdominal and/or intracranial venous pressure, venous outflow abnormalities, alterations in absorption or production of CSF, low-grade inflammation, intracranial vascular clotting, or cerebral edema (15).

Recently, it has been described that SARS-CoV-2 infection can be associated with coagulation dysfunction, predisposing infected individuals to venous thromboembolism in several ways (27). Pathogenic mechanisms, including endothelial dysfunction with increased levels of von Willebrand factor, systemic inflammation with Toll-like receptor activation, and a procoagulatory state via tissue factor pathway activation, are involved (28). Intracranial venous thrombosis has been implicated as a cause for intracranial hypertension secondary to CSF outflow obstruction (29). Thus, we could speculate that venous congestion could be precipitated during a hypercoagulable state caused by SARS-CoV-2 infection.

Although our cases presented normal brain MRI, with magnetic resonance venography indicating normal venous sinuses, a possible hyperviscosity mechanism caused by SARS-CoV-2 would increase the venous pressure without actual venous sinus thrombosis. Thus, a low-grade inflammation determined by SARS-CoV-2 infection in conjunction with this hyperviscosity and hypercoagulable state could result in intracranial hypertension in some infected individuals. Indeed, in a recent study by Duarte-Neto et al., evidence of brain small vessel disease was observed in 30% of autopsies from COVID-19 patients (30). Further pathological studies are necessary to confirm this hypothesis.

A practical issue is that headaches secondary to intracranial hypertension occurred in a significant proportion of our patients, highlighting the importance of prompt recognition. Optic fundi examination is part of the neurological examination and of utmost importance in recognition of raised intracranial pressure. However, the additional protective measures such as the use of a face shield and the close contact with patients during this exam impose additional difficulties to physicians evaluating COVID-19 patients with headache. Additionally, an optic disc photo is an option as a diagnostic tool, but is only available in eye departments. In our series, neurological complaints other than headache were peripheral facial palsy in one and cognition symptoms in two individuals, who reported poor concentration and inattention affecting some activities of daily living. Patients with intracranial hypertension do not usually have cognitive deficits. However, one study showed deficits in reaction time and processing speed that persisted on retesting at 3 months despite improvement in measured ICP and headache (31). Regarding peripheral facial palsy, it is infrequently reported in idiopathic intracranial hypertension (32,33). In addition, the involvement of the facial nerve has been associated with SARS-CoV-2 infection, but generally in the context of Guillain-Barré syndrome (34,35).

Conclusion

Headache is one of the frequent neurological symptoms associated with COVID-19. According to the present study, in the absence of evidence of meningitis or cerebrovascular disease, headache can be severe, persistent, and associated to intracranial hypertension in a significant proportion of cases. The recently described coagulopathy associated with COVID-19 could be an explanation for such cases that could be due to the induction of a hyperviscosity state, leading to less absorption of CSF. Necropsy studies examining areas of production and CSF absorption; that is, choroid plexuses and arachnoid granulations, may help to clarify this issue.

Clinical implications

What are the characteristics of headache in COVID-19 patients? What is the cerebrospinal fluid (CSF) profile of these individuals? In this cross-sectional study, 13 out of 56 COVID-19 patients submitted to CSF analysis had severe, persistent headache. In 11 patients, the opening pressure was above $200 \text{ mmH}_2\text{O}$ and in 6 of these, above $250 \text{ mmH}_2\text{O}$. RT-qPCR for SARS-CoV-2 was negative in all samples. Headache can be attributed to isolated intracranial hypertension in the absence of meningitic or encephalitic features in a significant number of COVID-19 patients.

Declaration of conflicting interests

The authors declared no potential conflicts of interest with respect to the research, authorship, and/or publication of this article.

Funding

The authors disclosed receipt of the following financial support for the research, authorship, and/or publication of this article: This study was supported by Fundação Oswaldo Cruz, Minister of Health, Brazilian Government.

ORCID iD

Marcus Tulius T Silva D https://orcid.org/0000-0003-4479-4132

References

- Mao L, Jin H, Wang M, et al. Neurologic manifestations of hospitalized patients with coronavirus disease 2019 in Wuhan, China. *JAMA Neurol.* 2020; 77: 683–690.
- 2. Headache Classification Committee of the International Headache Society (IHS). The International Classification of Headache Disorders, 3rd edition. *Cephalalgia* 2018; 38: 1–211.
- Guan W-J, Ni Z-Y, Hu Y, et al. Clinical characteristics of coronavirus disease 2019 in China. N Engl J Med. 2020; 382: 1708–1720.

- Chen N, Zhou M, Dong X, et al. Epidemiological and clinical characteristics of 99 cases of 2019 novel coronavirus pneumonia in Wuhan, China: A descriptive study. *Lancet* 2020; 395: 507–513.
- 5. Shi H, Han X, Jiang N, et al. Radiological findings from 81 patients with COVID-19 pneumonia in Wuhan, China: A descriptive study. *Lancet Infect Dis* 2020; 20: 425–434.
- Huang C, Wang Y, Li X, et al. Clinical features of patients infected with 2019 novel coronavirus in Wuhan, China. *Lancet* 2020; 395: 497–506.
- Yang X, Yu Y, Xu J, et al. Clinical course and outcomes of critically ill patients with SARS-CoV-2 pneumonia in Wuhan, China: A single-centered, retrospective, observational study. *Lancet Respir Med* 2020; 8: 475–481.
- Xu X-W, Wu X-X, Jiang X-G, et al. Clinical findings in a group of patients infected with the 2019 novel coronavirus (SARS-Cov-2) outside of Wuhan, China: Retrospective case series. *BMJ* 2020; 368: m606.
- Friedman DI and Jacobson DM. Diagnostic criteria for idiopathic intracranial hypertension. *Neurology* 2002; 59: 1492–1495.
- Corbett JJ and Mehta MP. Cerebrospinal fluid pressure in normal obese subjects and patients with pseudotumor cerebri. *Neurology* 1983; 33: 1386–1388.
- 11. Friedman DI. Papilledema and pseudotumor cerebri. Ophthalmol Clin North Am 2001; 14: 129–147, ix.
- Friedman DI, Liu GT and Digre KB. Revised diagnostic criteria for the pseudotumor cerebri syndrome in adults and children. *Neurology* 2013; 81: 1159–1165.

- Radhakrishnan K, Ahlskog JE, Cross SA, et al. Idiopathic intracranial hypertension (pseudotumor cerebri). Descriptive epidemiology in Rochester, Minn, 1976 to 1990. Arch Neurol 1993; 50: 78–80.
- Noro F, Cardoso F de M and Marchiori E. COVID-19 and benign intracranial hypertension: A case report. *Rev Soc Bras Med Trop* 2020; 53: e20200325.
- Digre KB and Corbett JJ. Idiopathic intracranial hypertension (pseudotumor cerebri): A reappraisal. *Neurologist* 2001; 7: 2–67.
- Spence JD, Amacher AL and Willis NR. Benign intracranial hypertension without papilledema: Role of 24hour cerebrospinal fluid pressure monitoring in diagnosis and management. *Neurosurgery* 1980; 7: 326–336.
- Mathew NT, Ravishankar K and Sanin LC. Coexistence of migraine and idiopathic intracranial hypertension without papilledema. *Neurology* 1996; 46: 1226–1230.
- Wang SJ, Silberstein SD, Patterson S, et al. Idiopathic intracranial hypertension without papilledema: A casecontrol study in a headache center. *Neurology* 1998; 51: 245–249.
- 19. Quattrone A, Bono F, Fera F, et al. Isolated unilateral abducens palsy in idiopathic intracranial hypertension without papilledema. *Eur J Neurol* 2006; 13: 670–671.
- Marcelis J and Silberstein SD. Idiopathic intracranial hypertension without papilledema. *Arch Neurol* 1991; 48: 392–399.
- Vieira DSS, Masruha MR, Gonçalves AL, et al. Idiopathic intracranial hypertension with and without papilloedema in a consecutive series of patients with chronic migraine. *Cephalalgia* 2008; 28: 609–613.
- Soler D, Cox T, Bullock P, et al. Diagnosis and management of benign intracranial hypertension. *Arch Dis Child* 1998; 78: 89–94.
- Krishnakumar D, Pickard JD, Czosnyka Z, et al. Idiopathic intracranial hypertension in childhood: Pitfalls in diagnosis. *Dev Med Child Neurol* 2014; 56: 749–755.
- Prevett MC and Plant GT. Intracranial hypertension and HIV associated meningoradiculitis. J Neurol Neurosurg Psychiatry 1997; 62: 407–409.

- Ravid S, Shachor-Meyouhas Y, Shahar E, et al. Viralinduced intracranial hypertension mimicking pseudotumor cerebri. *Pediatr Neurol* 2013; 49: 191–194.
- Gilad O, Shefer-Averbuch N and Garty BZ. Primary varicella infection presenting with headache and elevated intracranial pressure. J Child Neurol 2015; 30: 793–795.
- Gris J-C, Perez-Martin A, Quéré I, et al. COVID-19 associated coagulopathy: The crowning glory of thromboinflammation concept. *Anaesth Crit Care Pain Med* 2020; 39: 381–382.
- Wichmann D, Sperhake J-P, Lütgehetmann M, et al. Autopsy findings and venous thromboembolism in patients with COVID-19. *Ann Intern Med* 2020; 173: 268–277.
- Tamer SK, Tamer U and Warey P. Infantile pseudotumor cerebri related to viral illness. *Indian J Pediatr* 1996; 63: 645–649.
- Dolhnikoff M, Duarte-Neto AN, de Almeida Monteiro RA, et al. Pathological evidence of pulmonary thrombotic phenomena in severe COVID-19. *J Thromb Haemost* 2020; 18: 1517–1519.
- Yri HM, Fagerlund B, Forchhammer HB, et al. Cognitive function in idiopathic intracranial hypertension: A prospective case-control study. *BMJ Open* 2014; 4: e004376.
- Capobianco DJ, Brazis PW and Cheshire WP. Idiopathic intracranial hypertension and seventh nerve palsy. *Headache* 1997; 37: 286–288.
- Selky AK, Dobyns WB and Yee RD. Idiopathic intracranial hypertension and facial diplegia. *Neurology* 1994; 44: 357.
- Juliao Caamaño DS and Alonso Beato R. Facial diplegia, a possible atypical variant of Guillain-Barré Syndrome as a rare neurological complication of SARS-CoV-2. J Clin Neurosci 2020; 77: 230–232.
- Ottaviani D, Boso F, Tranquillini E, et al. Early Guillain-Barré syndrome in coronavirus disease 2019 (COVID-19): A case report from an Italian COVID-hospital. *Neurol Sci* 2020; 41: 1351–1354.