

Traumatic corneal flap displacement after laser in situ keratomileusis (LASIK)

Tsung-Han Tsai¹
Kai-Ling Peng¹
Chien-Jen Lin²

¹Department of Ophthalmology,
²Department of Radiology, Chi Mei
Medical Center, Tainan, Taiwan

Background: Laser in situ keratomileusis (LASIK) is the most common and popular procedure performed for the correction of refractive errors in the last two decades. We report a case of traumatic flap displacement with flap folding which occurred 3 years after LASIK was performed. Previous literature suggests that vision prognosis would be closely related to proper and prompt management of traumatic flap displacement with flap folding 3 years after LASIK.

Case presentation: A 23-year-old female presented to our hospital who had undergone uneventful LASIK in both eyes 3 years prior. Unfortunately, she had suffered a blunt trauma in her right eye in a car accident. A late onset of corneal flap displacement was found with upper and lower portion of the flap being folded inside the corneal bed. Surgical intervention for debridement with subsequent reposition of corneal flap was performed as soon as possible in the operating room. A bandage contact lens was placed, and topical antibiotic and corticosteroids were given postoperatively. Two days after the operation, the displaced corneal flap was found to be well attached smoothly on the corneal bed without folds. The best-corrected visual acuity was 6/6 with refraction of -0.75 D to 1.0 D $\times 175^\circ$ in her right eye 1 month later.

Literature review: We reviewed a total of 19 published cases of late-onset traumatic flap dislocations or displacements after LASIK with complete data from 2000 to 2014.

Conclusion: Traumatic displacement of corneal flaps after LASIK may occur after blunt injury with specific direction of force to the flap margin, especially tangential one. According to the previous literature, late-onset traumatic flap displacement may happen at any time after LASIK and be caused by various types of injuries. Fortunately, good visual function could mostly be restored with immediate and proper management.

Keywords: traumatic flap displacement, laser in situ keratomileusis, LASIK, corneal flap, reposition, debridement

Introduction

Traumatic flap displacement, which is known as one of the complications of LASIK, may occur in the early or late postoperative period. The procedures of LASIK, used worldwide to correct a wide range of refractive errors, include creating a corneal flap, lifting it, ablating the stromal bed by excimer laser and repositioning the corneal flap at the end. However, the wound healing between corneal flap and stromal bed should be diminished to maintain corneal transparency, which leads to weak flap adhesion. Lamellar wound healing is confined to the flap margin without suture to avoid astigmatism.¹ Since central wound healing does not increase over time, risks of flap displacement or dislocation could be expected after face trauma.

Postoperative flap dislocation happens within the first 24 hours after surgery in approximately 1%–2% of patients, mostly due to eye-rubbing or eyelid motion such

Correspondence: Kai-Ling Peng
Department of Ophthalmology, Chi Mei
Medical Center, Number 901 Zhonghua
Road, Yongkang, Tainan 710, Taiwan
Tel +886 6 281 2811 (Extension 57247)
Email caropkl65@gmail.com

submit your manuscript | www.dovepress.com

Dovepress    

<http://dx.doi.org/10.2147/IMCRJ.S128637>

International Medical Case Reports Journal 2017:10 143–148

143



© 2017 Tsai et al. This work is published and licensed by Dove Medical Press Limited. The full terms of this license are available at <https://www.dovepress.com/terms.php> and incorporate the Creative Commons Attribution – Non Commercial (unported, v3.0) License (<http://creativecommons.org/licenses/by-nc/3.0/>). By accessing the work you hereby accept the Terms. Non-commercial uses of the work are permitted without any further permission from Dove Medical Press Limited, provided the work is properly attributed. For permission for commercial use of this work, please see paragraphs 4.2 and 5 of our Terms (<https://www.dovepress.com/terms.php>).

as squeezing or blinking.^{2,3} In comparison to the early-onset flap dislocation, late traumatic flap dislocation arises more than 1 week after the surgery. The increasing incidence of late traumatic flap dislocation in recent years may be related to the popularity that LASIK has gained in the last two decades, which is performed by using either microkeratome or femtosecond laser.

Here, we report a case of traumatic flap displacement after a severe car accident, in a patient who had LASIK performed 3 years prior using microkeratome. The visual outcome after appropriate surgical management was excellent. We also reviewed all previous literature published on Medline about late-onset flap dislocation and displacement after previous LASIK that required surgical reposition.

Case presentation

A 23-year-old female presented to our hospital who had undergone uneventful LASIK in both eyes 3 years prior. The patient had suffered a blunt trauma in her right eye in a severe car accident. Multiple and irregular lacerations with active bleeding in the right upper eyelid were noted in the emergency room. Our ophthalmologist was consulted for blurred vision in her right eye. Direct ophthalmoscope revealed a late-onset corneal flap displacement with the flap being folded in the superior and inferior portion. In addition, the bare stroma was exposed. The connection between the nasal hinge of the corneal flap and the cornea was still intact (Figure 1).

Surgical intervention was performed 12 hours after injury. Under an operating microscope, surface debris was thoroughly scraped by a sterile surgical sponge with continuous irrigation of BSS. The margin of the corneal flap which was still in situ was then demarcated, followed by dissection of the central portion from the stromal bed. Finally, the whole corneal flap was

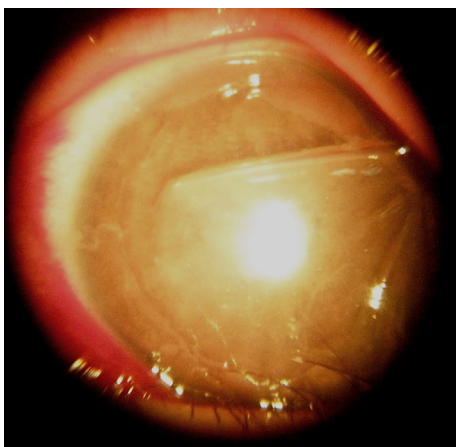

Figure 1 A late-onset corneal flap displacement with superior and inferior portion of flap being folded is shown. Bare stroma is exposed and intact nasal hinge is visible under surgical microscope.

refloated by a LASIK spatula. To expose the whole stromal bed, the corneal flap was lifted and reflected. Meanwhile, the superior and inferior folds of corneal flap were unfolded and flattened using a sterile surgical sponge, followed by vigorous irrigation with BSS at the end. In addition, the epithelial cells and remnants adherent to the underside of the corneal flap and stromal bed were carefully removed. The corneal flap was repositioned and stretched using surgical sponges in order to avoid folds and wrinkles. At last, a bandage soft contact lens was placed on the cornea for protection (Figure 2).

Topical antibiotic (0.3% ciprofloxacin) and corticosteroids (1.0% prednisolone acetate) were given postoperatively. Two days after the operation, the displaced corneal flap was found to be well attached smoothly on the stromal bed without folds and wrinkles. The bandage contact lens was removed 7 days after the operation. The best-corrected visual acuity was 6/6 with refraction of $-0.75-1.0 \times 175^\circ$ in her right eye at 1 month. Four months later, the uncorrected vision of her right eye was 6/6 with residual refraction of $+0.25-0.25D \times 175^\circ$. The corneal flap was clear and smooth in situ without epithelial ingrowth (Figure 3).

Informed consent was obtained from the patient for publication of this case report and accompanying images. The ethics committee of did not require written informed consent be obtained from the patient because

Literature review

LASIK remains the most common and popular procedure for the correction of the refractive errors. It has been increasingly used worldwide for nearly 20 years since it was approved by the US Food and Drug Administration in 1998. A new technique using femtosecond laser instead of microkeratome to make

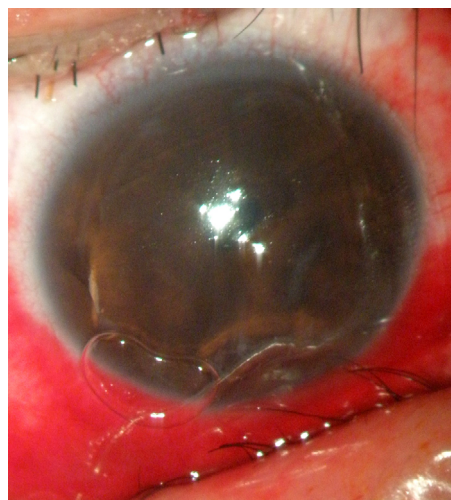

Figure 2 After reposition of the corneal flap a bandage soft contact lens is placed on the cornea for protection under surgical microscope.

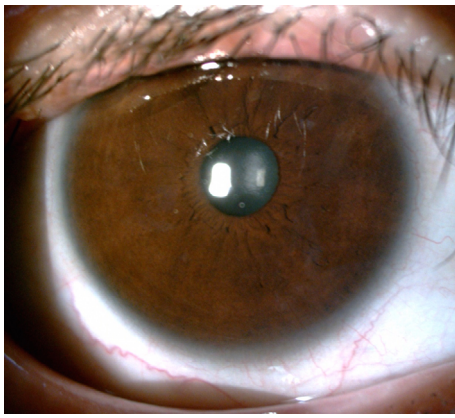

Figure 3 Four months after surgery, the corneal flap is clear and smooth in situ without epithelial ingrowth.

corneal flap has also been developed. Although less wound healing between corneal flap and stromal bed enhances corneal interface transparency, lifetime flap adhesion weakness could lead to increased risk of late traumatic flap complications. Due to our interest in the prevalence of traumatic flap displacement after LASIK, we reviewed several reports published in the previous ophthalmic literature with complete data from 2000 to 2014 on cases of late-onset traumatic flap dislocations or displacements after LASIK (Table 1).⁴⁻¹⁵ We reviewed a total of 19 cases of patients with an average age of 35 years, of whom 52.6% were male. Regarding the causes of injury, over 26% of injuries were due to sport-related activities, followed by work-related accidents (15.7%), animal injuries (10.5%) and failure of airbags during car accidents (10.5%). Regarding the mechanisms of trauma, the cases of blunt trauma were more common than those of sharp trauma (Table 2).

The interval between LASIK and injury episode varied from 10 days to over 14 years, while the vision after trauma varied from counting finger to 20/20. Of all these 19 cases, patients with OTS Grade 2 accounted for 54.55% (Table 3).¹⁶ The interim between injury and surgical intervention was a maximum of 2 days. Although the uncorrected vision at last visit was generally excellent with an average of 20/25, the patients who experienced car accidents had a relatively poor average final vision of 15/20. The vision prognosis of sharp injury was worse than that of blunt trauma with statistical significance (Table 2). Besides, patients with other eye injuries such as hyphema or eyelid laceration accounted for 15.7% of all 19 cases, and had ended up with a poorer average final vision of 20/30. Furthermore, 31.6% of patients had developed complications even after surgical interventions, though they had an average final vision of 20/25 in the last visit. Among them, only 15.7% had undergone further treatment and ended up with an average final vision of 20/25. Of

all 19 cases, 94.74% of patients had ended up with an OTS Grade 1 after proper treatment (Table 3).

As for the flap condition after trauma (Table 4), flap dislocation was revealed in 73.7% of cases, which was similar to the finding of 71.1% in Xiao et al study which analyzed all the cases in the People's Republic of China.¹⁷ In our review, all the cases with corneal flap dislocation had received flap replacement (Table 5), while only 55.6% of cases in Xiao et al study had undergone the same treatment. Lack of ophthalmic doctors skilled in refractive surgery could be one possible factor.¹⁷ During flap replacement surgery, epithelial scraping had been performed to avoid epithelial ingrowth or residual debris in 63.2% of patients, which led to dissemination of lamellar keratitis at last. At the end of the surgery, up to 73.7% of patients were covered with bandage contact lens to make the folded flaps more flat and then smoothly settle on the stromal beds and remain in situ (Table 5).

Discussion

After LASIK surgery, the whole processes and exact mechanisms of wound healing at the interface of corneal flap–stromal bed and around the free margins of corneal flap remain unclear. Less and delayed wound healing at the stromal interface is believed to keep cornea transparent, leading to weaker adhesion in the central part compared to the surrounding epithelial rim margin, which was confirmed by the surgical experience during retreatment of LASIK. Schmack et al found that the wound margin of LASIK flap heals by producing peripheral hypercellular fibrotic stromal scar, which is about 28.1% as strong as normal corneal stroma. In contrast, the central and paracentral hypocellular primitive stromal scar is only 2.4% as strong as normal corneal stroma, which means it is 10 times weaker than peripheral margin scar.¹⁸ Kato et al studied corneal wound healing in an animal model. Their work on immunohistochemical staining and electron microscopy following LASIK showed that up to 9 months after the procedure, wound healing continued to be disorganized and delayed at the interface region.¹⁹

The corneal flaps have free margins about more than 270° without any sutures and anchors except the hinge area, which is attached to the corneal flap smaller than 90°. Any shearing forces, which are tangential to the corneal flap regardless of mechanism and direction, may induce breaking of not only the loose adhesion between corneal flap and stromal bed but also the connection between the free margins and peripheral cornea. These tangential shearing forces may drag the corneal flap away from the corresponding stromal bed and peripheral cornea, leading to the dislocation/stria/split. According to the appearance of corneal flap folding and

Table 1 Summary of previous literature reporting late flap dislocations or displacements after LASIK

Case number	Reference	Age/gender	Mechanism of injury	Injury time after LASIK	VA after trauma	Flap condition after trauma
1	Sinha et al ⁴	26/F	Wooden splinter	4 years	20/60	Dislocation, infolding, macrostriae, epithelial ingrowth
2	Esteban et al ⁵	29/M	Screwdriver	10 years	Nil	Dislocation, inverted corneal flap tear
3	Khoueir et al ⁶	Nil	Recreational activities	10 years	Nil	Dislocated
4	Holt et al ⁷	59/NR	Blunt trauma	14 years	Nil	Dislocation, epithelial ingrowth, significant macrostriae
5	Tai et al ⁸	34/M	Struck with a basketball	1 years	Nil	Nil
6	Tai et al ⁸	27/M	“Finger-flick” in sporting	1 year	CF	Total dislocated, corneal flap, 100% exposed bed
7	Tumbocon et al ⁹	25/M	Struck by a dog’s paw	26 months	20/25	Dislocation, flap folding and striae
8	Tumbocon et al ⁹	35/M	Struck a rock	7 months	CF at 1 m	Dislocation
9	Aldave et al ¹⁰	29/M	Struck with a finger while playing basketball	18 months	20/200	Dislocation, exposed stromal bed
10	Sridhar et al ¹¹	35/F	Self removal with SCL	10 days	20/70	Loss of the flap
11	Lombardo and Katz ¹²	43/F	Asymptomatic	4 months	20/60	Dislocation, flap wrinkled
12	Iskander et al ¹³	51/F	Pecan falling from a tree	3 months	20/70	Flap folding
13	Iskander et al ¹³	32/M	Hit with a cable	3 months	Nil	Dislocation, microfolds, gutter
14	Iskander et al ¹³	20/F	Airbag deployed	38 months	20/20	Dislocation, flap wrinkling
15	Melki et al ¹⁴	28/M	Basketball	10 days	Nil	Dislocation, flap tear, flap folding
16	Melki et al ¹⁴	21/M	Finger	24 days	Nil	Dislocation, flap folding, epithelial ingrowth
17	Melki et al ¹⁴	61/F	Dog’s paw	6 weeks	Nil	Dislocation, exposed stromal bed
18	Melki et al ¹⁴	38/M	Snowball	2 months	20/60	Dislocation, edema, exposed stromal bed
19	Lemley et al ¹⁵	37/F	Airbag deployment	17 months	Nil	Corneal abrasions, dislocation

Notes: (–) indicates no second surgery; (+) indicates yes.

Abbreviations: CF, counting fingers; LASIK, laser in situ keratomileusis; NR, not reported; SCL, soft contact lens; VA, visual acuity; UCVA, uncorrected visual acuity.

Table 2 Vision prognosis and average age according to mechanisms of injury

	Sharp trauma	Blunt trauma	P value
Percentage of different mechanisms of injures	31.58	52.63	
Average age (years)	31.50	35.70	0.5676
Log _{UCVA}	–0.0162	–0.0954	0.0495

Abbreviation: UCVA, uncorrected visual acuity.

stria, the direction of shearing forces could be speculated. The pictures of the corneal flap dislocation in our patient showed a larger upper portion of the corneal flap compared to the lower portion. Furthermore, there was a part of the upper portion cornea folding between the stromal bed and cornea itself. Besides, the patient had multiple lacerations over upper eyelids. These are all hints that the strong shearing forces came from up to down. Femtosecond laser-assisted

Table 3 Percentage of vision after trauma and after treatment according to OTS

	After LASIK and trauma (%)	After treatment (%)
OTS Grade 1	18.18	94.74
OTS Grade 2	54.55	5.26
OTS Grade 3	27.27	0.00

Note: Grade 1: ≥20/40; Grade 2: 20/200–20/50; and Grade 3: 1/200–19/200.

Abbreviations: OTS, ocular trauma score, LASIK, laser in situ keratomileusis.

Table 4 Percentage of cases with respect to corneal flap conditions after trauma

Flap condition	Case (%)
Flap dislocation (with or without striae or fold)	73.7
Flap folds or striae without flap dislocation	15.8
Isolated severe flap edema	10.5
Isolated epithelial ingrowth	15.8
Loss of flap	5.3
Flap tear with or without part loss	10.5

Table 1 (Continued)

Other eye injuries	Time of intervention	Intervention	Complication after intervention	Time of full recovery	UCVA of last visit	Enhancement
Nil	Nil	Reposition, debridement	Nil	12 days	20/20	(-)
Nil	Nil	Reposition, soft contact lens	Epithelial ingrowth	Nil	Nil	(-)
Nil	Nil	Nil	Nil	Nil	20/20	(-)
Nil	Nil	Reposition, debridement	Nil	35 days	20/30	(-)
Nil	Nil	Reposition, debridement, soft contact lens, antibiotics, steroid	Nil	Nil	20/20	(-)
Nil	Nil	Reposition, debridement, soft contact lens, antibiotics, steroid	Nil	Nil	20/20	(-)
Nil	4 hours	Reposition, debridement, soft contact lens	Grade I diffuse lamellar keratitis	5 days	20/20	(+) 3 months
Lid laceration, periorbital edema, orbital floor fracture	2 days	Reposition	Striae crossing the visual axis	17 days	20/40	(-)
Nil	1 hour	Reposition, soft contact lens	Epithelial ingrowth	1 day	20/25	(+) 4 months
Nil	Immediately	Soft contact lens	Nil	10 days	20/70	(-)
Nil	Immediately	Reposition, soft contact lens	Nil	20 days	20/25	(+) 4 months
I+ anterior chamber cells	48 hours	Reposition, debridement	Epithelial ingrowth	1 week	20/20	(-)
Nil	Few hours	Reposition, debridement	Minimal fibrosis	Nil	20/20	(-)
Nil	Immediately	Reposition	Nil	Nil	20/20	(-)
Nil	<6 hours	Reposition, soft contact lens, topical antibiotics, steroids	Nil	2 months	20/30	(-)
Nil	12 hours	Reposition, debridement, soft contact lens, topical antibiotics, steroids	Nil	1 week	20/20	(-)
Nil	<6 hours	Reposition, debridement, soft contact lens, topical antibiotics, steroid	Nil	5 weeks	20/21	(-)
Nil	<6 hours	Reposition, debridement, soft contact lens, topical antibiotics, steroid	Nil	2 weeks	20/20	(-)
Hyphema	Immediately	Reposition	Epithelial ingrowth	8 months	20/40	(-)

Table 5 Percentage of cases which received treatments after trauma

Treatment	Case (%)
Flap replacement	100.0
Epithelial scrape	63.2
Isolated eye drops	36.8
Conjunctival laceration suture	5.3
Bandage contact lens	73.7
Epithelial removal	5.3

LASIK also involves a corneal flap, which may have risks of late-onset traumatic flap dislocation if the force causing blunt trauma comes from a proper angle. However, there are no available studies comparing the late complications of these two different methods of LASIK. Contrary to the LASIK, SMILE, the newest refractive surgery, involves

smaller degrees of free margins and cap incision despite the same interface between the corneal cap and stromal beds. We deduced that even shearing forces can cause breaking of the loose adhesion between corneal cap and stromal bed, and the counterforce of cornea with non-free margin could resist the force, therefore preventing the corneal cap from moving. However, further studies and mechanical models are required to prove that SMILE might cause less complication after trauma.

Because the corneal flaps never heal after LASIK, eye protection should be used before participating in dangerous sports such as basketball and also in work such as gardening. Once traumatic accidents occur, careful and detailed examinations should be undertaken under slit lamp as soon as possible. If dislocation/stria/split of corneal flaps is identified

during emergent conditions, corneal flap reposition should be considered immediately. Thorough irrigation and scraping off the debris by sponges between corneal flaps and stromal beds should not be ignored. Soft bandage contact lens should be placed at the end of surgeries. Previous experiences suggest that the vision prognosis would be good if proper managements and treatments are followed.

Abbreviations

BSS, balanced salt solution; LASIK, laser in situ keratomileusis; OTS, ocular trauma score; SMILE, Small Incision Lenticule Extraction.

Disclosure

The authors report no conflicts of interest in this work.

References

1. Ursea R, Feng MT. Traumatic flap striae 6 years after LASIK: case report and literature review. *J Refract Surg*. 2010;26(11):899–905.
2. Lin RT, Maloney RK. Flap complications associated with lamellar refractive surgery. *Am J Ophthalmol*. 1999;127(2):129–136.
3. Stulting RD, Carr JD, Thompson KP, Waring GO 3rd, Wiley WM, Walker JG. Complications of laser in situ keratomileusis for the correction of myopia. *Ophthalmology*. 1999;106(1):13–20.
4. Sinha R, Shekhar H, Tinwala S, Gangar A, Titiyal JS. Late post-traumatic flap dislocation and macrostriae after laser in situ keratomileusis. *Oman J Ophthalmol*. 2014;7(1):25–27.
5. Esteban O, Rodriguez NA, Ascaso FJ, Solanas S. Role of SD-OCT in the diagnosis and management of a late-onset corneal LASIK flap tear secondary to screwdriver trauma. *Acta Ophthalmologica*. 2014;92(s253).
6. Khoeir Z, Haddad NM, Saad A, Chelala E, Warrak E. Traumatic flap dislocation 10 years after LASIK. Case report and literature review. *J Fr Ophthalmol*. 2013;36(1):82–86.
7. Holt DG, Sikder S, Mifflin MD. Surgical management of traumatic LASIK flap dislocation with macrostriae and epithelial ingrowth 14 years postoperatively. *J Cataract Refract Surg*. 2012;38(2):357–361.
8. Tai MC, Chen CH, Chang CJ. Late traumatic dislocation of LASIK corneal flaps. *J Med Sci*. 2003;23(3):165–166.
9. Tumbocon JA, Paul R, Slomovic A, Rootman DS. Late traumatic displacement of laser in situ keratomileusis flaps. *Cornea*. 2003;22(1):66–69.
10. Aldave AJ, Hollander DA, Abbott RL. Late-onset traumatic flap dislocation and diffuse lamellar inflammation after laser in situ keratomileusis. *Cornea*. 2002;21(6):604–607.
11. Sridhar MS, Rapuano CJ, Cohen EJ. Accidental self-removal of a flap—a rare complication of laser in situ keratomileusis surgery. *Am J Ophthalmol*. 2001;132(5):780–782.
12. Lombardo AJ, Katz HR. Late partial dislocation of a laser in situ keratomileusis flap. *J Cataract Refract Surg*. 2001;27(7):1108–1110.
13. Iskander NG, Peters NT, Anderson Penno E, Gimbel HV. Late traumatic flap dislocation after laser in situ keratomileusis. *J Cataract Refract Surg*. 2001;27(7):1111–1114.
14. Melki SA, Talamo JH, Demetriades AM, et al. Late traumatic dislocation of laser in situ keratomileusis corneal flaps. *Ophthalmology*. 2000;107(12):2136–2139.
15. Lemley HL, Chodosh J, Wolf TC, Bogie CP, Hawkins TC. Partial dislocation of laser in situ keratomileusis flap by air bag injury. *J Refract Surg*. 2000;16(3):373–374.
16. Kuhn F, Maisiak R, Mann L, Mester V, Morris R, Witherspoon CD. The Ocular Trauma Score (OTS). *Ophthalmol Clin North Am*. 2002;15(2):163–165, vi.
17. Xiao J, Jiang C, Zhang M, Jiang H, Li S, Zhang Y. When case report became case series: 45 cases of late traumatic flap complications after laser-assisted in situ keratomileusis and review of Chinese literature. *Br J Ophthalmol*. 2014;98(9):1282–1286.
18. Schmack I, Dawson DG, McCarey BE, Waring GO 3rd, Grossniklaus HE, Edelhauser HF. Cohesive tensile strength of human LASIK wounds with histologic, ultrastructural, and clinical correlations. *J Refract Surg*. 2005;21(5):433–445.
19. Kato T, Nakayasu K, Hosoda Y, Watanabe Y, Kanai A. Corneal wound healing following laser in situ keratomileusis (LASIK): a histopathologic study in rabbits. *Br J Ophthalmol*. 1999;83(11):1302–1305.

International Medical Case Reports Journal

Publish your work in this journal

The International Medical Case Reports Journal is an international, peer-reviewed open-access journal publishing original case reports from all medical specialties. Previously unpublished medical posters are also accepted relating to any area of clinical or preclinical science. Submissions should not normally exceed 2,000 words or

4 published pages including figures, diagrams and references. The manuscript management system is completely online and includes a very quick and fair peer-review system, which is all easy to use. Visit <http://www.dovepress.com/testimonials.php> to read real quotes from published authors.

Submit your manuscript here: <https://www.dovepress.com/international-medical-case-reports-journal-journal>

Dovepress