REFERENCES

- Ha DL, Kim WI, Yang MY, Lee WK, Kim T, Park S, et al. Efficacy and safety of secukinumab for the treatment of moderate to severe psoriasis in Korea. Korean J Dermatol 2019;57:9-14.
- 2. Saunte DM, Mrowietz U, Puig L, Zachariae C. Candida infections in patients with psoriasis and psoriatic arthritis treated with inter-

Brief Report

Annals of Dermatology 2021;33(6) • https://doi.org/10.5021/ad.2021.33.6.586

N Engl J Med 2014;371:326-338.

2017;177:47-62.

Check for updates

Monoclonal Gammopathy-Associated Scleredema Adultorum of Buschke in a Patient with Diabetes Mellitus Successfully Treated with Intravenous Immunoglobulin and Narrow-Band Ultraviolet B Phototherapy: A Case Report

Kyu Rak Hong, Jeong Yeon Hong¹, Euy Hyun Chung¹, Sul Hee Lee, Sung Won Lee², Jung Eun Kim¹

Department of Dermatology, Soonchunhyang University Bucheon Hospital, Bucheon, Departments of ¹Dermatology and ²Rheumatology, Soonchunhyang University Cheonan Hospital, Cheonan, Korea

Dear Editor:

Scleredema is a rare connective tissue disease characterized by the deposition of collagen and mucin, mainly involving upper back and posterior neck. Skin findings include non-pitting edema, skin hardening, and movement limitation¹. It is categorized based on underlying diseases, such as streptococcal infec-

Received April 2, 2020 Revised July 7, 2020 Accepted August 4, 2020

Corresponding Author

Jung Eun Kim Department of Dermatology, Soonchunhyang University Cheonan Hospital, Soonchunhyang University College of Medicine, 31 Suncheonhyang 6-gil, Dongnam-gu, Cheonan 31151, Korea Tel: +82-41-570-2270 Fax: +82-41-570-2271 E-mail: freesia0210@naver.com https://orcid.org/0000-0002-8399-8456 tion (type 1), monoclonal gammopathy (type 2), and diabetes mellitus (DM; type 3). Other diseases including primary hyperparathyroidism, ankylosing spondylitis, Sjögren syndrome, and dermatomyositis have also been described to be associated². Treatment options including immunosuppressive agents, antibiotics, systemic glucocorticoids, and phototherapy have been tried, but no standard treatment protocol has yet been established¹.

leukin-17 inhibitors and their practical management. Br J Dermatol

3. Vallabhaneni S, Chiller TM. Fungal infections and new biologic

4. Langley RG, Elewski BE, Lebwohl M, Reich K, Griffiths CE, Papp K,

et al. Secukinumab in plaque psoriasis--results of two phase 3 trials.

therapies. Curr Rheumatol Rep 2016;18:29.

A 53-year-old male presented with a 1-year history of progressive skin hardening on the posterior neck and upper back. He also reported decreased range of motion. Physical examination revealed non-pitting induration and erythema on the posterior neck and back (Fig. 1A, B). He had hypertension, obesity, and poorly controlled type 1 DM. There was no history of a preceding infection. A skin biopsy performed on his back showed thickened collagen bundles separated by clear spaces in the reticular dermis (Fig. 2). Laboratory tests including a com-

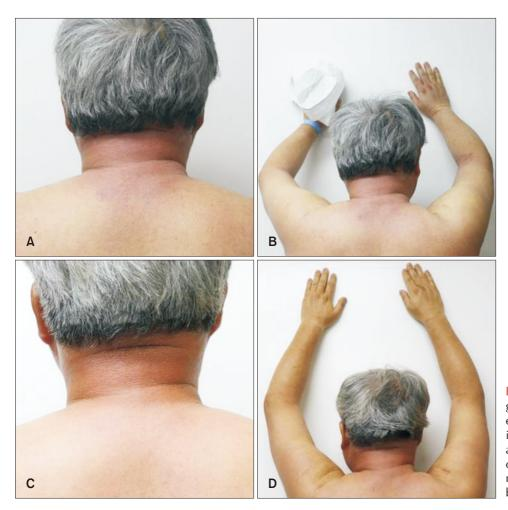



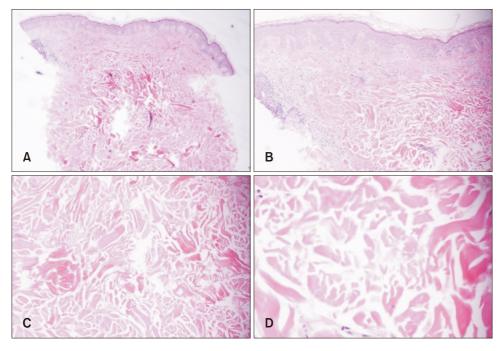

Fig. 2. Histologic figures of the specimen taken from the back. (A) Normal finding in epidermis, thickened collagen bundles in dermis (H&E, original magnification \times 40). (B) Thickened collagen bundles in dermis (H&E, \times 100). (C) Thickened collagen bundles and fenestration caused by mucin deposits in dermis (H&E, \times 200). (D) Fenestration caused by mucin deposits in dermis (H&E, \times 400).

plete blood cell count and a chemistry panel revealed elevated glucose (240 mg/dl) and mild elevated liver enzymes. Plasma electrophoresis and immunofixation showed a monoclonal peak in the gamma globulin region, suggesting monoclonal gammopathy with immunoglobulin G κ . Bone marrow biopsy and skeletal examinations for multiple myeloma were negative. The diagnosis of scleredema was made.

He was first treated with narrow-band ultraviolet B (NB-UVB), phototherapy twice a week and methotrexate 10 to 20 mg per week for 4 months. However, skin induration and range of motion worsened. Monthly intravenous immunoglobulin (IVIG) treatment was initiated at a dose of 2 g/kg over 5 consecutive days combined with NB-UVB phototherapy. After 4 cycles, he noted significant improvement. After 10 cycles, skin stiffness continued to improve without any side effects. External rotation and internal rotation of shoulders also significantly improved (Fig. 1C, D). At the latest follow-up, the patient is maintaining monthly IVIG treatment combined with NB-UVB phototherapy with showing continuous improvement.

Treatment of scleredema remains a challenge, especially when associated with diabetes or gammopathy, which tends to have a protracted clinical course and resistance to many therapies. NB-UVB phototherapy may affect keratinocyte-fibroblast interaction to inhibit fibroblast activation³. IVIG has been reported with successful response in some cases^{4,5}. It is suggested that it may reduce glycosaminoglycans in the skin by acting on the Fc receptor and regulating innate and adaptive immunity. Furthermore, it may suppress proinflammatory cytokines and exert immunomodulatory effects by neutralization of superantigens⁵.

To our knowledge, five previous reports described successful IVIG treatment in scleredema³⁻⁵. However, there were no reports of concurrent monoclonal gammopathy and type 1 DM associated scleredema. Herein, we described a first case of severe, progressive scleredema accompanied by both monoclonal gammopathy and type 1 DM, which showed significant improvement with IVIG and NB-UVB phototherapy. Further studies are needed to explore the exact therapeutic effects of each IVIG and NB-UVB treatment on various types of scleredema.

ACKNOWLEDGMENT

We thank the patient for granting permission to publish this information.

CONFLICTS OF INTEREST

The authors have nothing to disclose.

FUNDING SOURCE

This work was supported by the National Research Foundation of Korea (grant no. NRF-2020M3E5D1A020300) and the Soonchunhyang University Research Fund.

ORCID

Kyu Rak Hong, https://orcid.org/0000-0002-0327-4854 Jeong Yeon Hong, https://orcid.org/0000-0001-7519-6042 Euy Hyun Chung, https://orcid.org/0000-0002-4659-6749 Sul Hee Lee, https://orcid.org/0000-0002-2990-9774 Sung Won Lee, https://orcid.org/0000-0002-1981-742X Jung Eun Kim, https://orcid.org/0000-0002-8399-8456

REFERENCES

- Rongioletti F, Kaiser F, Cinotti E, Metze D, Battistella M, Calzavara-Pinton PG, et al. Scleredema. A multicentre study of characteristics, comorbidities, course and therapy in 44 patients. J Eur Acad Dermatol Venereol 2015;29:2399-2404.
- Eckes B, Wang F, Moinzadeh P, Hunzelmann N, Krieg T. Pathophysiological mechanisms in sclerosing skin diseases. Front Med (Lausanne) 2017;4:120.
- Yoshimura J, Asano Y, Takahashi T, Uwajima Y, Kagami S, Honda H, et al. A case of scleredema adultorum successfully treated with narrowband ultraviolet B phototherapy. Mod Rheumatol 2016;26:302-306.
- Eastham AB, Femia AN, Velez NF, Smith HP, Vleugels RA. Paraproteinemia-associated scleredema treated successfully with intravenous immunoglobulin. JAMA Dermatol 2014;150:788-789.
- Kennemer C, Pavlidakey P, Sami N. Successful treatment with IVIg therapy of diabetes-associated scleredema severe progressive case and review of the literature. Dermatol Ther 2017;30:e12504.