Research Paper

Overexpression of β 1 integrin contributes to polarity reversal and a poor prognosis of breast invasive micropapillary carcinoma

Bingbing Liu^{1,2,3,*}, Xia Zheng^{1,2,*}, Fanfan Meng^{1,2}, Yunwei Han^{1,2}, Yawen Song^{1,2}, Fangfang Liu^{1,2}, Shuai Li^{1,2}, Lanjing Zhang^{1,2,4,5,6,7}, Feng Gu^{1,2}, Xinmin Zhang⁸ and Li Fu^{1,2}

¹Department of Breast Cancer Pathology and Research Laboratory, Tianjin Medical University Cancer Institute and Hospital, National Clinical Research Center for Cancer, Key Laboratory of Cancer Prevention and Therapy, Tianjin, China

²Key Laboratory of Breast Cancer Prevention and Therapy, Tianjin Medical University, Ministry of Education, Tianjin, China

³Department of Pathology, Third Central Hospital of Tianjin, Tianjin Institute of Hepatobiliary Disease, Tianjin Key Laboratory of Artificial Cell, Artificial Cell Engineering Technology Research Center of Public Health Ministry, Tianjin, China

⁴Department of Pathology, University Medical Center of Princeton, Plainsboro, NJ, USA

⁵Rutgers Cancer Institute of New Jersey, New Brunswick, NJ, USA

⁶Department of Chemical Biology, Ernest Mario School of Pharmacy, Rutgers University, Piscataway, NJ, USA

⁷Department of Pathology, Robert Wood Johnson Medical School, and Cancer Institute of New Jersey, Rutgers University, New Brunswick, NJ, USA

⁸Department of Pathology, Cooper University Hospital, Cooper Medical School of Rowan University, Camden, NJ, USA

*These authors contributed equally to this work

Correspondence to: Li Fu, email: fulijyb@hotmail.com Xinmin Zhang, email: xinminzhang58@gmail.com Feng Gu, email: fenggumayo@163.com

Keywords: invasive micropapillary carcinoma; polarity reversal; β1 integrin; metastasis; breast

Received: September 07, 2017 Accepted: November 17, 2017

7 Published: November 30, 2017

Copyright: Liu et al. This is an open-access article distributed under the terms of the Creative Commons Attribution License 3.0 (CC BY 3.0), which permits unrestricted use, distribution, and reproduction in any medium, provided the original author and source are credited.

ABSTRACT

Invasive micropapillary carcinoma (IMPC) of the breast is a highly aggressive breast cancer. Polarity reversal exemplified by cluster growth is hypothesized to contribute to the invasiveness and metastasis of IMPC. In this study, we demonstrate that levels of β 1 integrin and Rac1 expression were greater in breast IMPC than in invasive breast carcinoma of no specific type and paraneoplastic benign breast tissue. We show that silencing β 1 integrin expression using the β 1 integrin inhibitor AIIB2 partially restored polarity in IMPC primary cell clusters and downregulated Rac1. Thus, overexpression of β 1 integrin and Rac1 was associated with breast cancer cell polarity reversal, lymph node metastasis, and poor disease-free survival in IMPC patients. Multivariate analysis revealed that polarity reversal was an independent predictor of poor disease-free survival. These findings indicate that overexpression of β 1 integrin and the resultant upregulation of Rac1 could be potential prognostic biomarkers and targets for treatment of breast IMPC.

INTRODUCTION

Invasive micropapillary carcinoma (IMPC) is a tumor with a propensity for metastasis that occurs in various organs [1-3]. It was first reported in the breast by Fisher *et al.* [4] in 1980, and the term was adopted by the World Health Organization (WHO) classification of breast tumors in 2003 [5]. We have previously shown that breast

IMPC exhibits polarity reversal in cell clusters, which increases the risk of invasion and metastasis [6]. Polarity reversal can be identified by immunohistochemistry (IHC) for E-cadherin (E-cad), epithelial membrane antigen (EMA), mucin family protein-1 (MUC-1), and sialyl-Lewis X (SleX) [7–10]. Liu *et al.* [11] reported that presence of IMPC in breast mucinous carcinoma promotes tumor metastasis and that patients with mixed

IMPC/mucinous carcinoma have worse recurrence-free survival and overall survival (OS) than patients with pure mucinous carcinoma. We theorized that polarity reversal of tumor cell clusters contributes to invasion and metastasis of IMPC and thus to its poor prognosis [12].

Integrins are a family of transmembrane receptors. They are heterodimers composed of α and β subunits. β 1 integrin is mainly expressed in normal cells. Lee *et* al. [13] found that β 1 integrin helps maintain polarity of normal epithelial cells and assists in the formation of glandular lumen. Aberrant expression of $\beta 1$ integrin in human breast carcinoma has been linked to cell adhesion, angiogenesis, tumor progression, and metastasis [14, 15]. Overexpression of $\beta 1$ integrin has been reported in several solid tumors [14, 16], and inhibition of β 1 integrin expression in breast cancer cell lines restores the polarity of tumor cells to a status similar to normal mammary epithelial cells [17, 18]. Other studies showed that treatment of normal epithelial MDCK cells with β1 integrin inhibitor resulted in polarity disorder and malignant phenotype transformation [19, 20]. Thus, balanced expression of $\beta 1$ integrin is required to maintain normal polarity.

Rac is a member of the Rho family of small GTPases that is regulated by integrin and affects a variety of actin-dependent processes including cell-cell adhesion, cell migration, and cellular transformation [21]. Studies have demonstrated that Rac1 induces epithelial polarity in cells adhering to extracellular matrix [22] and contributes to cell migration, loss of adhesion, invasion, and metastasis of tumors [23]. However, its expression and regulatory relationship with β 1 integrin in IMPC have not been reported.

Here, we examined $\beta 1$ integrin and Rac1 expression and assessed their effects on polarity at the cytologic level. We then validated our results in breast cancer cell lines and primary breast cancer cells. We further correlated our findings with patients' clinical outcomes.

RESULTS

β1 integrin positively regulates Rac1 expression

We first evaluated the silencing effects of siRNA- β 1 integrin and siRNA-Rac1 in MCF-10A normal breast epithelial cells. siRNA-ctrl was used as negative control. As shown in Figure 1A and 1B, β 1 integrin mRNA was significantly decreased with siRNA- β 1 integrin transfection. Rac1 mRNA was also significantly decreased with siRNA-Rac1 transfection. At the protein level, both β 1 integrin expression and Rac1 expression were decreased (Figure 1C). When cells were transfected with siRNA-Rac1, Rac1 expression was downregulated, but no significant decrease in β 1 integrin expression was noted (Figure 1D). The results indicate that Rac1 expression is positively regulated by β 1 integrin.

β1 integrin silencing leads to disordered polarity of MCF-10A cell clusters

To assess polarity changes induced by $\beta 1$ integrin, we planted MCF-10A cells in collagen gel for threedimensional (3D) culture and then silenced β 1 integrin expression using siRNA. MUC-1, the marker of cell polarity, was detected by rhodamine-conjugated affinipure goat anti-rabbit IgG (red). Immunofluorescence analysis of the siRNA-ctrl control group showed that MUC-1 was expressed on the inner side of the cell clusters, indicating that MCF-10A cell clusters displayed normal polarity. As shown in Figure 1E, after treatment with siRNA-β1 integrin, MUC-1 staining was predominantly located on the stromafacing surface of the cell clusters, demonstrating polarity reversal. The cell clusters were transformed from having a hollow growth pattern to irregular clusters. When cells were treated with siRNA-Rac1, cell cluster polarity also became disordered (Figure 1E). These observations indicate that loss of \beta1 integrin and/or Rac1 can lead to disordered cell polarity in 3D culture.

AIIB2 downregulates Rac1 in breast cancer cell lines and IMPC primary tumor cells

In 3D cell culture, we treated MCF-7 and MDA-MB-231 breast cancer cell lines, as well as primary tumor cells of IMPC and invasive ductal carcinoma of no specific type (IDC-NST), with AIIB2, a β 1 integrin inhibitor used in previous studies [24–26]. After 72 hours of incubation with AIIB2, Rac1 protein levels decreased in both cancer cell lines (Figure 2A) and primary tumor cells (Figure 2B, 2C), indicating that AIIB2-induced inhibition of β 1 integrin downregulates Rac1. These findings support the earlier conclusion that β 1 integrin positively regulates Rac1 expression.

AIIB2 causes polarity change in IMPC cell clusters

To assess whether $\beta 1$ integrin induces polarity changes, we planted IMPC primary tumor cells in collagen gel for 3D culture and then treated the cells with AIIB2. Rhodamine-conjugated affinipure goat anti-rabbit IgG was used to label MUC-1 (red), and rhodamine-conjugated affinipure goat anti-mouse IgG was used to label E-cad (green). Immunofluorescence analysis identified polarity reversal in IMPC cell clusters without AIIB2 treatment. After AIIB2 treatment, polarity was partially restored. Similar changes were observed in IDC-NST cells (Figure 3). These observations suggest that $\beta 1$ integrin overexpression causes tumor cell polarity reversal.

β1 integrin and Rac1 are overexpressed in IMPC

We evaluated $\beta 1$ integrin and Rac1 expression in breast IMPC tissues by IHC. $\beta 1$ integrin was mainly

expressed on the cell membrane with brown-yellow color (Figure 4A). Rac1 was predominantly expressed in the nucleus, whereas the cytoplasm was stained with brown particles (Figure 4A). Of 102 IMPC samples, 80 (78.4%) demonstrated high β 1 integrin levels and 81 (79.4%) demonstrated high Rac1 levels. Of 48 paraneoplastic

benign breast tissue samples, 30 (62.5%) demonstrated high β 1 integrin levels and 29 (60.4%) demonstrated high Rac1 levels. β 1 integrin and Rac1 levels were significantly greater in IMPC than paraneoplastic benign breast tissue (P = 0.040 and P = 0.035, respectively) (Table 1).

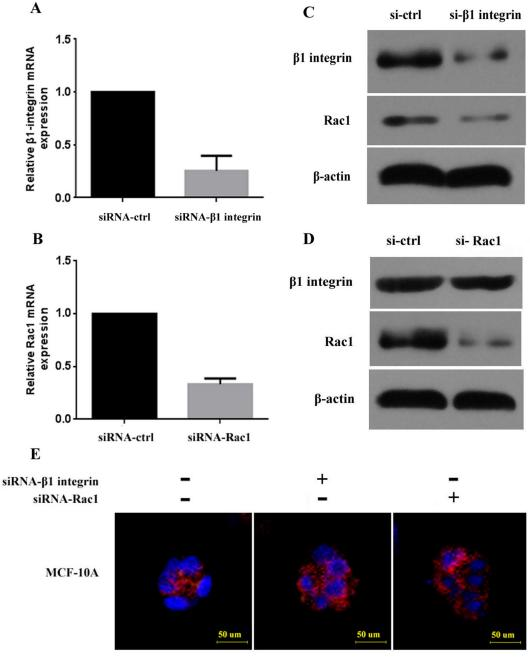

MUC-1/Nuclei

Figure 1: β 1 integrin and Rac1 expression and polarity of breast cancer cell lines with silencing of β 1 integrin and Rac1. (A, B) β 1 integrin and Rac1 mRNA in MCF-10A was downregulated after transfection with siRNA- β 1 integrin and siRNA-Rac1. (C, D) Decreased β 1 integrin and Rac1 protein expression in MCF-10A was detected by Western blot after transfection with siRNA- β 1 integrin and siRNA-Rac1. β -actin was used as control. (E) Disordered polarity of MCF-10A cell clusters in 3D culture after treatment with siRNA- β 1 integrin and siRNA-Rac1 is shown. Normal polarity was determined by MUC-1 (red) at the luminal surface of control cells. Nuclei are shown with DAPI (blue). Scale bars, 50 µm. si-ctrl: control cell line.

Of 100 IDC-NST samples, 63 (63%) demonstrated high β 1 integrin levels and 67 demonstrated high Rac1 levels. β 1 integrin and Rac1 levels were significantly greater in IMPC than IDC-NST (Z = -2.571, P = 0.010; and Z = -1.988, P = 0.047 respectively) (Table 2).

Upregulated β1 integrin expression correlates with lymph node metastasis (LNM), polarity reversal, and Rac1 overexpression in IMPC

IMPC patients with high $\beta 1$ integrin expression had a higher incidence of LNM than patients with low

expression (87.7% vs 61.9%; P = 0.006). Similarly, IDC-NST patients with high β 1 integrin expression had a higher incidence of LNM than patients with low expression (61.9% vs 37.8%; P = 0.020) (Table 3). Overexpression of β 1 integrin in IMPC was positively correlated with LNM (rs = 0.273, P = 0.005), Rac1 expression (rs = 0.280, P = 0.004), and polarity reversal (rs = 0.268, P = 0.007). However, no significant association was observed between β 1 integrin expression and age, tumor size, histologic grade, or estrogen receptor (ER), progesterone receptor (PR), or human epidermal growth factor receptor 2 (HER2) status (Table 4).

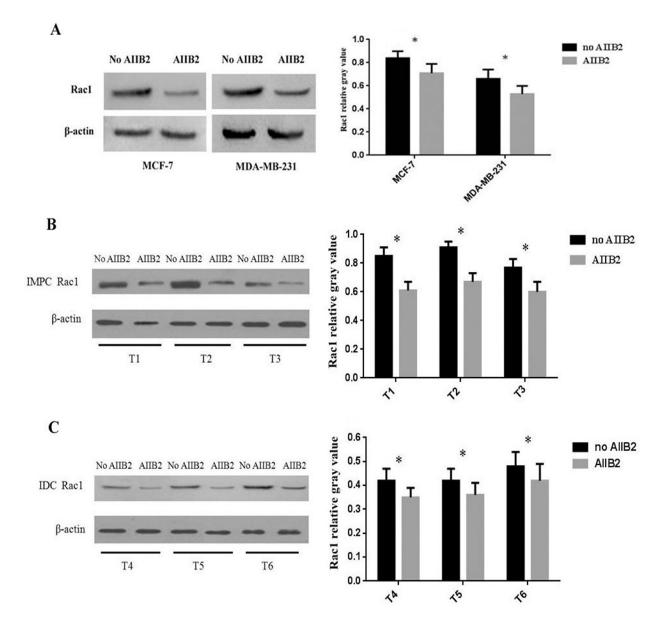

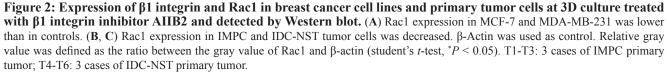

Upregulated Rac1 expression correlates with LNM and polarity reversal in IMPC

IMPC patients with high Rac1 expression had a higher incidence of LNM than patients with low expression (88.9% vs 57.1%; P = 0.001). Similarly, IDC-NST patients with high Rac1 expression had a higher incidence of LNM than patients with low expression (61.2% vs 36.3%; P = 0.019) (Table 3). Overexpression of Rac1 in IMPC was positively correlated with LNM (rs = 0.337, P = 0.001), β 1 integrin expression (rs = 0.280, P = 0.004), and polarity reversal (rs = 0.268, P = 0.007). No significant associations were observed between Rac1 expression and age, tumor size, histologic grade, or ER, PR, or HER2 status (Table 5).

LNM rate is significantly higher for IMPC and IDC-NST tumors with weak β 1 integrin and Rac1 expression than in tumors with negative expression

Twenty-one IMPCs showed low $\beta 1$ integrin expression: 14 had weak expression and 7 had negative expression. Eleven (78.6%) of 14 IMPC patients with weak $\beta 1$ integrin expression had LNM, whereas 2 (28.6%) of 7 patients with negative expression had LNM (P = 0.026) (Table 6). Thirty-seven IDC-NSTs showed low β 1 integrin expression: 21 had weak expression and 16 had negative expression. Eleven (52.4%) of 21 IDC-NST patients with weak β 1 integrin expression had LNM, whereas 3 (18.8%) of 16 patients with negative expression had LNM (P = 0.037) (Table 6).

Twenty-one IMPCs showed low Rac1 expression: 13 had weak expression and 8 had negative expression. Ten (76.9%) of 13 IMPC patients with weak Rac1 expression had LNM, whereas 2 (25%) of 8 patients with negative expression had LNM (P = 0.020) (Table 6). Thirty-three IDC-NSTs showed low Rac1 expression: 14 had weak expression and 19 had negative expression. Eight (57.1%) of 14 IDC-NST patients with weak Rac1 expression had LNM, whereas 4 (21.1%) of 19 patients with negative expression had LNM (P = 0.033) (Table 6).

Polarity reversal correlates with LNM and β1 integrin expression in IMPC patients

AIIB2

Among the 102 IMPC patients, 84 (82.4%) demonstrated LNM, an incidence significantly higher than that in IDC-NST patients (53%; P = 0.000) (Table 2). No

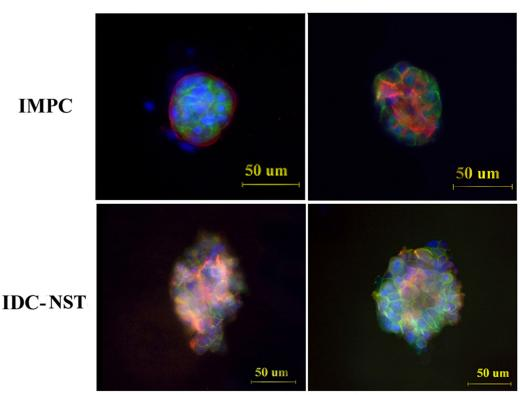

No AIIB2

MUC-1/E-cadherin/Nuclei

Figure 3: Polarity alterations induced by the β 1 integrin inhibitor AIIB2. IMPC and IDC-NST cells were stained with anti-MUC-1 antibody (red) and anti-E-cadherin antibody (green), and the nuclei were stained with DAPI (blue). Representative confocal images were taken. Scale bars, 50 µm.

significant differences in patient age, tumor size, histologic grade, or ER, PR, or HER2 status were identified between the IMPC and IDC-NST groups (P > 0.05) (Table 2).

We next investigated the association between polarity reversal (Figure 4B, 4C) and β 1 integrin expression, Rac1 expression, and LNM rate *in vivo* by MUC-1 IHC. Among the 102 IMPC samples, 87 (85.3%) showed reversed polarity; in contrast, 4 (4%) of 100 IDC-NST samples showed reversed polarity (Table 2). Polarity reversal in IMPC was positively correlated with overexpression of β 1 integrin (rs = 0.268, *P* = 0.007) and Rac1 (rs = 0.268, *P* = 0.007) and presence of LNM (rs = 0.316, *P* = 0.001). No significant association was observed between polarity reversal and age, tumor size, histologic grade, or ER, PR, or HER2 status (*P* > 0.05) (Table 7). Our results indicate that polarity reversal is associated with increased LNM in IMPC.

Overexpression of $\beta 1$ integrin correlates with poor prognosis of IMPC patients

To assess whether β 1 integrin expression correlates with the prognosis of IMPC patients, DFS and OS analyses were performed in all patients. Kaplan-Meier survival curves showed that DFS was significantly shorter in patients with overexpression of β 1 integrin or Rac1 or with polarity reversal than in patients with low β 1 integrin or Rac1 expression or without polarity reversal (P = 0.017, P = 0.026, and P = 0.003, respectively) (Figure 5A–5C). The DFS of patients with both β 1 integrin and Rac1 overexpression was

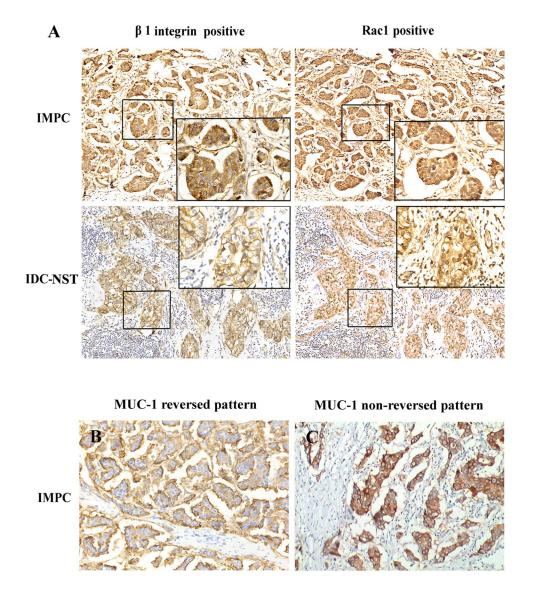

Figure 4: (A) Immunohistochemical stain of β 1 integrin and Rac1 in IMPC and IDC-NST (×200). β 1 integrin was predominantly expressed on the cell membrane with brown-yellow color, whereas Rac1 was primarily expressed in the nucleus and cytoplasm. (B) Reversed immunohistochemistry pattern of MUC-1 in IMPC, which was defined as the presence of complete linear reactivity on the outer surface of tumor cell clusters facing stroma (×200). (C) Nonreversed immunohistochemistry pattern of MUC-1 in IMPC, which was defined as whole cytoplasmic membrane staining of tumor cell clusters (×200).

Protein expression	Paraneoplastic benign breast <i>n</i> (%)	IMPC n (%)	χ^2	<i>P</i> value [*]	
β1 integrin					
High	30 (62.5)	80 (78.4)	1.226	0.040	
Low	18 (37.5)	4.236		0.040	
Rac1					
High	29 (60.4)	81 (79.4)	4 451	0.025	
Low	17 (35.4)	21 (20.6)	4.451	0.035	

IMPC:invasive micropapillary carcinoma.

**P* values were calculated by χ^2 test.

Table 2: Clinicopathological characteristics of IMPC and IDC-NST patients

Characteristics	IMPC(%)	IDC-NST(%)	Z	<i>P</i> value [*]	
Age (years)					
≤52	43 (42.2)	55 (55)	1.002	0.070	
>52	59 (57.8)	45 (45)	-1.882	0.069	
Tumor size (T stage)					
T1	28 (27.5)	36 (36)			
T2	60 (58.8)	57 (57)	-1.712	0.087	
Т3-Т4	14 (13.7)	7 (7)			
Histological grade					
Ι	10 (9.8)	13 (13)			
II	67 (65.7)	71 (71)	-1.512	0.131	
III	25 (24.5)	16 (16)			
Lymph node status					
No metastasis	18 (17.6)	47 (47)	4 45 4	0.000	
metastasis	84 (82.4)	53 (53)	-4.454	0.000	
ER status					
Negative	43 (42.2)	41 (41)	0.166	0.070	
Positive	59 (57.8)	59 (59)	-0.166	0.868	
PR status					
Negative	41 (40.2)	39 (39)	0.172	0.9(2	
Positive	61 (59.8)	61 (61)	-0.173	0.862	
Her2 status					
Negative	83 (81.4)	71 (71)	-1.727	0.084	
Positive	19 (18.6)	29 (29)	-1.727	0.084	
β1 integrin expression					
Low	21 (20.6)	37 (37)	-2.571	0.010	
High	81 (79.4)	63 (63)	-2.3/1	0.010	
Rac1 expression					
Low	21 (20.6)	33 (33)	-1.988	0.047	
High	81 (79.4)	67 (67)	-1.900	0.047	
MUC-1 expression					
Non-reversed pattern	15 (14.7)	96 (96)	11 500	0.000	
Reversed pattern	87 (85.3)	4 (4)	-11.582	0.000	

ER:estrogen receptor, PR:progesterone receptor, HER-2:human epidermal growth factor receptor 2, IMPC:invasive micropapillary carcinoma, IDC-NST: invasive breast carcinoma of no specific type.

*P values were calculated by Mann-Whitney U test.

Histologycal	LN status	β1 integrin expression		χ^2	<i>P</i> *	Rac1 expression		χ^2	P *
type		high	low	-	value -	high	low		value
IMPC									
	Metastasis	71	13	7 (00	0.006	71	12	11.565	0.001
	No metastasis	10	8	7.608	0.006	9	9		
IDC-NST									
	Metastasis	39	14	5 420	0.020	41	12	5 470	0.010
	No metastasis	24	23	5.420	0.020	26	21	5.472	0.019

Table 3: Lymph node metastasis of IMPC and IDC-NST with low or high expression of $\beta 1$ integrin and Rac1

IMPC: invasive micropapillary carcinoma, IDC-NST: invasive breast carcinoma of no specific type, LN: Lymph node **P* values were calculated by χ^2 test.

Changetonistics	β1 integrin	n expression	-	<i>P</i> value [*]	
Characteristics	Low	High	- r _s		
Age(years)					
≤52	6	37	0.140	0.1/0	
>52	15	44	-0.140	0.160	
Tumor size (T stage)					
T1	3	25			
T2	18	42	-0.014	0.889	
T3–T4	0	14			
Histological grade					
Ι	2	8			
II	16	51	0.095	0.343	
III	3	22			
Lymph node status					
No metastasis	8	10	0.273	0.005	
metastasis	13	71	0.275	0.005	
ER status					
Negative	5	38	-0.189	0.057	
Positive	16	43	-0.189	0.037	
PR status					
Negative	5	36	-0.170	0.087	
Positive	16	45	-0.170	0.087	
Her2 status					
Negative	18	65		A 4	
Positive	3	16	0.057	0.571	
Rac1 expression					
Low	9	12	0.280	0.004	
High	12	69	0.200	0.001	
MUC-1 expression					
Non-reversed pattern	7	8			
Reversed pattern	14	73	0.268	0.007	

ER:estrogen receptor, PR:progesterone receptor, HER-2:human epidermal growth factor.

receptor 2, IMPC:invasive micropapillary carcinoma.

*P values were calculated by Spearman's Rank-Correlation test.

	Rac1 ex	pression			
Characteristics —	Low	High	r _s	P value [*]	
Age(years)					
≤52	9	34	0.007	0.042	
>52	12	47	0.007	0.943	
Tumor size (T stage)					
T1	5	23			
T2	14	46	-0.001	0.993	
Т3-Т4	2	12			
Histological grade					
Ι	3	7			
II	13	54	0.042	0.673	
III	5	20			
Lymph node status					
No metastasis	9	9	0.227	0.001	
metastasis	12	72	0.337	0.001	
ER status					
Negative	9	34	0.007	0.042	
Positive	12	47	0.007	0.943	
PR status					
Negative	5	36	0.150	0.007	
Positive	16	45	-0.170	0.087	
Her2 status					
Negative	16	67	0.0.00	0.400	
Positive	5	14	-0.068	0.499	
β1 integrin expression					
Low	9	12	0.000	0.004	
High	12	69	0.280	0.004	
MUC-1 expression					
Non-reversed pattern	7	8	0.260	0.007	
Reversed pattern	14	73	0.268	0.007	

ER:estrogen receptor, PR:progesterone receptor, HER-2:human epidermal growth factor.

receptor 2, IMPC:invasive micropapillary carcinoma.

 *P values were calculated by Spearman's Rank-Correlation test.

significantly shorter than in patients with overexpression of only β 1 integrin or Rac1 (P = 0.029 and P = 0.019 separately), whereas no significant difference in DFS was noted between patients with overexpression of both β 1 integrin and Rac1 and patients with low expression of both of these markers (Figure 5D). No significant OS differences were observed between patients with and without high expression of β 1 integrin and/ or Rac1 or patients with and without polarity reversal (data not shown). Univariate Cox regression analysis revealed that increased tumor size, presence of LNM, overexpression of β 1 integrin and/or Rac1, and polarity reversal are associated with worse DFS in patients with IMPC (P < 0.05) (Table 8). However, multivariate Cox regression analysis only confirmed that increased tumor size (P = 0.010) and polarity reversal (P = 0.031) were independent predictors of poor DFS in IMPC patients (Table 8).

DISCUSSION

Pure breast IMPC is rare, constituting <2% of breast cancers; however, IMPC has a high rate of metastasis. Currently, there are no universally accepted criteria for

Pathology type	LN status	β1 integrin expression		~ ²	P value*	Rac 1 expression		~ ²	P value*	
Pathology type	LIN Status	+	_	λ	<i>I</i> value	+	_	X	r value	
IMPC	LN+	11	2	4.047	0.026	10	2	5 450	0.020	
IMPC	LN-	3	5	4.947 0.020	0.020	0.020	3 6	6	5.452	0.020
IDC NCT	LN+	11	3	1267	0.027	8	4	4 5 2 7	0.022	
IDC-NST	LN-	10	13	4.367	0.037	6	15	4.537	0.033	

Table 6: Lymph node metastasis in IMPC and IDC-NST with **\beta1** integrin and Rac1 low expression

IMPC: invasive micropapillary carcinoma, IDC-NST: invasive breast carcinoma of no specific type. **P* values were calculated by χ^2 test.

Table 7: MUC-1 ex	pression and clinic	opathological paran	neters of IMPC patients

	MUC-1 ex	pression			
Characteristics	Non-reversed pattern	Reversed pattern	r _s	P value*	
Age (years)					
≤52	4	39	0.120	0.100	
>52	11	48	-0.130	0.192	
Tumor size (T stage)					
T1	4	24			
T2	9	51	-0.003	0.974	
Т3-Т4	2	12			
Histological grade					
Ι	3	7			
II	9	58	0.101	0.312	
III	3	22			
Lymph node status					
No metastasis	7	11	0.316	0.001	
metastasis	8	76	0.310	0.001	
ER status					
Negative	5	38	0.054	0.450	
Positive	10	49	-0.074	0.459	
PR status					
Negative	3	38	0.151	0.007	
Positive	12	49	-0.171	0.086	
Her2 status					
Negative	12	71			
Positive	3	16	0.015	0.884	
β1 integrin expression					
Low	7	14			
High	8	73	0.268	0.007	
Rac1 expression					
Low	7	14	0.269	0.007	
High	8	73	0.268	0.007	

ER:estrogen receptor, PR:progesterone receptor, HER-2:human epidermal growth factor.

receptor 2, IMPC:invasive micropapillary carcinoma.

**P* values were calculated by Spearman's Rank-Correlation test.

pathologic diagnosis of IMPC, particularly regarding the required proportion of micropapillary clusters in a nonhomogeneous tumor. In this study, we selected tumors consisting of at least 50% IMPC component. Based on previous studies, we hypothesized that tumor cell polarity reversal is a critical factor facilitating metastasis. The integrins constitute a family of polarity-related proteins, and their upregulation in breast cancer cells has been reported [27], although conflicting results have also been described [28]. We chose to study the expression of β 1 integrin and Rac1 in breast cancer cell lines and IMPC and correlated our findings with the clinicopathologic features of patients. To our knowledge, this is the first study to investigate the role of β 1 integrin and Rac1 expression in IMPC.

We showed that when $\beta 1$ integrin expression was blocked in the MCF-10A cell line by siRNA- $\beta 1$ integrin, the expression of Rac1 was also significantly downregulated. In contrast, when Rac1 expression was blocked in the same cell line by siRNA-Rac1, no significant decrease in β 1 integrin expression was found. The results confirm that, at least in the MCF-10A cell line, β 1 integrin positively regulates Rac1 expression, but not the reverse, and indicate that Rac1 is in a downstream position to β 1 integrin in the chain of molecular processes that maintain epithelial cell polarity.

Using 3D culture, we demonstrated that the polarity of MCF-10A clusters became disordered after treatment with siRNA- β 1 integrin; the cell clusters were transformed from normal clusters with a hollow growth pattern to irregular cell clusters, as reported previously by others [19, 20]. Weaver *et al.* [17] reported that treatment of breast cancer cells with inhibitory β 1 integrin antibody leads to a striking morphologic and functional reversion to a normal phenotype. We confirmed these results in our study, in which treatment with the β 1 integrin inhibitor AIIB2 partially abrogated the polarity reversal seen in IMPC clusters. These results indicate that upregulation of β 1 integrin causes polarity reversal of IMPC cells, followed by

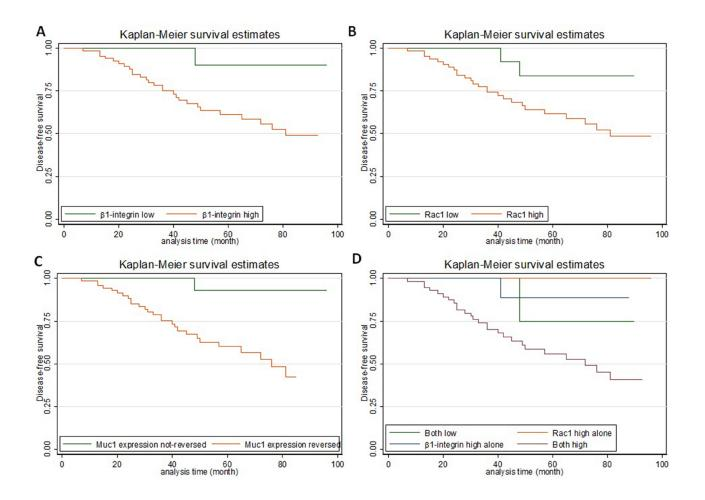

Figure 5: Kaplan-Meier curves showing the prognostic value of β 1 integrin, Rac1, and (reversal of) MUC-1 expression in IMPC. (A) High β 1 integrin expression was correlated with shorter disease-free survival (DFS) (P = 0.017). (B) High Rac1 expression was correlated with shorter DFS (P = 0.027). (C) MUC-1 reversed pattern was correlated with shorter DFS (P = 0.004). (D) The DFS of patients with high β 1 integrin and Rac1 expression was shorter than that of patients with high expression of only one of these markers (both high vs β 1 integrin high, P = 0.029; both high vs Rac1 high, P = 0.019; and both high vs both low, P = 0.15).

Vastablas		Univariable			Multivariable	
Variables -	HR	95% CI	P value	HR	95% CI	P value
Age (years)						
\leq 52 vs >52	0.835	0.395-1.769	0.639	_	_	_
Tumor size (T stage)						
T1 vs T2 vs T3–T4	1.856	1.036-3.327	0.038	2.091	1.166-3.749	0.013
Histological grade						
I vs II vs III	1.043	0.517-2.105	0.907	_	_	_
Lymph node status						
No metastasis vs metastasis	9.080	1.227-67.192	0.031	3.521	0.459-27.032	0.226
ER status						
Negative vs Positive	0.922	0.436-1.950	0.832	_	_	_
PR status						
Negative vs Positive	0.701	0.333-1.475	0.349	_	_	_
Her2 status						
Negative vs Positive	0.980	0.396-2.426	0.965	_	_	_
β1 integrin expression						
Low vs High	7.806	1.060-57.479	0.044	2.913	0.379-22.379	0.304
Rac1 expression						
Low vs High	4.446	1.054-18.754	0.042	3.005	0.666-13.553	0.152
MUC-1 expression						
Non-reversed pattern vs Reversed pattern	11.658	1.543-88.061	0.017	8.005	1.025-62.521	0.047

Table 8: Univariate and multivariate cox regression analysis for disease-free survival of breast IMPC patients

ER: estrogen receptor, PR: progesterone receptor, HER-2: human epidermal growth factor receptor 2, IMPC: invasive micropapillary carcinoma, HR: hazard ratio, CI: confidence interval.

formation of tumor cell clusters as a result of upregulation of Rac1. This could explain how morula-like clusters of IMPC are formed and could support our previous findings that IMPC tumor cells divorce from primary tumor and then invade and metastasize through tumor cell clusters [12].

Our immunohistochemical analysis revealed that B1 integrin and Rac1 expression was higher in IMPC than in paraneoplastic benign breast tissue and IDC-NST. IMPC patients with high expression of both B1 integrin and Rac1 had a significantly higher incidence of LNM than patients with low expression of both markers or with high expression of only one marker. In patients with IMPC that showed weak expression of \beta1 integrin and/or Rac1, the incidence of LNM was significantly greater than in patients with no expression. A similar trend was observed in patients with IDC-NST. A study in patients with IDC-NST showed that increased Rac1 expression was associated with partial reversed cell polarity and LNM, which supports the idea that IDC-NST with partial reversed cell polarity may be part of the IMPC spectrum [8, 29]. Univariate analysis showed that β 1 integrin and Rac1 overexpression was associated with tumor cell polarity reversal, presence of LNM, and decreased DFS in IMPC

patients. Multivariate analysis indicated that polarity reversal was an independent predictor for poor DFS in IMPC patients. These results suggest that upregulated β 1 integrin may promote LNM of IMPC through formation of tumor clusters with polarity reversal. Perhaps this proposed model could be applied to other metastasis-prone tumors with IMPC growth patterns, including tumors of the lungs, ovaries, and colon [1–3].

Of note, patients with IMPC with high expression of both β 1 integrin and Rac1 had a worse DFS than patients with high expression of either β 1 integrin or Rac1. One explanation for this result is that tumor cell polarity reversal might require Rac1 to be activated by β 1 integrin. Both β 1 integrin and Rac1 could be involved in multiple molecular pathways, and activation of Rac1 by other unknown factors might lead to unrelated biologic events. This might explain why high expression of Rac1 alone had virtually no impact on DFS and why high expression of β 1 integrin alone had minimal impact (Figure 5D). In addition, the prognostic difference between high expression of both markers and low expression of both markers did not reach statistical significance. However, the number of IMPC patients included in the clinical assessment was small, and it is possible that low expression of both β 1 integrin and Rac1 represents another abnormality unrelated to polarity reversal. Investigations using greater numbers of patients are required to validate these findings.

In conclusion, this study indicates that that high metastatic potential of breast IMPC is associated with polarity reversal of tumor cell clusters. β 1 integrin positively regulates Rac1, an important factor involved in polarity reversal in IMPC. Overexpression of β 1 integrin and the associated upregulation of Rac1 are associated with cancer cell polarity reversal, presence of LNM, and poor DFS, and polarity reversal is an independent predictor of poor prognosis of breast IMPC patients. Additional studies are warranted to validate these findings and to further explore the mechanisms involved in tumor growth and metastasis of breast IMPC.

MATERIALS AND METHODS

Antibodies used include anti- β 1 integrin (ab52971, Abcam), anti-Rac1 (ab33186, Abcam), anti-E-cad (ab1416, Abcam), and anti-MUC-1 (ab109185, Abcam). Other reagents included $\beta 1$ integrin inhibitor AIIB2 (Developmental Studies Hybridoma Bank, United States), type I collagenase (Solarbio, China), collagen gel (Nitta Gelatin, Japan), culture media (Gibco), and Lipofectamine 2000 and TRIzol (Invitrogen). siRNAs were synthesized by GenePharma, China, and the sequences were as follows: siRNA-β1 integrin: forward, 5'-GUU UAA UGU CUG GUG CUU TT-3'; reverse, 5'-AAG CAC CAG ACA UUA AAC TT-3'; siRNA-Rac1: forward, 5'-UAA AGA CAC GAU CGA GAA AUU-3'; reverse, 5'-UUU CUC GAU CGU GUC UUU AUU-3'; and siRNA-ctrl: forward, 5'-UUC UCC GAA CGU GUC ACG UTT-3'; reverse, 5'-ACGUGACACGUUCGGAGAATT-3'.

Breast cancer tissue samples

Formalin-fixed, paraffin-embedded tissue blocks from 102 patients with breast IMPC collected from 2007 to 2008 were retrieved from the archive of the Department of Breast Cancer Pathology and Research Laboratory, Tianjin Medical University Cancer Hospital, Tianjin, China. All cases had an IMPC component constituting >50% of the tumor volume. Paraneoplastic benign breast tissue was available in 48 blocks. In addition, 100 random cases of IDC-NST were retrieved during the same period as the control group. The diagnosis was confirmed independently by two pathologists using World Health Organization (WHO) criteria [30]. None of the patients received preoperative radiation or chemotherapy. Patients were followed for 1 to 100 months, with a median followup time of 63 months. Fresh tumor tissue samples were obtained from five IMPC and five IDC-NST patients who underwent surgical resection from November 2015 to May 2016. The research protocol was approved by the Tianjin Medical University Institutional Review Board, and informed consent was obtained from all participants.

Cell culture

MCF-7 and MDA-MB-231 cell lines were grown in DMEM high glucose supplemented with 10% fetal bovine serum and 1% penicillin-streptomycin (P/S) solution at 37°C in a 5% CO2 incubator. The MCF-10A cell line was grown in DMEM/F12 supplemented with 5% horse serum, 10 μ g/mL of insulin, 20 ng/mL of epidermal growth factor, 0.5 μ g/mL of hydrocortisone, 1% NEAA, and 1% P/S solution at 37°C in a 5% CO2 incubator.

In breast cancer primary culture, after removal of adipose tissue, tumor tissue was treated as previously described [31]. Cells cultured in flask were then digested and centrifuged. Collagen gel was prepared on ice for 3D cell culture. The cells were counted and embedded in collagen gel with a cell density of 1.5×10^5 /mL. The collagen gel was then planted in a 24-well plate. After incubation at 37°C for 1 hour, complete medium was added and changed in 3-day intervals. After incubation for 3 to 7 days, spheroids of various sizes were harvested. For the inhibitor assessment, AIIB2 (7.5 µg/mL) was added on the day of planting, and the medium was replaced with a new one containing fresh inhibitor every 3 days. Control cultures were treated with ordinary medium only.

siRNA transfection

Cells were treated with siRNA and Lipofectamine 2000. After 6 hours of incubation, transfection medium was replaced with complete culture medium for 48 hours. To verify the siRNA efficacy, cells were lysed and β 1 integrin and Rac1 expression was analyzed by real-time polymerase chain reaction (PCR) and Western blot.

Real-time PCR

TRIzol reagent was used to isolate RNA from cultured cells. cDNA was synthesized by SuperScript III reverse transcriptase (Invitrogen) using random primers. PCR reactions were performed using QuantiTect SYBR Green RT-PCR Kit (Qiagen), according to the manufacturer's instructions. The sequences of the semiquantitative reverse transcriptase PCR primers were as follows: B1 integrin: forward 5'-CAT CTG CGA GTG TGG TGT CT-3', reverse 5'-GGG GTA ATT TGT CCC GAC TT-3'; Rac1: forward 5'-AGC TTT TGC GGA GAT TTT GA-3', reverse 5'-CCC GTG ACA CTT TCA TTC CT-3'; and GAPDH: forward 5'-CGG AGT CAA CGG ATT TGG TCG TAT-3', reverse 5'-AGC CTT CTC CAT GGT GGT GAA GAC-3'. Initial denaturation was at 94°C for 2 minutes, followed by 30 cycles of 94°C for 20 seconds and 60° for 30 seconds.

Western blot

Three-dimensional cultured collagen gel was digested by type I collagenase and centrifuged before protein extraction. Total protein extracts from 3D cell cultures were prepared as described previously [24]. The protein concentration of each lysate was measured using the BCA method (Beyotime, China). Twenty micrograms of protein from each sample were separated by 10% SDSpolyacrylamide gel electrophoresis and transferred to PVDF membranes (Millipore, Billerica, MA) for 2 hours. The membranes were blocked with 5% skim milk for 1 hour. After overnight incubation with primary antibody β 1 integrin (1:5000) and Rac1 (1:5000), membranes were incubated with secondary antibodies for 1 hour, and proteins were detected using the LiCor Odyssey Infrared Imaging System. Anti-β-actin antibodies were used as internal control.

Immunofluorescence analysis

Primary tumor cells in 3D culture were fixed with 4% paraformaldehyde for 20 minutes and washed three times with phosphate-buffered saline (PBS); then 0.25% Triton X-100 (PBS prepared) was added for 20 minutes. The collagen gel was blocked with 3% BSA for 40 minutes. The cells were then washed with PBS and incubated with primary antibodies E-cad (1:50) or MUC-1 (1:200) overnight at 4°C in a dark wet chamber, followed by incubation with secondary antibodies (ZF-0316/ZF-0312; Zhongshan Golden Bridge, China) for 2 hours at room temperature. After washing with PBS, the nuclei were counterstained with DAPI (blue). Immunofluorescent images were captured by the Olympus IX51 (Olympus, Tokyo, Japan) confocal microscope. Experiments were repeated a minimum of three times.

Clinicopathologic features

Tumor size was measured as the largest dimension grossly or microscopically. Lymph node status was obtained from pathologic report. The tumor grade and tumor-node-metastasis (TNM) stage were assigned according to the standard WHO classification [30]. IHC for ER, PR, and HER2 was re-evaluated at review of each case. Tumors with staining in >1% of tumor cell nuclei were defined as positive for ER and PR [32]. HER2 immunostaining was evaluated per the Dako HercepTest scoring system.

Immunohistochemistry

IHC was performed using standard procedure [33] on properly prepared 4- μ m tissue sections with the following primary antibodies: β 1 integrin (1:300), Rac1 (1:1000), and MUC-1 (1:500). Negative controls were prepared by omitting the primary antibodies.

β1 integrin immunoreactivity was scored based on the percentage of positive tumor cells: $0 \le 10\%$; 1+: 11%-25%; 2+: 26%-50%; and 3+: > 50% [14]. Cases were assigned to high expression (2+ or 3+) or low expression (0 or 1+) groups, per the previously described method [34]. In Rac1 evaluation, cases were divided into three groups (0: 0%; 1+: 1%-33%; and 2+: $\ge 34\%$) and further classified as high expression (2+) or low expression (0 or 1+) [35]. MUC-1 reversed pattern was defined as the presence of complete linear reactivity on the outer surface of tumor cell clusters facing stroma (ie, polarity reversal) [36].

Statistical analysis

Statistical analysis was carried out using SPSS 19.0. Differences among groups were analyzed using the Mann-Whitney U test. Correlations between two variables were evaluated using Spearman's rank correlation analysis. Survival curves for DFS and OS were constructed using the Kaplan-Meier method, and the differences between two groups were assessed using the log-rank test. Cox proportional hazards models were used to perform univariate and multivariable analysis. A two-tailed P < 0.05 was considered statistically significant.

CONFLICTS OF INTEREST

None.

REFERENCES

- Amin MB, Ro JY, el-Sharkawy T, Lee KM, Troncoso P, Silva EG, Ordóñez NG, Ayala AG. Micropapillary variant of transitional cell carcinoma of the urinary bladder: histologic pattern resembling ovarian papillary serous carcinoma. Am J Surg Pathol. 1994; 18:1224–1232.
- Sakamoto K, Watanabe M, De La Cruz C, Honda H, Ise H, Mitsui K, Namiki K, Mikami Y, Moriya T, Sasano H. Primary invasive micropapillary carcinoma of the colon. Histopathology. 2005; 47:479–484.
- Kuroda N, Hamaguchi N, Ohara M, Hirouchi T, Miyzaki E, Mizuno K. Intracytoplasmic lumina in invasive micropapillary carcinoma of the lung. Diagn Cytopathol. 2006; 34:224–226.
- Fisher ER, Palekar AS, Redmond C, Barton B, Fisher B. Pathologic findings from the National Surgical Adjuvant Breast Project (protocol no. 4): VI, invasive papillary cancer. Am J Clin Pathol. 1980; 73:313–322.
- Tavessoli FA, Devilee P. WHO Classification of Tumours: Pathology and Genetics: Tumours of the Breast and Female Genital Organs. Lyon, France: IARC Press; 2003:10.
- Fu L, Ikuo M, Fu XY, Liu TH, Shinichi T. Relationship between biologic behavior and morphologic features of invasive micropapillary carcinoma of the breast. Zhonghua Bing Li Xue Za Zhi. 2004; 33:21–25.

- 7. Fan Y, Lang RG, Wang Y, Sun BC, Fu L. Relationship between expression of cell adhesion molecules and metastatic potential in invasive micropapillary carcinoma of breast. Zhonghua Bing Li Xue Za Zhi. 2004; 33:308–311.
- Acs G, Esposito NN, Rakosy Z, Laronga C, Zhang PJ. Invasive ductal carcinomas of the breast showing partial reversed cell polarity are associated with lymphatic tumor spread and may represent part of a spectrum of invasive micropapillary carcinoma. Am J Surg Pathol. 2010; 34:1637–1646.
- Nassar H, Pansare V, Zhang H, Che M, Sakr W, Ali-Fehmi R, Grignon D, Sarkar F, Cheng J, Adsay V. Pathogenesis of invasive micropapillary carcinoma: role of MUC1 glycoprotein. Mod Pathol. 2004; 17:1045–1050.
- Wei J, Cui L, Liu F, Fan Y, Lang R, Gu F, Guo X, Tang P, Fu L. E-selectin and sialyl Lewis X expression is associated with lymph node metastasis of invasive micropapillary carcinoma of the breast. Int J Surg Pathol. 2010; 18:193–200.
- Liu F, Yang M, Li Z, Guo X, Lin Y, Lang R, Shen B, Pringle G, Zhang X, Fu L. Invasive micropapillary mucinous carcinoma of the breast is associated with poor prognosis. Breast Cancer Res Treat. 2015; 151:443–451.
- Yang YL, Liu BB, Zhang X, Fu L. Invasive micropapillary carcinoma of the breast: an update. Arch Pathol Lab Med. 2016; 140:799–805.
- Lee JL, Streuli CH. Integrins and epithelial cell polarity. J Cell Sci. 2014; 127:3217–3225.
- dos Santos PB, Zanetti JS, Ribeiro-Silva A, Beltrão EI. Beta 1 integrin predicts survival in breast cancer: a clinicopathological and immunohistochemical study. Diagn Pathol. 2012; 7:104–112.
- Jahangiri A, Aghi MK, Carbonell WS. β1 integrin: critical path to antiangiogenic therapy resistance and beyond. Cancer Res. 2014; 74:3–7.
- 16. Schaffner F, Ray AM, Dontenwill M. Integrin alpha5beta1, the fibronectin receptor, as a pertinent therapeutic target in solid tumors. Cancers (Basel). 2013; 5:27–47.
- Weaver VM, Petersen OW, Wang F, Larabell CA, Briand P, Damsky C, Bissell MJ. Reversion of the malignant phenotype of human breast cells in three-dimensional culture and *in vivo* by integrin blocking antibodies. J Cell Biol. 1997; 137:231–245.
- Vahidnezhad H, Youssefian L, Jeddi-Tehrani M, Akhondi MM, Rabbani H, Shokri F, Tabrizi M. Modeling breast acini in tissue culture for detection of malignant phenotype reversion to non-malignant phenotype. Iran Biomed J. 2009; 13:191–198.
- Yu W, Datta A, Leroy P, O'Brien LE, Mak G, Jou TS, Matlin KS, Mostov KE, Zegers MM. Beta1-integrin orients epithelial polarity via Rac1 and laminin. Mol Biol Cell. 2005; 16:433–445.

- Yu W, Shewan AM, Brakeman P, Eastburn DJ, Datta A, Bryant DM, Fan QW, Weiss WA, Zegers MM, Mostov KE. Involvement of RhoA, ROCK I and myosin II in inverted orientation of epithelial polarity. EMBO Rep. 2008; 9:923–929.
- Mack NA, Whalley HJ, Castillo-Lluva S, Malliri A. The diverse roles of Rac signaling in tumorigenesis. Cell Cycle. 2011; 10:1571–1581.
- Iden S, Collard JG. Crosstalk between small GTPases and polarity proteins in cell polarization. Nat Rev Mol cell Biol. 2008; 9:846–859.
- Spiering D, Hodgson L. Dynamics of the Rho-family small GTPases in actin regulation and motility. Cell Adhes Migr. 2011; 5:170–180.
- 24. Huang C, Park CC, Hilsenbeck SG, Ward R, Rimawi MF, Wang YC, Shou J, Bissell MJ, Osborne CK, Schiff R. β1 integrin mediates an alternative survival pathway in breast cancer cells resistant to lapatinib. Breast Cancer Res. 2011; 13:R84.
- Maya-Mendoza A, Bartek J, Jackson DA, Streuli CH. Cellular microenvironment controls the nuclear architecture of breast epithelia through β1-integrin. Cell Cycle. 2016; 15:345–356.
- Wu Y, Guo X, Brandt Y, Hathaway HJ, Hartley RS. Threedimensional collagen represses cyclin E1 via β1 integrin in invasive breast cancer cells. Breast Cancer Res Treat. 2011; 127:397–406.
- Nam JM, Onodera Y, Bissell MJ, Park CC. Breast cancer cells in three dimensional culture display an enhanced radioresponse after coordinate targeting of integrin alpha5beta1 and fibronectin. Cancer Res. 2010; 70:5238–5248.
- Koukoulis GK, Virtanen I, Korhonen M, Laitinen L, Quaranta V, Gould VE. Immunohistochemical localization of integrins in the normal, hyperplastic, and neoplastic breast. Correlations with their functions as receptors and cell adhesion molecules. Am J Pathol. 1991; 139:787–799.
- Liu B, Xiong J, Liu G, Wu J, Wen L, Zhang Q, Zhang C. High expression of Rac1 is correlated with partial reversed cell polarity and poor prognosis in invasive ductal carcinoma of the breast. Tumour Biol. 2017; 39:1010428317710908.
- 30. Reis-Filho JS, Ellis IO. WHO Classification of Tumours of the Breast. Lyon, France: IARC; 2012.
- Janik K, Popeda M, Peciak J, Rosiak K, Smolarz M, Treda C, Rieske P, Stoczynska-Fidelus E, Ksiazkiewicz M. Efficient and simple approach to *in vitro* culture of primary epithelial cancer cells. Biosci Rep. 2016; 36:pii: e00423.
- 32. Hammond ME, Hayes DF, Wolff AC, Mangu PB, Temin S. American Society of Clinical Oncology/College of American Pathologists guideline recommendations for immunohistochemical testing of estrogen and progesterone receptors in breast cancer. J Oncol Pract. 2010;6:195-197.

- Li Z, Dai K, Wang C, Song Y, Gu F, Liu F, Fu L. Expression of polo-like kinase 4 (PLK4) in breast cancer and its response to taxane-based neoadjuvant chemotherapy. J Cancer. 2016; 7:1125–1132.
- Petricevic B, Vrbanec D, Jakic-Razumovic J, Brcic I, Rabic D, Badovinac T, Ozimec E, Bali V. Expression of Toll-like receptor 4 and beta 1 integrin in breast cancer. Med Oncol. 2012; 29:486–494.
- 35. Rozenchan PB, Pasini FS, Roela RA, Katayama ML, Mundim FG, Brentani H, Lyra EC, Brentani MM.

Specific upregulation of RHOA and RAC1 in cancerassociated fibroblasts found at primary tumor and lymph node metastatic sites in breast cancer. Tumour Biol. 2015; 36:9589–9597.

Li YS, Kaneko M, Sakamoto DG, Takeshima Y, Inai K. The reversed apical pattern of MUC1 expression is characteristics of invasive micropapillary carcinoma of the breast. Breast Cancer. 2006; 13:58–63.