

Since January 2020 Elsevier has created a COVID-19 resource centre with free information in English and Mandarin on the novel coronavirus COVID-19. The COVID-19 resource centre is hosted on Elsevier Connect, the company's public news and information website.

Elsevier hereby grants permission to make all its COVID-19-related research that is available on the COVID-19 resource centre - including this research content - immediately available in PubMed Central and other publicly funded repositories, such as the WHO COVID database with rights for unrestricted research re-use and analyses in any form or by any means with acknowledgement of the original source. These permissions are granted for free by Elsevier for as long as the COVID-19 resource centre remains active.

ELSEVIER

Contents lists available at ScienceDirect

# European Journal of Radiology

journal homepage: www.elsevier.com/locate/ejrad



### Correspondence

# Positive conversion of COVID-19 after two consecutive negative RT-PCR results: A role of low-dose



Dear Editor.

We recently reviewed papers on discharged COVID-19 patients with positive RT-PCR re-test [1], and we would like to discuss a role of low-dose CT in discharge decision based on our recent experience regarding the positive conversion of COVID-19 after two consecutive negative RT-PCR results.

Since the initial outbreak of coronavirus disease 19 (COVID-19) in December 2019, increasing numbers of patients have recovered and been discharged. Now is the time to turn our attention not only to diagnosis and treatment, but also to prevention of reactivation. In order to discharge patients from the hospital, most guidelines include no fever for more than 3 days, improvement of symptoms, and two consecutive negative real-time polymerase chain reaction (RT-PCR) test results [2]. However, there have been reports of false-negative RT-PCR results or reconfirmed cases after discontinuation of quarantine [3,4], high-lighting the need to re-evaluate the guidelines for discharge. Also, Dou et al. [1] recently published an article describes serial CT features in discharged COVID-19 patients with positive RT-PCR re-tests, giving us a lesson that follow-up CT after discharge is essential. Accordingly, we would like to introduce a recent case from our hospital.

A 72-year-old woman was diagnosed with COVID-19 using an RT-PCR assay for the severe acute respiratory syndrome coronavirus 2(SARS-CoV-2) via naso- and oropharyngeal swab and was admitted to our hospital. At admission (Day 9 from the initial symptom), low-dose chest CT (LDCT) revealed patchy peripheral ground-glass opacities (GGOs) in the right upper lobe. The patient had a high fever (> 38.3°C)

for five days after hospitalization, and follow-up LDCT revealed progression of the lung lesions. After treatment, the patient's fever and respiratory symptoms resolved. After 3 days without symptoms, two consecutive naso- and oropharyngeal swabs were negative for viral RNA, and opacities on chest radiographs were improving. The patient therefore met the criteria for hospital discharge (absence of fever or symptoms and two negative RT-PCR results) established by the Korea Centers for Disease Control and Prevention [5]; however, follow-up LDCT prior to discharge revealed newly developed multifocal GGOs in the lower lobes, which led to cancelation of discharge. After an additional 6 days, repeat naso- and oropharyngeal swab testing showed positive conversion. With continued treatment, the patient was discharged after two consecutive negative RT-PCR results and near complete resolution of her previous pneumonia without new lesions on LDCT (Fig. 1).

This case indicates that it is advisable to reconsider discharging patients with COVID-19 pneumonia whose radiologic manifestations and PCR results are mismatched. With regard to recently identified reactivation of COVID-19, use of LDCT as an ancillary diagnostic tool may reduce possible disease spread and improve our understanding of the pathophysiology of conversion of previously negative RT-PCR results to positive after discontinuation of quarantine.

## Transparency document

The Transparency document associated with this article can be found in the online version.

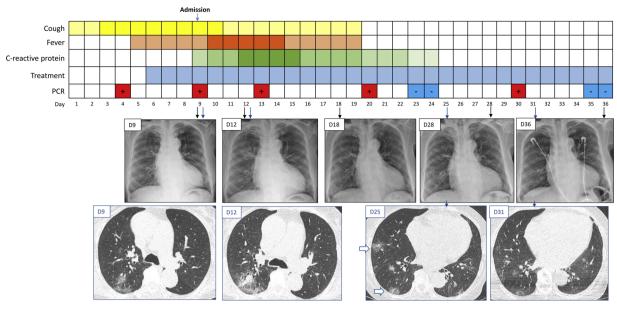

**Fig. 1.** Clinical and radiologic courses of a 72-year-old patient with COVID-19 with positive conversion of RT-PCR. The patient's low-dose chest CT identified newly developed lesions after two consecutive negative PCR results (Day 23, 24), which may have indicated reactivation of the disease. Repetition of the PCR test on Day 30 indicated positive conversion. After continued treatment, both radiologic and PCR results were negative on Days 35 and 36.

The depth of shading in the squares indicates the severity of fever and C-reactive protein concentration as follows: fever was categorized as low-grade fever

The depth of shading in the squares indicates the severity of fever and C-reactive protein concentration as follows: fever was categorized as low-grade fever (37.5–38.2°C), or high-grade fever (> 38.3°C); C-reactive protein elevation was categorized as < 1, 1–4.9, 5–9.9,  $\geq$  10 mg/dL. Lopinavir/ritonavir and hydroxy-chloroquine were used as treatments. PCR = polymerase chain reaction.

#### References

- [1] P. Dou, S. Zhang, C. Wang, et al., Serial CT features in discharged COVID-19 patients with positive RT-PCR re-test, Eur. J. Radiol. 127 (June) (2020) 109010, https://doi. org/10.1016/j.ejrad.2020.109010 [Epub ahead of print].
- [2] European Centre for Disease Prevention and Control, Novel Coronavirus (SARS-CoV-2) Discharge Criteria for Confirmed COVID-19 Cases, (2020) https://www.ecdc.europa.eu/sites/default/files/documents/COVID-19-Discharge-criteria.pdf.
- [3] H. Han, Q. Luo, F. Mo, L. Long, W. Zheng, SARS-CoV-2 RNA more readily detected in induced sputum than in throat swabs of convalescent COVID-19 patients, Lancet Infect. Dis. 12 (March) (2020), https://doi.org/10.1016/s1473-3099(20)30174-2 [Epub ahead of print].
- [4] L. Lan, D. Xu, G. Ye, et al., Positive RT-PCR test results in patients recovered from COVID-19, JAMA 27 (February) (2020), https://doi.org/10.1001/jama.2020.2783 [Epub ahead of print].
- [5] Korea Center for Disease Control & Prevention, Updates on 2019 Novel Coronavirus: for Press Release, (2020) https://www.cdc.go.kr/board/board.es?mid = a30402000000&bid = 0030.

Kum Ju Chae, Gong Yong Jin\* Department of Radiology, Research Institute of Clinical Medicine of Jeonbuk

National University-Biomedical Research Institute of Jeonbuk National
University Hospital, Jeonju, South Korea

E-mail address: gyjin@jbnu.ac.kr (G.Y. Jin).

Chang-Seop Lee, Heung Bum Lee

Department of Internal Medicine, Research Institute of Clinical Medicine of Jeonbuk National University-Biomedical Research Institute of Jeonbuk National University Hospital, Jeonju, South Korea

Ju-Hyung Lee, Keun-Sang Kwon

Department of Preventive Medicine, Research Institute of Clinical Medicine of Jeonbuk National University-Biomedical Research Institute of Jeonbuk National University Hospital, Jeonju, South Korea

<sup>\*</sup> Corresponding author.