

Mepolizumab as the first targeted treatment for eosinophilic granulomatosis with polyangiitis: a review of current evidence and potential place in therapy

Paola Faverio^{1,2}
Giulia Bonaiti^{1,2}
Francesco Bini³
Adriano Vaghi³
Alberto Pesci^{1,2}

¹School of Medicine and Surgery, University of Milano-Bicocca, Monza, Italy; ²Respiratory Unit, San Gerardo Hospital, ASST di Monza, Monza, Italy; ³ASST-Rhodense, UOC Pneumologia, Garbagnate Milanese, Milan, Italy

Abstract: Mepolizumab is an anti-interleukin-5 (IL-5) humanized monoclonal antibody that binds to free IL-5. It induces bone marrow eosinophil maturation arrest and decreases eosinophil progenitors and subsequent maturation in the blood and bronchial mucosa. Its use has been extensively studied in severe eosinophilic asthma at a dose of 100 mg subcutaneously (SC) every 4 weeks and, more recently, in other hypereosinophilic syndromes. Eosinophilic granulomatosis with polyangiitis (EGPA) is an eosinophilic vasculitis that may involve multiple organs. Characteristic clinical manifestations are asthma, sinusitis, transient pulmonary infiltrates and neuropathy. Among the numerous pathways involved in the pathogenesis of EGPA, the Th-2 phenotype has a main role, as suggested by the prominence of the asthmatic component, in triggering the release of key cytokines for the activation, maturation and survival of eosinophils. In particular, IL-5 is highly increased in active EGPA and its inhibition can represent a potential therapeutic target. In this scenario, mepolizumab may play a therapeutic role. After some positive preliminary observations on the use of mepolizumab in small case series of EGPA patients with refractory or relapsing disease despite standard of care treatment, a randomized controlled trial was published in 2017. Mepolizumab at a dose of 300 mg administered by SC injection every 4 weeks proved effective in prolonging the period of remission of the disease, allowing for reduced steroid use. The positive results of this study, which met both of the primary endpoints, led to the approval in the USA of mepolizumab in adult patients with EGPA by the Food and Drug Administration in 2017. Therefore, mepolizumab can be officially considered as an add-on therapy with steroid-sparing effect in cases of relapsing or refractory EGPA. However, the most appropriate dose and duration of therapy still need to be determined. Future studies on larger multinational populations with prolonged follow-up are warranted.

Keywords: mepolizumab, eosinophilic granulomatosis with polyangiitis, Churg–Strauss syndrome

Introduction

Mepolizumab has recently been proposed as an anti-interleukin-5 (IL-5) agent for the treatment of severe eosinophilic asthma.¹ However, its use has been explored in other diseases that share some pathogenic mechanisms with eosinophilic asthma, including eosinophilic granulomatosis with polyangiitis (EGPA), with interesting results.²

The aim of this review is to evaluate the rationale and the current evidence on the use of mepolizumab in EGPA.

Correspondence: Paola Faverio
Respiratory Unit, San Gerardo Hospital,
ASST di Monza, Via Pergolesi 33, 20900,
Monza, Italy
Tel +39 338 218 5092
Fax +39 039 233 6660
Email paola.faverio@unimib.it

A search of relevant medical literature in the English language was conducted in Medline/PubMed, EMBASE, Cochrane and ClinicalTrials.gov databases, including observational and interventional studies, up to June 2018. Keywords used to perform the research were MEPOLIZUMAB AND (EGPA OR Eosinophilic Granulomatosis with Polyangiitis OR Churg–Strauss OR vasculitis OR hypereosinophilic syndrome OR HES OR asthma) or PATHOGENESIS AND (EGPA OR Eosinophilic Granulomatosis with Polyangiitis OR Churg–Strauss). Studies targeting children, and editorials, narrative and conference abstracts, were excluded.

From Churg–Strauss syndrome to EGPA

EGPA was first described in 1951 by J. Churg and L. Strauss as a form of disseminated necrotizing vasculitis with extravascular granulomas that occurred exclusively among patients with asthma and tissue eosinophilia.³ Initially it was called “allergic angiitis with granulomatosis”, as the histology seen in the first patients showed a necrotizing vasculitis, eosinophilic infiltrates in tissues and granulomas. However, since it is rare to identify the three lesions in the same patient, the diagnosis of EGPA is based primarily on clinical parameters. In 1984, Lanham et al proposed three diagnostic criteria that allowed the diagnosis of EGPA from a clinical point of view.⁴ They proposed that patients with EGPA should be characterized by the presence of asthma, eosinophilia and vasculitic involvement of two or more organs. However, this clinical definition has been criticized over time for several reasons: first of all, asthma can follow and not precede the vasculitic phase; secondly, eosinophilia can sometimes fluctuate and disappear, both spontaneously

and after corticosteroid treatment; and, finally, vasculitis may be difficult to confirm, despite some typical clinical manifestations, without a biopsy. Therefore, specific diagnostic criteria changed from the first observations to most recent consensus conferences (Table 1).^{4–6} Despite being the most commonly used, the criteria proposed by the American College of Rheumatology (ACR) in 1990 were developed not for diagnostic purposes but for classification, and should thus be used only in the presence of histologically proven vasculitis, otherwise they lose specificity and sensitivity.⁷ Since the histological diagnosis of vasculitis is not possible in all patients, for example when the severity of the disease does not allow the execution of a biopsy, Watts et al proposed and validated an algorithm for the diagnosis and classification of anti-neutrophil cytoplasm antibody (ANCA)-associated vasculitis (Table 1).⁶

In their original description in 1951, Churg and Strauss reported 13 cases that had been labeled as polyarteritis nodosa.³ The authors, using the histological criteria of necrotizing vasculitis, tissue infiltration from eosinophils and extravascular granulomas, reclassified these cases in the new clinical entity that we are considering.³ The first International Chapel Hill Consensus Conference (CHCC) on the nomenclature of systemic vasculitis in 1994 defined EGPA as “a granulomatous type inflammation rich in eosinophils involving the respiratory tract, associated with necrotizing vasculitis affecting small and medium-sized vessels, asthma and eosinophilia”.⁸

The revised International CHCC in 2012 recommended replacing the eponymous “Churg–Strauss angiitis” with “eosinophilic granulomatosis with polyangiitis (EGPA)”, with the aim of focusing on the histopathology of the disease.⁹

Table 1 Evolution of diagnostic criteria for EGPA

Churg and Strauss (1951) ³	Lanham et al (1984) ⁴	ACR (1990) (≥4 of the following) ^{5,a}	Watts et al (2007) proposed diagnostic algorithm ⁶
Asthma; eosinophilia; vasculitis; extravascular granulomas; fibrinoid necrosis	Asthma; eosinophilia >1,500 cells/μL; vasculitis with involvement of at least two extrapulmonary organs	Asthma; eosinophilia >10% of total white blood cell count; mononeuropathy or polyneuropathy; pathological alterations to paranasal sinuses; migrating or transient pulmonary infiltrates; biopsy containing a blood vessel with extravascular eosinophils	Signs and symptoms compatible with vasculitis (if histologically proven vasculitis) or characteristic of vasculitis (in absence of histologically proven vasculitis) At least one of the following: histologically proven vasculitis (including necrotizing glomerulonephritis) and/or granulomas; positivity of p-ANCA or c-ANCA; specific investigations suggestive for vasculitis or granulomas; eosinophilia >1,500 cells/μL or >10%; absence of other diagnoses that may explain signs and symptoms, including infections, neoplasms, drug-induced conditions, secondary vasculitis (eg, associated with systemic lupus erythematosus), Behçet’s disease, Takayasu’s arteritis, giant cell arteritis, Kawasaki disease, Henoch–Schönlein purpura, sarcoidosis, and diseases that mimic vasculitis (eg, atrial myxoma) In patients who comply with the aforementioned criteria, the concomitant presence of ACR or Lanham criteria allows the diagnosis of EGPA

Note: ^aTo be used only in the presence of histologically proven vasculitis.

Abbreviations: ACR, American College of Rheumatology; c-ANCA, cytoplasmic anti-neutrophil cytoplasm antibody; EGPA, eosinophilic granulomatosis with polyangiitis; p-ANCA, perinuclear anti-neutrophil cytoplasm antibody.

Despite proposing the same diagnostic criteria as the ACR in 1990,⁵ the 2012 CHCC reported for the first time the presence of ANCA in EGPA, particularly in patients with glomerulonephritis.⁹

Our knowledge of EGPA has recently improved. ANCA have been found in a significant proportion of EGPA patients (30%–40%),^{10,11} and EGPA has therefore been included in the spectrum of ANCA-associated vasculitis (AAV) together with granulomatosis with polyangiitis (GPA), formerly Wegener's granulomatosis, and microscopic polyangiitis (MPA).⁸ In EGPA, ANCA typically show a perinuclear fluorescence labeling pattern (p-ANCA) at immunofluorescence, associated with elevated neutrophil myeloperoxidase (MPO) antibodies on enzyme-linked immunosorbent assay (ELISA) analysis. The clinical presentation of ANCA-positive patients differs significantly from that of ANCA-negative patients, since in the former, vasculitic symptoms, such as glomerulonephritis, mononeuritis and alveolar hemorrhage, are more frequent, while in the latter, cardiomyopathy prevails.^{11–13} This observation led to the hypothesis that EGPA could be divided into different clinical and pathophysiological subtypes, which would also imply a different pharmacological management. However, this remains a hypothesis to be explored.¹⁴

EGPA is the least common among AAVs and may affect virtually any organ, but is often of a phasic nature. Classically, EGPA develops in three sequential phases: prodromal phase, eosinophilic phase and vasculitic phase.¹⁵ These phases often overlap and are rarely clearly distinguishable. Most patients report non-specific constitutional symptoms in the course of the disease. These include fever, fatigue, arthralgia and weight loss. Some patients also develop respiratory and cardiovascular involvement, followed by peripheral neurological and cutaneous manifestations.⁸ EGPA is a disease that has a borderline classification among primary systemic vasculitis⁹ and hypereosinophilic disorders.^{4,16} Within this dual categorization, EGPA is classified among the vasculitis of small vessels and hypereosinophilic syndromes (HES).⁴ Both inflammation of the vessels and eosinophilic proliferation are thought to contribute to organ damage, but clinical presentations are heterogeneous and the respective roles of vasculitis and hypereosinophilia in the disease course are not well understood. More commonly, the diagnosis of EGPA is based on the onset of vasculitic manifestations (such as the appearance of multiple mononeuritis, purpura and glomerulonephritis) and eosinophilia, in a patient who previously suffered from asthma. However, some patients can develop either asthma or eosinophilia at the same time as the vasculitis and sometimes even, albeit rarely, only in the

weeks following its onset.¹⁷ More rarely (in less than 10% of cases), asthma may not be present.^{10,18}

EGPA pathogenesis: what do we know?

The pathogenesis of EGPA is not completely clear. The disease is probably the result of complex interactions in which genetic and environmental factors lead to an inflammatory response whose main actors are eosinophils and T and B lymphocytes.¹⁴ Although most cases of EGPA are idiopathic, some possible triggers have been identified; in particular, some immunogenic factors may confer greater susceptibility to the development of the disease. The association between EGPA and major histocompatibility complex (human leukocyte antigen [HLA]), particularly HLA-DRB1 04 and 07, and with HLA-DRB4, has been widely demonstrated.^{19–21} The HLA class II restriction repertoire suggests a strong activation by CD4⁺ T lymphocytes, probably triggered by allergens or antigens. This is not the only clue indicating that activation of T lymphocytes plays an important role in the pathogenesis of EGPA. They are present in most organic lesions and are the main component in some of them, such as in peripheral neuropathy. Furthermore, serum T-cell activation markers, such as IL-2r, are increased during the active phase of the disease.²² T-cell receptors show a limited repertoire suggesting an oligoclonal expansion, which is in line with the hypothesis of an antigen-driven disease.²³

Various environmental factors have been involved in the development of EGPA. These include infectious agents (eg, *Actinomyces*), drugs (eg, sulfonamides, macrolides, quinine and carbamazepine), vaccinations and, in one report, silicate exposure.^{24–30} However, different studies have already demonstrated the safety of vaccines during the course of systemic inflammatory diseases including EGPA.³¹ The onset of EGPA has also been associated with the use of anti-asthmatic drugs, particularly leukotriene receptor inhibitors, including montelukast and zafirlukast, and, more recently, the use of omalizumab, an anti-IgE monoclonal antibody for the treatment of severe asthma.^{32–35} Nevertheless, it is now believed that these drugs do not cause EGPA but rather, since they allow a better control of asthma, permit a reduction or suspension of systemic steroids, which would lead to the unblinding of EGPA that was already present but maintained at a subclinical level.³⁶

EGPA is a disease mediated mainly by the Th-2 response, as suggested by the prominence of the asthmatic and eosinophilic components.³⁷ This enhanced Th-2 response is also favored by high circulating levels of IL-25, which have been found to be related to EGPA activity phases.³⁸ The pathophysiology of EGPA is summarized in Figure 1.

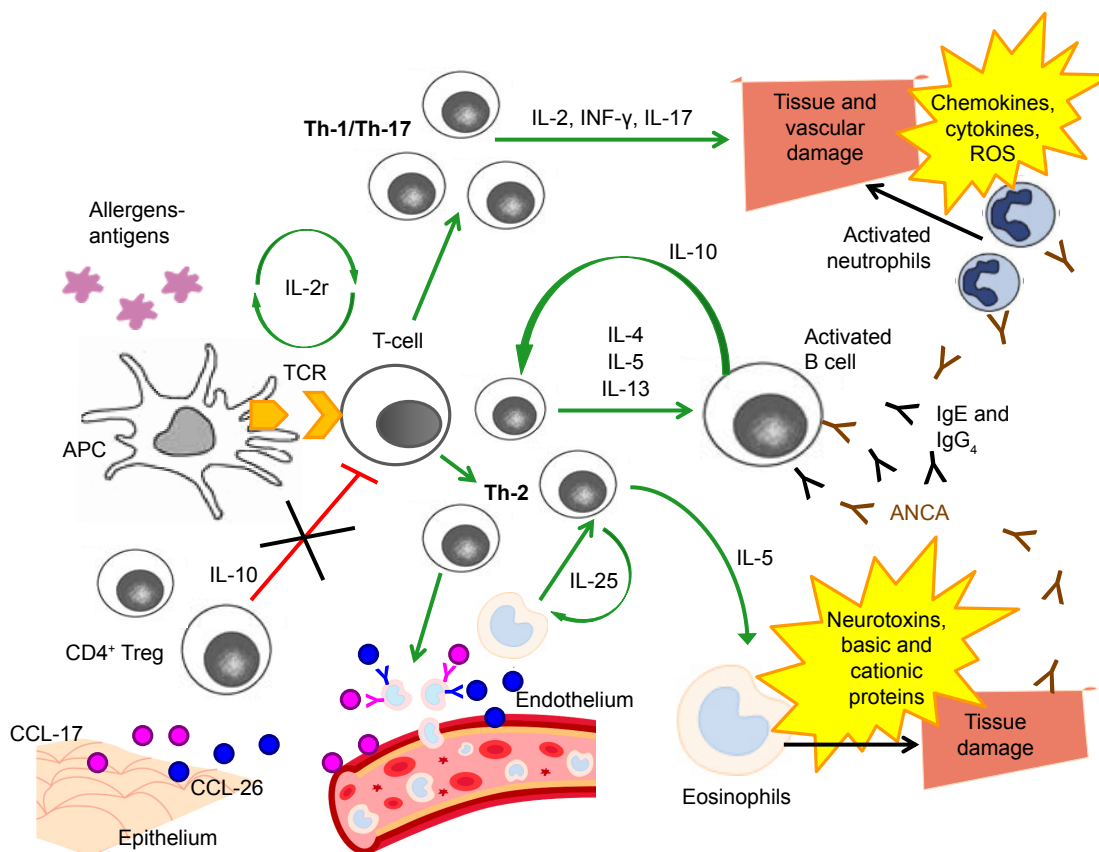

Figure 1 Pathophysiology of EGPA.

Abbreviations: ANCA, anti-neutrophil cytoplasm antibody; APC, antigen-presenting cell; CCL-17, chemokine 17; CCL-26, eotaxin-3; EGPA, eosinophilic granulomatosis with polyangiitis; INF- γ , interferon- γ ; ROS, reactive oxygen species; TCR, T-cell receptor.

The activated Th-2 phenotype triggers the release of key cytokines for the activation, maturation and survival of eosinophils, such as IL-4, IL-5 and IL-13.^{39,40} In particular, IL-5 is highly increased in active EGPA and its inhibition can represent a potential therapeutic target.^{41–43} High eosinophil levels are an integral part of the diagnosis of EGPA, and have a cytotoxic and pro-coagulant effect that may cause the development of cardiovascular and cerebrovascular complications in patients with any type of hypereosinophilic syndrome, including EGPA.^{14,44–47} Eosinophil products, including basic and cationic proteins and neurotoxins, are cytotoxic and can induce direct damage to the tissues.⁴⁸ Furthermore, eosinophils, despite being considered effector cells, may also act as immunoregulatory cells.¹⁴ There is probably an additive cross-talk between T lymphocytes and eosinophils: high concentrations of IL-25, mainly produced by eosinophils and detected in serum from EGPA patients, induce T cells to produce cytokines that stimulate the Th-2 and eosinophilic response, resulting in a positive feedback mechanism.⁴⁹

Together with IL-5 and IL-25, IL-10 is an important molecule for the activation of the Th-2 pathway: the presence

of a single-nucleotide polymorphism (SNP) of the gene that codes for IL-10, in patients with EGPA who are ANCA negative, is associated with the IL10.2 haplotype of the IL-10 promoter gene, a condition that leads to an increase in IL-10 production.⁵⁰ The increase in IL-10 leads to a greater Th-2 response and an increase in IgG₄ levels. In particular, the IgG₄ antibody level can be measured in the serum of patients with active disease and correlates with both the number of affected organs and the phase of disease activity.⁵¹ Serum IgG₄ levels and the IgG₄/IgG ratio are increased in patients with active EGPA, compared to healthy individuals, people with GPA and asthmatic patients.

However, clinical manifestations of EGPA cannot be explained only through an increased Th-2 response.⁵² Endothelial and epithelial cells can also amplify the immune response by producing chemokines, such as eotaxin-3 (CCL-26) and chemokine-17 (CCL-17), which attract eosinophils and determine the chemotaxis to the sites of inflammation.^{14,41,48} Eotaxin-3 is elevated in serum samples from active EGPA patients and significantly correlates with eosinophil count, total IgE and acute-phase parameters.^{39,53}

Furthermore, Th-1- and Th-17-type immune responses and the regulatory T cells (Tregs) also play a role in the pathogenesis of EGPA.^{38,54} Reduced levels of CD4⁺ Tregs, which have a protective role towards the development of autoimmune diseases, were observed in patients with EGPA,^{52,55,56} and the percentages of circulating Tregs were lower during the phases of disease activity compared to the phases of quiescence.^{14,54} T lymphocytes from patients with EGPA produce, after stimulation *in vitro*, a large amount of interferon-gamma (IFN- γ), which increases the Th-1-type immune response, suggesting a link between humoral and cell-mediated immunity and eosinophils.⁵⁷

The interconnection between eosinophils and lymphocytes is well exemplified in granulomas, the most specific EGPA anatomopathological lesions, which consist of a nucleus of necrotic eosinophilic material surrounded by lymphocytes arranged to form a wall associated with multinucleated giant epithelioid cells.^{3,8}

Finally, ANCA also have a role in the pathogenesis, as well as in the diagnosis, of EGPA. The endothelial damage induced by these autoantibodies, together with the infiltration of eosinophils, is one of the most important mechanisms underlying the histological damage typical of the disease. The pathogenic effects of anti-MPO ANCA are primarily related to their ability to cause neutrophil activation, degranulation with release of cytoplasmic granules, containing reactive oxygen species, cytokines, chemokines and adhesion molecules, and subsequent vascular damage.^{58,59}

Rationale for using mepolizumab in EGPA

Mepolizumab is an anti-IL-5 humanized monoclonal antibody that binds to free IL-5 with high specificity and affinity, thus preventing the association between IL-5 and IL-5 receptors on the surface of eosinophils and basophils.¹ It induces bone marrow eosinophil maturation arrest and decreases eosinophil progenitors and subsequent maturation in the blood and bronchial mucosa.

Mepolizumab has been extensively used in asthmatic patients. Since 2003, numerous trials have been published on the use of mepolizumab in different types of asthma, from mild-to-moderate to steroid-dependent and severe eosinophilic asthma. Although studies in non-severe asthmatics did not show an improvement in symptoms and pulmonary function tests (PFTs), only a reduction in plasma and airway eosinophils,^{60–62} trials on severe eosinophilic asthmatics showed a reduction in the number of exacerbations and an improvement in quality of life and PFTs, besides a glucocorticoid-sparing effect.^{63–68} Preferred

doses of mepolizumab were 750 mg intravenously (IV) every 4 weeks or 100 mg subcutaneously (SC) every 4 weeks. Subcutaneous preparation is currently the recommended method of administration, based on studies that showed higher serum levels of immunoglobulins when administered SC compared with IV infusion.⁶⁹ The safety profile of mepolizumab also seems good. Based on the aforementioned trials and on post-marketing surveillance, the risk of anaphylaxis was estimated to be below 1%, while the most commonly reported adverse events included headache (17%–20%), pharyngolaryngeal pain (14%–17%), nasal ulceration and somnolence.⁷⁰ Injection-site reactions were more frequent in the SC (9%) than in the IV forms or placebo (3%).⁶⁷

On the basis of the positive results reported on severe eosinophilic asthma, mepolizumab use has been extended to eosinophilic chronic obstructive pulmonary disease (COPD) and HES.^{71,72}

In the first case, a pilot study on 18 COPD patients with sputum eosinophilia showed in the mepolizumab group a significant reduction of plasma and sputum eosinophils and a trend towards improvement in PFTs and quality of life questionnaires compared to placebo.⁷¹ However, there was no statistically significant difference in the number of exacerbations during the 6-month study period. In contrast, in the study by Pavord et al on 462 patients with COPD and eosinophilic phenotype, mepolizumab at a dose of 100 mg SC was associated with a lower annual rate of moderate or severe exacerbations than placebo.⁷²

In the second case, preliminary studies with mepolizumab proved effective in reducing peripheral eosinophil counts in patients with different HESs, regardless of baseline IL-5.^{73–75} HESs are mainly treated with long-term corticosteroids, and therefore the development of steroid-related side effects and refractoriness to usual medication may occur. To address these issues, mepolizumab has been considered as possible steroid-sparing agent or second line therapy. Rothenberg et al demonstrated that mepolizumab was well tolerated and significantly reduced steroid dosing, with maintenance of clinical stability in non-EGPA FIP1L1 PDGFRA2-negative HES.⁷⁶ The long-term positive outcomes and safety of mepolizumab in HES have also been confirmed by more recent studies.^{77,78}

The experience with the aforementioned hypereosinophilic diseases and the pathogenesis of EGPA, which involves eosinophils and their degranulation products, including IL-5, provide a rational approach to the use of mepolizumab in EGPA.

Mepolizumab in EGPA: current available evidence

The first case of successful use of mepolizumab in EGPA was reported in 2010.⁷⁹ A young woman affected by EGPA with a history of lung and cardiac involvement, who experienced disease relapse and adverse events despite treatment with multiple drugs (systemic steroids, methotrexate, IFN- α , cyclophosphamide, IV immunoglobulin, azathioprine and etoposide), was treated with mepolizumab 750 mg IV monthly. After 1 month, she achieved complete control of asthma symptoms and normalization of eosinophilic count and, after 2 months, regression of lung opacities. EGPA activity, which relapsed after mepolizumab discontinuation, was controlled after reinitiation of monthly mepolizumab infusion and low-dose steroids.⁷⁹

After this first successful report, other studies on mepolizumab application in EGPA were conducted, as summarized in Table 2.^{43,80–82}

In an open-label pilot study conducted on seven EGPA patients under chronic corticosteroid treatment, mepolizumab (four monthly doses of 750 mg IV) was well tolerated, did not show any severe adverse events and allowed significant steroid tapering in all patients.⁸² However, clinical markers of disease such as PFTs, fractional exhaled nitric oxide (FeNO) and the Birmingham Vasculitis Activity Score (BVAS) did not significantly change during treatment. After mepolizumab discontinuation, EGPA manifestations recurred.

Positive clinical results were found in another small uncontrolled study performed in refractory or relapsing EGPA despite treatment with immunosuppressants and glucocorticoids at a dose ≥ 12.5 mg per day.⁴³ Mepolizumab (administered in nine monthly doses of 750 mg IV) led to disease remission in eight out of ten patients. In this study, remission was defined as a negative BVAS and the need for a maintenance steroid dose of ≤ 7.5 mg per day. As in the aforementioned study, after mepolizumab discontinuation and switching to methotrexate maintenance therapy, seven relapses occurred.⁴³ These results led the authors to consider the use of mepolizumab not only during the induction of disease remission but also as prolonged maintenance therapy to avoid relapses.

After these preliminary promising results, a double-blind randomized controlled trial (RCT) was conducted in 2017 to evaluate the efficacy and safety of mepolizumab in refractory or relapsing EGPA.⁸¹ In this study, 136 patients were randomly assigned to receive mepolizumab vs placebo, in addition to standard of care, over a period of 52 weeks and then followed up for 8 weeks. Differently from the previously cited studies, mepolizumab was administered SC every 4 weeks at

Table 2 Summary of the main observational studies and RCTs on the use of mepolizumab in EGPA

First author, journal, year	Trial	Aim	Design, study groups	Inclusion/exclusion criteria	Outcome measure	Main results	Conclusion	Strengths/limitations/notes
Wechsler, NEJM, 2017 ⁸¹	Double-blind RCT to investigate the efficacy and safety of mepolizumab in the treatment of EGPA in subjects receiving SOC therapy	To investigate the efficacy and safety of mepolizumab vs placebo as add-on therapy in relapsing or refractory EGPA	Multicenter (31 sites), double-blind RCT (1:1 mepolizumab 300 mg SC vs placebo)	Incl: > 18 years, relapsing or refractory EGPA, stable dose GC (≥ 7.5 to ≤ 50.0 mg/day, \pm additional immunosuppressive therapy). Excl: GPA, microscopic polyangiitis, organ-threatening or life-threatening EGPA within 3 months before screening	Two primary efficacy endpoints: total accrued weeks of remission and proportion of pts who had remission at both weeks 36 and 48. Secondary endpoints: proportion of pts who had remission within the first 24 weeks and continued to have remission until week 52; time to first relapse; proportions of pts with an average GC dose of 0 mg/day,	136 pts included. Two primary endpoints met. Mepolizumab led to more accrued weeks of remission than placebo (28% vs 3% of pts had ≥ 24 weeks of accrued remission; $P < 0.001$) and a higher % of pts in remission at both weeks 36 and 48 (32% vs 3%, $P < 0.001$). Remission did not occur in 47% of pts in mepolizumab group vs 81% in placebo group.	Approximately half the pts (53%) with relapsing or refractory EGPA treated with mepolizumab had clinically relevant improvements in the rates of remission and relapse, which allowed for reduced GC use. This suggests that not all pts have the same benefit from mepolizumab	This is the first RCT conducted to evaluate the efficacy of mepolizumab in relapsing or refractory EGPA. These results contributed to FDA approval of mepolizumab in EGPA

<p>Moosig, Ann Intern Med, 2011⁴³</p>	<p>Phase 2, single-center open-label, prospective trial to evaluate the efficacy and safety of mepolizumab for pts with refractory or relapsing CSS (MEPOCHUSS)</p>	<p>To evaluate mepolizumab for remission induction in relapsing and refractory EGPA</p>	<p>Single-center, phase 2, uncontrolled trial. Design: after stopping immunosuppressant therapy, pts received mepolizumab (9 monthly infusions, 750 mg IV) and then switched to methotrexate 0.3 mg/kg per week for maintenance</p>	<p>Incl: active refractory or relapsing active EGPA (BVAS >3) despite treatment with immunosuppressants + GC ≥12.5 mg/dL</p>	<p>Primary endpoint: remission at week 32 (BVAS =0 and GC dose <7.5 mg/day). Further outcome measures: BVAS, Vasculitis Damage Index, Disease Extent Index, GC dose, eosinophil counts, adverse events</p>	<p>The annualized relapse rate was 1.14 in the mepolizumab group vs 2.27 in the placebo group ($P<0.001$). 44% of pts in the mepolizumab group vs 7% in the placebo group had an average GC dose ≤4 mg/day during weeks 48–52 ($P<0.001$)</p> <p>Out of 10 pts, 8 reached the primary endpoint. The daily GC dose was reduced in all pts (median 19 mg at baseline vs 4 mg at week 32; $P=0.006$). After switching to methotrexate maintenance therapy, 2 major relapses and 5 minor relapses occurred over a median follow-up of 10 months</p>	<p>Mepolizumab allowed GC reduction over the course of the disease in most pts, with no relapses during the active 9-month treatment phase. The safety profile of mepolizumab was good</p> <p>In the study by Herrmann et al,⁸⁰ in 9 out of 10 pts from the original cohort an extended follow-up of 22 months was performed. At the end of follow-up, 3 out of 9 pts were still in remission. During follow-up, another 4 relapses occurred. ECP levels correlated more strongly with the BVAS ($P<0.0001$) than eosinophil counts ($P<0.0001$)</p>
<p>Kim, J Allergy Clin Immunol, 2010⁸²</p>	<p>Mepolizumab as a steroid-sparing treatment option in CSS</p>	<p>To assess whether mepolizumab safely decreases EGPA disease activity and allows GC tapering</p>	<p>Open-label pilot study. Treatment phase: mepolizumab (4 monthly 750 mg IV doses); GC dose tapering began 2 weeks after the initial infusion and continued every 2 weeks. Subsequent washout phase (4 weeks) and safety monitoring phase (20 weeks)</p>	<p>Incl: EGPA (ACR criteria) in stable dose ≥10 mg prednisone (or equivalent) daily. Adjunct therapies at stable dose. Excl: non-EGPA hyper eosinophilic syndrome, GPA</p>	<p>Primary outcome: assessment of adverse events and lowest prednisone dose achieved at the end of the treatment phase</p>	<p>Out of 7 pts, none showed severe adverse events. Mean dose of prednisone was 12.9 mg/day at baseline and 4.6 mg/day at week 16 ($P=0.0001$). Mean GC dose at washout phase (week 24) was 5 mg/day (61% decrease compared to baseline, $P=0.02$) and at study end (week 40) 15 mg/day. Other clinical markers of activity (FEV₁, PEF, FeNO, BVAS, CRP, ESR) did not change significantly</p>	<p>Mepolizumab effectively allowed GC tapering. On cessation of mepolizumab, EGPA manifestation recurred, necessitating steroid bursts</p>

Abbreviations: ACR, American College of Rheumatology; BVAS, Birmingham Vasculitis Activity Score; CRP, C-reactive protein; CSS, Churg–Strauss syndrome; ECP, eosinophil cationic protein; EGPA, eosinophilic granulomatosis with polyangiitis; ESR, erythrocyte sedimentation rate; Excl, exclusion criteria; FDA, Food and Drug Administration; FeNO, fraction of exhaled nitric oxide; FEV₁, forced expiratory volume in 1 second; GC, glucocorticoid; GPA, granulomatosis with polyangiitis; Incl, inclusion criteria; IV, intravenous; PEF, peak expiratory flow; pts, patients; RCT, randomized controlled trial; SC, subcutaneous; SOC, standard of care.

a dose of 300 mg (three times the approved dose for severe eosinophilic asthma). The decision to use this dose was based on prior trials on mepolizumab in severe eosinophilic asthma.⁶⁶ Pavord et al tested different mepolizumab IV doses and observed that 250 mg had similar efficacy to 750 mg, but greater efficacy than 75 mg in reducing plasma eosinophils in severe asthmatic patients.⁶⁶ Based on this observation and drug absolute bioavailability, Wechsler et al found that mepolizumab 300 mg SC was equivalent to 250 mg IV and thus chose this dose for their study on EGPA.⁸¹ Primary endpoints of this study were the accrued weeks of remission and the proportion of patients who had remission at both weeks 36 and 48. Remission was defined as a BVAS of 0 and a daily dose of systemic steroid of ≤ 4 mg over the 52-week period. The trial met both of the primary efficacy endpoints: 28% of patients treated with mepolizumab achieved remission for an accrued time of at least 24 weeks, compared to 3% of those in the placebo group ($P < 0.001$), and 32% of patients in the mepolizumab group had remission at both weeks 36 and 48, compared to 3% in the placebo group ($P < 0.001$). Almost half of the patients (47%) in the treatment group did not achieve remission, compared to 81% of those in the placebo group. This first RCT showed the effectiveness of mepolizumab in maintaining remission until the end of the study and in prolonging the time to first major relapse compared to placebo, with a safety profile similar to that seen in other studies. The most frequent adverse events reported in the study by Wechsler et al were headache (32% in mepolizumab vs 18% in the placebo group), arthralgia (22% vs 18% in the mepolizumab and placebo groups, respectively), nasopharyngitis and upper respiratory tract infections.⁸¹ Therefore, mepolizumab can be considered as an add-on therapy with steroid-sparing effect in cases of relapsing or refractory EGPA. In the USA, these results paved the way in 2017 to the Food and Drug Administration (FDA) approval of mepolizumab in adult patients affected by EGPA, at the dose of 300 mg administered by SC injection every 4 weeks. An observational prospective study has also been planned to collect real-life information about the safety and effectiveness of long-term mepolizumab ([ClinicalTrials.gov](https://clinicaltrials.gov/ct2/show/study/NCT03557060) identifier: NCT03557060). Time to EGPA remission and recurrences will be evaluated over a 2-year period. Furthermore, a long-term access program to open-label mepolizumab for patients who participated in the previous RCT and who required a dose of prednisone greater than 5 mg per day is ongoing ([ClinicalTrials.gov](https://clinicaltrials.gov/ct2/show/study/NCT03298061) identifier: NCT03298061).

The results presented by Wechsler et al⁸¹ give rise to a series of considerations. Differently from the two pilot studies

previously cited,^{43,82} in which remission was achieved in the great majority of patients, almost half of the patients had a relapse during the study period, indicating that non-Th-2- and non-eosinophil-driven pathways are probably involved in the relapses of the disease. As explained in an earlier section (EGPA pathogenesis: what do we know?), EGPA is a complex disease and mepolizumab may have a role in only a limited number of pathogenic pathways. In this scenario, an attempt is being made to identify the disease phenotypes that are more likely to respond to mepolizumab. Wechsler et al tried to evaluate the role of mepolizumab in different subgroups of patients and found that its efficacy was greater in patients with an absolute eosinophil count greater than 150 cells/mm³ at baseline, while patients with a lower value of eosinophils did not receive a significant benefit from treatment.⁸¹ This finding may also partly explain the higher remission rate in the pilot study by Moosig et al.⁴³ Patients in the pilot study had a mean absolute eosinophil count of 537 cells/mm³ compared with a mean absolute eosinophil count in the RCT of 170 cells/mm³. Wechsler et al also tried to divide the study population according to ANCA positivity; however, only a minority of patients (10%) were ANCA positive at baseline, which did not allow them to perform subanalysis on this variable. As underlined by Roufosse, the small sample size also precluded the analysis of mepolizumab efficacy according to the different subtypes of EGPA disease (vasculitic phase characterized by ANCA positivity, alveolar hemorrhage and palpable purpura vs eosinophilic phase characterized by asthma, marked blood eosinophilia, pulmonary infiltrates and sinonasal abnormalities).⁸⁵ Future studies aimed at finding biomarkers that allow identification of patients in whom mepolizumab can play a role as add-on therapy may lead to a more precise and personalized approach to the treatment of the disease.

Furthermore, even when considering disease remission, the definitions used were different among studies, with the study by Wechsler et al⁸¹ having a more restrictive definition and Moosig et al⁴³ a more permissive one, which may have influenced the relapse rates.

After approval by the FDA of the 300 mg dose for EGPA, Thompson et al presented, in a conference abstract in 2018, the preliminary results of a study with lower dose mepolizumab (100 mg per day every 4 weeks, as approved for severe eosinophilic asthma) in a cohort of patients with chronic relapsing EGPA.⁸⁶ Six patients in chronic steroid therapy with an average dose prednisolone of 9 mg per day were treated with mepolizumab administered in four SC injections of 100 mg (1 injection every month for 4 months).

All patients clinically improved after treatment, allowing weaning from steroid after 4–9 months. The most appropriate dose and administration route of mepolizumab are still the subject of debate: both of the pilot studies previously cited used mepolizumab 750 mg monthly IV infusion,^{43,82} compared with 300 mg monthly SC administration in the RCT.⁸¹ These different doses and routes of administration may also contribute to the different remission rates observed; however, more data on long-term efficacy and tolerability are needed.

Another crucial point is the need for immunosuppressive agents for EGPA control after the introduction of mepolizumab. Currently, there are few indications in regard to the concomitant use of immunosuppressors with mepolizumab. The RCTs available on the use of mepolizumab and other monoclonal antibodies against IL-5, such as reslizumab and benralizumab, for the treatment of EGPA allow the continuation of immunosuppressors during the study ([ClinicalTrials.gov](https://clinicaltrials.gov) identifiers: NCT02947945; NCT03010436).⁸¹ Among the most commonly used immunosuppressive drugs for EGPA, azathioprine, mycophenolate mofetil and cyclophosphamide must be acknowledged. Azathioprine is a purine anti-metabolite that acts on actively proliferating cells, particularly antigen-stimulated lymphocytes, causing proliferation block. Mycophenolate mofetil is a reversible inhibitor of inosine monophosphate dehydrogenase and acts on purine synthesis. Its main target is actively proliferating antigen-stimulated lymphocytes. Cyclophosphamide is a cytotoxic drug that causes DNA alkylation at guanine level, causing apoptosis of lymphocytes by breaking the DNA helices. Therefore, immunosuppressive agents and mepolizumab act on different targets and, considering the complexity of EGPA pathogenesis and the number of pathways involved, this seems to suggest a potential adjuvant role of the two therapies rather than a substitutive role of one or the other.

In consideration of the evidence available, the opinion of the authors of this review is to continue immunosuppressive therapy at the time of initiation of mepolizumab or other inhibitors of the immunologic axis of IL-5. During follow-up, the adjustment or reduction of both immunosuppressive and steroid therapy will be conducted according to clinical response to the new agent.

Given this current evidence, the potential place in therapy for mepolizumab in EGPA is as add-on treatment in cases of refractory or relapsing disease, despite optimization of first line treatment (steroids and/or immunosuppressors). Its role as a steroid-sparing agent has also been explored, with good preliminary results. However, the most effective and

tolerated dose in EGPA still needs to be determined, and studies are ongoing.

Conclusion and future perspectives

Mepolizumab has been effectively used in patients with severe refractory eosinophilic asthma in recent years.⁸³ Considering the similarities between EGPA and severe eosinophilic asthma pathogenesis, mepolizumab has been introduced as an add-on therapeutic agent in refractory or relapsing EGPA, with promising preliminary results. However, it is still not clear whether the efficacy of mepolizumab in the treatment of EGPA is due mainly to its ability to control asthma symptoms or whether it also plays a role in systemic vasculitis manifestations.⁸⁴ As described in the “EGPA pathogenesis: what do we know?” section, tissue damage in EGPA is not completely due to eosinophilic inflammation, and the activity of mepolizumab on other factors is probably minimal.

Furthermore, the paucity of high-quality data and the lack of longitudinal information make our knowledge on the best dose to use and the duration of therapy uncertain. Future studies on larger multinational populations with prolonged follow-up are needed to shed light on these unanswered questions.

Author contributions

All authors were involved in the study concept and design, acquisition and interpretation of data, manuscript writing, critical revision of the manuscript for important intellectual content, gave final approval of the version to be published, and agreed to be accountable for all aspects of the work.

Disclosure

The authors report no conflicts of interest in this work.

References

- Varricchi G, Bagnasco D, Ferrando M, Puggioni F, Passalacqua G, Canonica GW. Mepolizumab in the management of severe eosinophilic asthma in adults: current evidence and practical experience. *Ther Adv Respir Dis*. 2017;11(1):40–45.
- Wechsler ME, Akuthota P, Khoury P. Novel Treatments for Airway Disease. *N Engl J Med*. 2017;377(6):597–598.
- Churg J, Strauss L. Allergic granulomatosis, allergic angiitis, and periarteritis nodosa. *Am J Pathol*. 1951;27(2):277–301.
- Lanham JG, Elkon KB, Pusey CD, Hughes GR. Systemic vasculitis with asthma and eosinophilia: a clinical approach to the Churg-Strauss syndrome. *Medicine*. 1984;63(2):65–81.
- Masi AT, Hunder GG, Lie JT, et al. The American College of Rheumatology 1990 criteria for the classification of Churg-Strauss syndrome (allergic granulomatosis and angiitis). *Arthritis Rheum*. 1990;33(8):1094–1100.
- Watts R, Lane S, Hanslik T, et al. Development and validation of a consensus methodology for the classification of the ANCA-associated vasculitides and polyarteritis nodosa for epidemiological studies. *Ann Rheum Dis*. 2007;66(2):222–227.

7. Sinico RA, Bottero P. Churg-Strauss angitis. *Best Pract Res Clin Rheumatol*. 2009;23(3):355–366.
8. Jennette JC, Falk RJ, Andrassy K, et al. Nomenclature of systemic vasculitides. Proposal of an international consensus conference. *Arthritis Rheum*. 1994;37(2):187–192.
9. Jennette JC, Falk RJ, Bacon PA, et al. 2012 Revised International Chapel Hill Consensus Conference Nomenclature of Vasculitides. *Arthritis & Rheumatism*. 2013;65(1):1–11.
10. Comarmond C, Pagnoux C, Khellaf M, et al. Eosinophilic granulomatosis with polyangiitis (Churg-Strauss): clinical characteristics and long-term followup of the 383 patients enrolled in the French Vasculitis Study Group cohort. *Arthritis Rheum*. 2013;65(1):270–281.
11. Sinico RA, di Toma L, Maggiore U, et al. Prevalence and clinical significance of antineutrophil cytoplasmic antibodies in Churg-Strauss syndrome. *Arthritis Rheum*. 2005;52(9):2926–2935.
12. Tsukadaira A, Okubo Y, Kitano K, et al. Eosinophil active cytokines and surface analysis of eosinophils in Churg-Strauss syndrome. *Allergy Asthma Proc*. 1999;20(1):39–44.
13. Kouro T, Takatsu K. IL-5- and eosinophil-mediated inflammation: from discovery to therapy. *Int Immunol*. 2009;21(12):1303–1309.
14. Sablé-Fourtassou R, Cohen P, Mahr A, et al. Antineutrophil cytoplasmic antibodies and the Churg-Strauss syndrome. *Ann Intern Med*. 2005;143(9):632–638.
15. Abril A. Churg-strauss syndrome: an update. *Curr Rheumatol Rep*. 2011;13(6):489–495.
16. Simon HU, Rothenberg ME, Bochner BS, et al. Refining the definition of hypereosinophilic syndrome. *J Allergy Clin Immunol*. 2010;126(1):45–49.
17. Valent P, Klion AD, Horny HP, et al. Contemporary consensus proposal on criteria and classification of eosinophilic disorders and related syndromes. *J Allergy Clin Immunol*. 2012;130(3):607–612.
18. Guillevin L, Cohen P, Gayraud M, Lhote F, Jarrousse B, Casassus P. Churg-Strauss syndrome. Clinical study and long-term follow-up of 96 patients. *Medicine*. 1999;78(1):26–37.
19. Vaglio A, Martorana D, Maggiore U, et al. HLA-DRB4 as a genetic risk factor for Churg-Strauss syndrome. *Arthritis Rheum*. 2007;56(9):3159–3166.
20. Wiczorek S, Hellmich B, Arning L, et al. Functionally relevant variations of the interleukin-10 gene associated with antineutrophil cytoplasmic antibody-negative Churg-Strauss syndrome, but not with Wegener's granulomatosis. *Arthritis Rheum*. 2008;58(6):1839–1848.
21. Wiczorek S, Hellmich B, Gross WL, Epplen JT. Associations of Churg-Strauss syndrome with the HLA-DRB1 locus, and relationship to the genetics of antineutrophil cytoplasmic antibody-associated vasculitides: comment on the article by Vaglio et al. *Arthritis Rheum*. 2008;58(1):329–330.
22. Schmitt WH, Csernok E, Kobayashi S, Klinkenborg A, Reinhold-Keller E, Gross WL. Churg-Strauss syndrome: serum markers of lymphocyte activation and endothelial damage. *Arthritis Rheum*. 1998;41(3):445–452.
23. Guida G, Vallario A, Stella S, et al. Clonal CD8+ TCR-Vbeta expanded populations with effector memory phenotype in Churg Strauss syndrome. *Clin Immunol*. 2008;128(1):94–102.
24. Guillevin L, Amouroux J, Arbeille B, Boura R. Churg-Strauss angitis. Arguments favoring the responsibility of inhaled antigens. *Chest*. 1991;100(5):1472–1473.
25. Dietz A, Hübner C, Andrassy K. Macrolide antibiotic-induced vasculitis (Churg-Strauss syndrome). *Laryngorhinootologie*. 1998;77(2):111–114.
26. Imai H, Nakamoto Y, Hirokawa M, Akihama T, Miura AB. Carbamazepine-induced granulomatous necrotizing angitis with acute renal failure. *Nephron*. 1989;51(3):405–408.
27. Mathur S, Dooley J, Scheuer PJ. Quinine induced granulomatous hepatitis and vasculitis. *BMJ*. 1990;300(6724):613.
28. Guillevin L, Guittard T, Bletty O, Godeau P, Rosenthal P. Systemic necrotizing angitis with asthma: causes and precipitating factors in 43 cases. *Lung*. 1987;165(3):165–172.
29. Bibby S, Healy B, Steele R, Kumareswaran K, Nelson H, Beasley R. Association between leukotriene receptor antagonist therapy and Churg-Strauss syndrome: an analysis of the FDA AERS database. *Thorax*. 2010;65(2):132–138.
30. Gómez-Puerta JA, Gedmintas L, Costenbader KH. The association between silica exposure and development of ANCA-associated vasculitis: systematic review and meta-analysis. *Autoimmun Rev*. 2013;12(12):1129–1135.
31. Kostianovsky A, Charles P, Alves JF, et al. Immunogenicity and safety of seasonal and 2009 pandemic A/H1N1 influenza vaccines for patients with autoimmune diseases: a prospective, monocentre trial on 199 patients. *Clin Exp Rheumatol*. 2012;30(1 Suppl 70):S83–S89.
32. Wechsler ME, Wong DA, Miller MK, Lawrence-Miyasaki L. Churg-strauss syndrome in patients treated with omalizumab. *Chest*. 2009;136(2):507–518.
33. Green RL, Vayonis AG. Churg-Strauss syndrome after zafirlukast in two patients not receiving systemic steroid treatment. *The Lancet*. 1999;353(9154):725–726.
34. Wechsler ME, Finn D, Gunawardena D, et al. Churg-Strauss syndrome in patients receiving montelukast as treatment for asthma. *Chest*. 2000;117(3):708–713.
35. Puéchal X, Rivereau P, Vinchon F. Churg-Strauss syndrome associated with omalizumab. *Eur J Intern Med*. 2008;19(5):364–366.
36. Hauser T, Mahr A, Metzler C, et al. The leukotriene receptor antagonist montelukast and the risk of Churg-Strauss syndrome: a case-crossover study. *Thorax*. 2008;63(8):677–682.
37. Khoury P, Grayson PC, Klion AD. Eosinophils in vasculitis: characteristics and roles in pathogenesis. *Nat Rev Rheumatol*. 2014;10(8):474–483.
38. Saito H, Tsurikisawa N, Tsuburai T, Oshikata C, Akiyama K. The proportion of regulatory T cells in the peripheral blood reflects the relapse or remission status of patients with Churg-Strauss syndrome. *Int Arch Allergy Immunol*. 2011;155 Suppl 1:46–52.
39. Kiene M, Csernok E, Müller A, Metzler C, Trabandt A, Gross WL. Elevated interleukin-4 and interleukin-13 production by T cell lines from patients with Churg-Strauss syndrome. *Arthritis Rheum*. 2001;44(2):469–473.
40. Dunogué B, Pagnoux C, Guillevin L. Churg-strauss syndrome: clinical symptoms, complementary investigations, prognosis and outcome, and treatment. *Semin Respir Crit Care Med*. 2011;32(3):298–309.
41. Jakiela B, Sanak M, Szczeklik W, et al. Both Th2 and Th17 responses are involved in the pathogenesis of Churg-Strauss syndrome. *Clin Exp Rheumatol*. 2011;29(1 Suppl 64):S23–S34.
42. Jakiela B, Szczeklik W, Plutecka H, et al. Increased production of IL-5 and dominant Th2-type response in airways of Churg-Strauss syndrome patients. *Rheumatology*. 2012;51(10):1887–1893.
43. Moosig F, Gross WL, Herrmann K, Bremer JP, Hellmich B. Targeting interleukin-5 in refractory and relapsing Churg-Strauss syndrome. *Ann Intern Med*. 2011;155(5):341–343.
44. Terrier B, Bièche I, Maisonobe T, et al. Interleukin-25: a cytokine linking eosinophils and adaptive immunity in Churg-Strauss syndrome. *Blood*. 2010;116(22):4523–4531.
45. Vaglio A, Moosig F, Zwerina J. Churg-Strauss syndrome: update on pathophysiology and treatment. *Curr Opin Rheumatol*. 2012;24(1):24–30.
46. Mahr A, Guillevin L, Poissonnet M, Aymé S. Prevalences of polyarteritis nodosa, microscopic polyangiitis, Wegener's granulomatosis, and Churg-Strauss syndrome in a French urban multiethnic population in 2000: A capture-recapture estimate. *Arthritis Care Res*. 2004;51(1):92–99.
47. Watts RA, Lane SE, Bentham G, Scott DG. Epidemiology of systemic vasculitis: a ten-year study in the United Kingdom. *Arthritis Rheum*. 2000;43(2):414–419.
48. Zwerina J, Bach C, Martorana D, et al. Eotaxin-3 in Churg-Strauss syndrome: a clinical and immunogenetic study. *Rheumatology*. 2011;50(10):1823–1827.

49. Polzer K, Karonitsch T, Neumann T, et al. Eotaxin-3 is involved in Churg-Strauss syndrome – a serum marker closely correlating with disease activity. *Rheumatology*. 2008;47(6):804–808.
50. Baldini C, Talarico R, della Rossa A, Bombardieri S. Clinical manifestations and treatment of Churg-Strauss syndrome. *Rheum Dis Clin North Am*. 2010;36(3):527–543.
51. Vaglio A, Strehl JD, Manger B, et al. IgG4 immune response in Churg-Strauss syndrome. *Ann Rheum Dis*. 2012;71(3):390–393.
52. Ramentol-Sintas M, Martínez-Valle F, Solans-Laqué R. Churg-Strauss Syndrome: an evolving paradigm. *Autoimmun Rev*. 2012;12(2):235–240.
53. Churg A. Recent advances in the diagnosis of Churg-Strauss syndrome. *Mod Pathol*. 2001;14(12):1284–1293.
54. Tsurikisawa N, Saito H, Tsuburai T, et al. Differences in regulatory T cells between Churg-Strauss syndrome and chronic eosinophilic pneumonia with asthma. *J Allergy Clin Immunol*. 2008;122(3):610–616.
55. Lepse N, Abdulahad WH, Kallenberg CG, Heeringa P. Immune regulatory mechanisms in ANCA-associated vasculitides. *Autoimmun Rev*. 2011;11(2):77–83.
56. Free ME, Bunch DO, Mcgregor JA, et al. Patients with antineutrophil cytoplasmic antibody-associated vasculitis have defective Treg cell function exacerbated by the presence of a suppression-resistant effector cell population. *Arthritis Rheum*. 2013;65(7):1922–1933.
57. Vaglio A, Casazza A, Grasselli C, Corradi D, Sinico RA, Buzio C. Churg-Strauss syndrome. *Kidney Int*. 2009;76(9):1006–1011.
58. Falk RJ, Terrell RS, Charles LA, Jennette JC. Anti-neutrophil cytoplasmic autoantibodies induce neutrophils to degranulate and produce oxygen radicals in vitro. *Proc Natl Acad Sci U S A*. 1990;87(11):4115–4119.
59. Xiao H, Heeringa P, Hu P, et al. Antineutrophil cytoplasmic autoantibodies specific for myeloperoxidase cause glomerulonephritis and vasculitis in mice. *J Clin Invest*. 2002;110(7):955–963.
60. Flood-Page PT, Menzies-Gow AN, Kay AB, Robinson DS. Eosinophil's role remains uncertain as anti-interleukin-5 only partially depletes numbers in asthmatic airway. *Am J Respir Crit Care Med*. 2003;167(2):199–204.
61. Flood-Page P, Swenson C, Faiferman I, et al. A study to evaluate safety and efficacy of mepolizumab in patients with moderate persistent asthma. *Am J Respir Crit Care Med*. 2007;176(11):1062–1071.
62. Menzies-Gow A, Flood-Page P, Sehmi R, et al. Anti-IL-5 (mepolizumab) therapy induces bone marrow eosinophil maturational arrest and decreases eosinophil progenitors in the bronchial mucosa of atopic asthmatics. *J Allergy Clin Immunol*. 2003;111(4):714–719.
63. Haldar P, Brightling CE, Hargadon B, et al. Mepolizumab and exacerbations of refractory eosinophilic asthma. *N Engl J Med*. 2009;360(10):973–984.
64. Chupp GL, Bradford ES, Albers FC, et al. Efficacy of mepolizumab add-on therapy on health-related quality of life and markers of asthma control in severe eosinophilic asthma (MUSCA): a randomised, double-blind, placebo-controlled, parallel-group, multicentre, phase 3b trial. *Lancet Respir Med*. 2017;5(5):390–400.
65. Nair P, Pizzichini MM, Kjarsgaard M, et al. Mepolizumab for prednisone-dependent asthma with sputum eosinophilia. *N Engl J Med*. 2009;360(10):985–993.
66. Pavord ID, Korn S, Howarth P, et al. Mepolizumab for severe eosinophilic asthma (DREAM): a multicentre, double-blind, placebo-controlled trial. *Lancet*. 2012;380(9842):651–659.
67. Ortega HG, Liu MC, Pavord ID, et al. Mepolizumab treatment in patients with severe eosinophilic asthma. *N Engl J Med Overseas Ed*. 2014;371(13):1198–1207.
68. Bel EH, Wenzel SE, Thompson PJ, et al. Oral glucocorticoid-sparing effect of mepolizumab in eosinophilic asthma. *N Engl J Med*. 2014;371(13):1189–1197.
69. Spadaro G, Pecoraro A, de Renzo A, della Pepa R, Genovese A. Intravenous versus subcutaneous immunoglobulin replacement in secondary hypogammaglobulinemia. *Clin Immunol*. 2016;166–167:103–104.
70. Kallur L, Gonzalez-Estrada A, Eidelman F, Dimov V. Pharmacokinetic drug evaluation of mepolizumab for the treatment of severe asthma associated with persistent eosinophilic inflammation in adults. *Expert Opin Drug Metab Toxicol*. 2017;13(12):1275–1280.
71. Dasgupta A, Kjarsgaard M, Capaldi D, et al. A pilot randomised clinical trial of mepolizumab in COPD with eosinophilic bronchitis. *Eur Respir J*. 2017;49(3):1602486.
72. Pavord ID, Chanez P, Criner GJ, et al. Mepolizumab for eosinophilic chronic obstructive pulmonary disease. *N Engl J Med Overseas Ed*. 2017;377(17):1613–1629.
73. Stein ML, Villanueva JM, Buckmeier BK, et al. Anti-IL-5 (mepolizumab) therapy reduces eosinophil activation ex vivo and increases IL-5 and IL-5 receptor levels. *J Allergy Clin Immunol*. 2008;121(6):1473–1483.
74. Stein ML, Collins MH, Villanueva JM, et al. Anti-IL-5 (mepolizumab) therapy for eosinophilic esophagitis. *J Allergy Clin Immunol*. 2006;118(6):1312–1319.
75. Plötz S-G, Simon H-U, Darsow U, et al. Use of an Anti-Interleukin-5 Antibody in the Hypereosinophilic Syndrome with Eosinophilic Dermatitis. *N Engl J Med Overseas Ed*. 2003;349(24):2334–2339.
76. Rothenberg ME, Klion AD, Roufosse FE, et al. Treatment of Patients with the Hypereosinophilic Syndrome with Mepolizumab. *N Engl J Med Overseas Ed*. 2008;358(12):1215–1228.
77. Kuang FL, Fay MP, Ware J, et al. Long-term clinical outcomes of high-dose mepolizumab treatment for hypereosinophilic syndrome. *J Allergy Clin Immunol Pract*. 2018;6(5):1518–1527.
78. Roufosse FE, Kahn J-E, Gleich GJ, et al. Long-term safety of mepolizumab for the treatment of hypereosinophilic syndromes. *J Allergy Clin Immunol*. 2013;131(2):461e1–4675e1.
79. Kahn J-E, Grandpeix-Guyodo C, Marroun I, et al. Sustained response to mepolizumab in refractory Churg-Strauss syndrome. *J Allergy Clin Immunol*. 2010;125(1):267–270.
80. Herrmann K, Gross WL, Moosig F. Extended follow-up after stopping mepolizumab in relapsing/refractory Churg-Strauss syndrome. *Clin Exp Rheumatol*. 2012;30(1 Suppl 70):S62–S65.
81. Wechsler ME, Akuthota P, Jayne D, et al. Mepolizumab or placebo for eosinophilic granulomatosis with polyangiitis. *N Engl J Med Overseas Ed*. 2017;376(20):1921–1932.
82. Kim S, Marigowda G, Oren E, Israel E, Wechsler ME. Mepolizumab as a steroid-sparing treatment option in patients with Churg-Strauss syndrome. *J Allergy Clin Immunol*. 2010;125(6):1336–1343.
83. Farne HA, Wilson A, Powell C, Bax L, Milan SJ. Anti-IL5 therapies for asthma. Cochrane Airways Group, editor. *Cochrane Database Syst Rev*. [cited 2018 July 29]. Available from: <http://doi.wiley.com/10.1002/14651858.CD010834.pub3>. Accessed date: September 21, 2017.
84. Guillevin L. Vasculitis: Mepolizumab for eosinophilic granulomatosis with polyangiitis. *Nat Rev Rheumatol*. 2017;13(9):518–519.
85. Roufosse F. Targeting the interleukin-5 pathway for treatment of eosinophilic conditions other than asthma. *Front Med*. 2018;5:49.
86. Thompson G, Vasilevski N, Ryan M, Baltic S, Thompson P. Low-dose mepolizumab effectively treats chronic relapsing eosinophilic granulomatosis with polyangiitis. *Respirology. Supplement: The Australia & New Zealand Society of Respiratory Science and The Thoracic Society of Australia and New Zealand (ANZSRS/TSANZ) Annual Scientific Meeting, Adelaide, Australia, 23–27 March 2018*. 2018;23(Suppl 1):178.

Therapeutics and Clinical Risk Management

Dovepress

Publish your work in this journal

Therapeutics and Clinical Risk Management is an international, peer-reviewed journal of clinical therapeutics and risk management, focusing on concise rapid reporting of clinical studies in all therapeutic areas, outcomes, safety, and programs for the effective, safe, and sustained use of medicines. This journal is indexed on PubMed Central, CAS,

EMBase, Scopus and the Elsevier Bibliographic databases. The manuscript management system is completely online and includes a very quick and fair peer-review system, which is all easy to use. Visit <http://www.dovepress.com/testimonials.php> to read real quotes from published authors.

Submit your manuscript here: <http://www.dovepress.com/therapeutics-and-clinical-risk-management-journal>